Patient Name : Mr. AISHWARY SHUKLA
Age/Gender : 35 Y/M
Lab No : 10130588
Referred By : Dr. AK SRIVASTAVA
Refer Lab/Hosp : CHARAK NA

Visit No : CHA250033292
Registration ON : 24/Feb/2025 02:10PM
Sample Collected ON : 24/Feb/2025 02:10PM
Sample Received ON :
Report Generated ON : 24/Feb/2025 06:32PM

ECG -REPORT

RATE : 67 bpm
* RHYTHM : Normal
* P wave : Normal
* PR interval : Normal
* QRS Axis : Normal
Duration : Normal
Configuration : Normal
* ST-T Changes : None
* QT interval :
* QTc interval : Sec.
* Other :



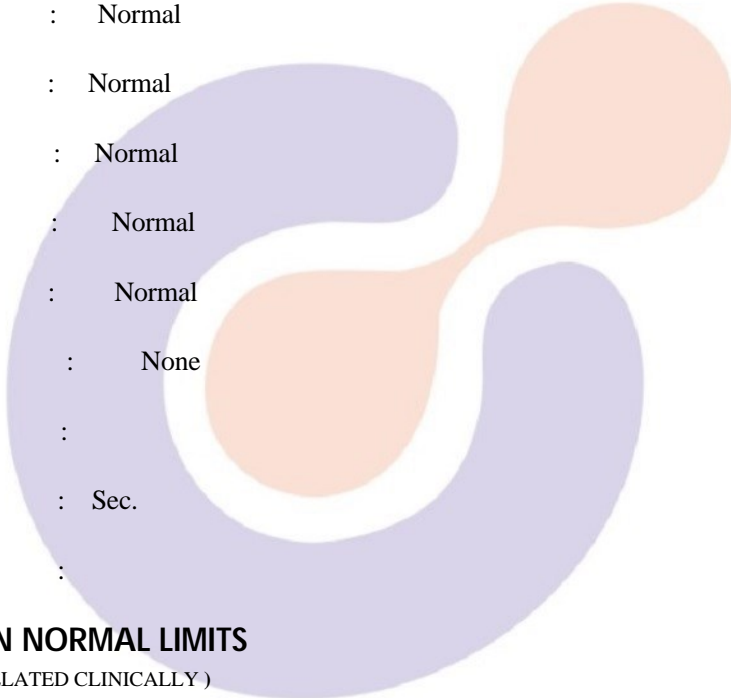

OPINION: ECG WITH IN NORMAL LIMITS
(FINDING TO BE CORRELATED CLINICALLY)

[DR. PANKAJ RASTOGI, MD, DM]

CHARAK



Patient Name	: Mr.AISHWARY SHUKLA	Visit No	: CHA250033292
Age/Gender	: 35 Y/M	Registration ON	: 24/Feb/2025 02:10PM
Lab No	: 10130588	Sample Collected ON	: 24/Feb/2025 02:10PM
Referred By	: Dr.AK SRIVASTAVA	Sample Received ON	:
Refer Lab/Hosp	: CHARAK NA	Report Generated ON	: 24/Feb/2025 04:37PM

SKIAGRAM CHEST PA VIEW

- Both lung fields are clear.
- Borderline cardiomegaly is present.
- Both CP angles are clear.
- Soft tissue and bony cage are seen normally.
- Both domes of diaphragm are sharply defined.

OPINION

- **BORDERLINE CARDIOMEGALY.**

Clinical correlation and Cardiac evaluation is needed.

Transcribed by Gausiya

[DR. RAJESH KUMAR SHARMA, MD]

CHARAK

*** End Of Report ***

