

Patient Name : Ms.ANJUM AGHA	Visit No : CHA250033731
Age/Gender : 62 Y/F	Registration ON : 25/Feb/2025 09:46AM
<b>Lab No : 10131027</b>	Sample Collected ON : 25/Feb/2025 09:47AM
Referred By : Dr.SAURABH AGARWAL	Sample Received ON : 25/Feb/2025 10:04AM
Refer Lab/Hosp : CHARAK NA	Report Generated ON : 25/Feb/2025 11:33AM
Doctor Advice : BUN,CREATININE,USG WHOLE ABDOMEN	



Test Name	Result	Unit	Bio. Ref. Range	Method
<b>BLOOD UREA NITROGEN</b>				
Blood Urea Nitrogen (BUN)	12.99	mg/dL	7-21	calculated



[Checked By]

Print.Date/Time: 25-02-2025 12:06:22

\*Patient Identity Has Not Been Verified. Not For Medicolegal

DR. NISHANT SHARMA  
PATHOLOGIST

DR. SHADAB  
PATHOLOGIST

DR. ADITI D AGARWAL  
PATHOLOGIST

Patient Name : Ms.ANJUM AGHA  
Age/Gender : 62 Y/F  
Lab No : 10131027  
Referred By : Dr.SAURABH AGARWAL  
Refer Lab/Hosp : CHARAK NA  
Doctor Advice : BUN,CREATININE,USG WHOLE ABDOMEN  
Visit No : CHA250033731  
Registration ON : 25/Feb/2025 09:46AM  
Sample Collected ON : 25/Feb/2025 09:47AM  
Sample Received ON : 25/Feb/2025 10:04AM  
Report Generated ON : 25/Feb/2025 11:33AM



Test Name	Result	Unit	Bio. Ref. Range	Method
<b>SERUM CREATININE</b>				
CREATININE	0.60	mg/dl	0.50 - 1.40	Alkaline picrate-kinetic

\*\*\* End Of Report \*\*\*

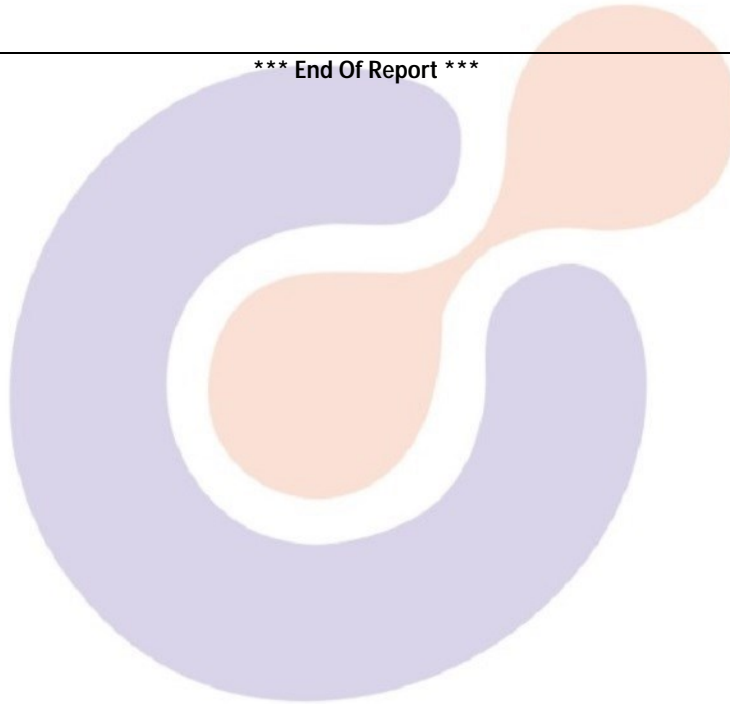

CHARAK



[Checked By]



DR. NISHANT SHARMA  
PATHOLOGIST

DR. SHADAB  
PATHOLOGIST

DR. ADITI D AGARWAL  
PATHOLOGIST

Patient Name	: Ms.ANJUM AGHA	Visit No	: CHA250033731
Age/Gender	: 62 Y/F	Registration ON	: 25/Feb/2025 09:46AM
<b>Lab No</b>	<b>: 10131027</b>	Sample Collected ON	: 25/Feb/2025 09:46AM
Referred By	: Dr.SAURABH AGARWAL	Sample Received ON	:
Refer Lab/Hosp	: CHARAK NA	Report Generated ON	: 25/Feb/2025 11:04AM

## **ULTRASOUND STUDY OF WHOLE ABDOMEN**

- **Liver is mildly enlarged in size, and shows increased echotexture of liver parenchyma.** No intrahepatic biliary radicle dilatation is seen. No space occupying lesion is seen. Hepatic veins and IVC are seen normally.
- **Gall bladder** is normal in size and shows anechoic lumen. No calculus / mass lesion is seen. GB walls are not thickened
- **CBD** is normal at porta. No obstructive lesion is seen.
- **Portal vein** Portal vein is normal at porta.
- **Pancreas** is normal in size and shows homogenous echotexture of parenchyma. PD is not dilated. No parenchymal calcification is seen. No peripancreatic collection is seen.
- **Spleen** is normal in size and shows homogenous echotexture of parenchyma. No SOL is seen.
- No retroperitoneal adenopathy is seen.
- No ascites is seen.
- **Both kidneys** are normal in size and position. No hydronephrosis is seen. No calculus or mass lesion is seen. Cortico-medullary differentiation is well maintained. Parenchymal thickness is normal. No scarring is seen. Right kidney measures 91 x 40 mm in size. Left kidney measures 85 x 35 mm in size.
- **Ureters** Both ureters are not dilated. UVJ are seen normally.
- **Urinary bladder** is normal in contour with **floating internal echoes in lumen.** No calculus or mass lesion is seen. UB walls are not thickened.
- **Uterus** is atrophic.
- No adnexal mass lesion is seen.
- **Pre void urine volume approx 310cc.**
- **Post void residual urine volume approx. 45cc (significant).**

### **OPINION:**

- **MILD HEPATOMEGALY WITH FATTY INFILTRATION OF LIVER GRADE-I.**
- **FLOATING INTERNAL ECHOES IN U.B LUMEN WITH SIGNIFICANT PVRU----? CYSTITIS...Adv: urine r/m.**

**Clinical correlation is necessary.**

**[DR. R.K. SINGH, MD]**

Transcribed By: Purvi

\*\*\* End Of Report \*\*\*

