

Patient Name : Ms.SUDHA SHARMA
Age/Gender : 75 Y/F
Lab No : 10131035
Referred By : Dr.HARJEET SINGH
Refer Lab/Hosp : CHARAK NA
Doctor Advice : CREATININE,RANDOM,CT HEAD

Visit No : CHA250033739
Registration ON : 25/Feb/2025 09:54AM
Sample Collected ON : 25/Feb/2025 09:56AM
Sample Received ON : 25/Feb/2025 10:03AM
Report Generated ON : 25/Feb/2025 11:33AM



| Test Name | Result | Unit | Bio. Ref. Range | Method |
|---------------------------|--------|-------|-----------------|--------------------------|
| BLOOD SUGAR RANDOM | | | | |
| BLOOD SUGAR RANDOM | 105.3 | mg/dl | 70 - 170 | Hexokinase |
| SERUM CREATININE | | | | |
| CREATININE | 0.60 | mg/dl | 0.50 - 1.40 | Alkaline picrate-kinetic |

*** End Of Report ***



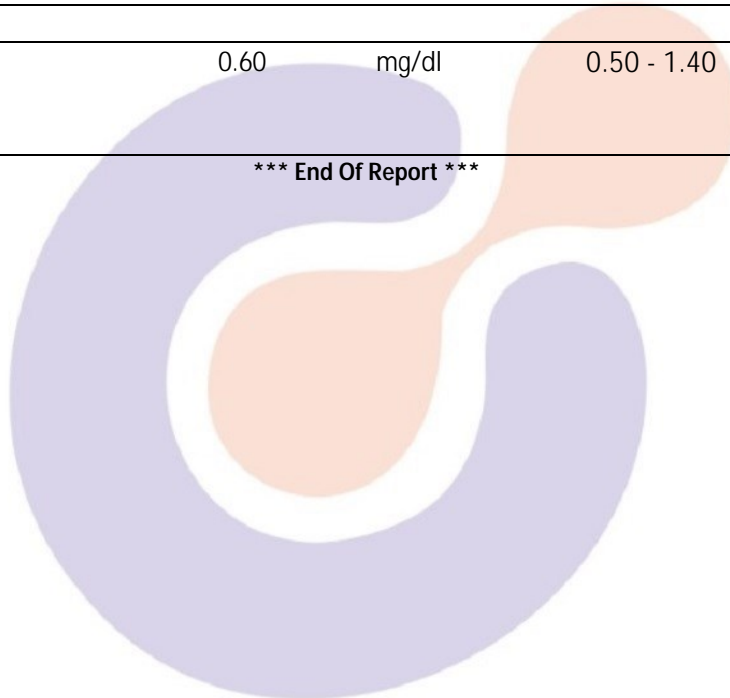

CHARAK



[Checked By]

DR. NISHANT SHARMA
PATHOLOGIST

DR. SHADAB
PATHOLOGIST

DR. ADITI D AGARWAL
PATHOLOGIST

| | | | |
|----------------|--------------------|---------------------|-----------------------|
| Patient Name | : Ms.SUDHA SHARMA | Visit No | : CHA250033739 |
| Age/Gender | : 75 Y/F | Registration ON | : 25/Feb/2025 09:54AM |
| Lab No | : 10131035 | Sample Collected ON | : 25/Feb/2025 09:54AM |
| Referred By | : Dr.HARJEET SINGH | Sample Received ON | : |
| Refer Lab/Hosp | : CHARAK NA | Report Generated ON | : 25/Feb/2025 11:05AM |

CT STUDY OF HEAD

Infratentorial

- Cerebellopontine angle and prepontine cisterns are seen normally.
- Fourth ventricle is normal in size and midline in location.
- Cerebellar parenchyma and brain stem appears to be normal.

Supratentorial

- Cortical sulci are prominent.
- Both the cerebral hemisphere show normal gray and white matter differentiation.
- Third and both lateral ventricles are prominent. Paraventricular white matter hypodensities are seen.
- Basal cisterns are clear.
- No midline shift is seen.

IMPRESSION:

- **DIFFUSE CEREBRAL ATROPHY WITH WHITE MATTER ISCHEMIC CHANGES.**

Clinical correlation is necessary.

[DR. RAJESH KUMAR SHARMA, MD]

*** End Of Report ***

