Patient Name : Ms.RAJ KUMARI	Visit No : CHA250033873
Age/Gender : 35 Y/F	Registration ON : 25/Feb/2025 11:26AM
Lab No : 10131169	Sample Collected ON : 25/Feb/2025 11:29AM
Referred By : Dr.ABDUL BARI	Sample Received ON : 25/Feb/2025 11:57AM
Refer Lab/Hosp : CHARAK NA	Report Generated ON : 25/Feb/2025 12:40PM
Doctor Advice : LFT,USG WHOLE ABDOMEN,CT HEAD	



Test Name	Result	Unit	Bio. Ref. Range	Method
LIVER FUNCTION TEST				
TOTAL BILIRUBIN	0.41	mg/dl	0.4 - 1.1	Diazonium Ion
CONJUGATED (D. Bilirubin)	0.04	mg/dL	0.00-0.30	Diazotization
UNCONJUGATED (I.D. Bilirubin)	0.37	mg/dL	0.1 - 1.0	Calculated
ALK PHOS	106.40	U/L	30 - 120	PNPP, AMP Buffer
SGPT	24.0	U/L	5 - 40	UV without P5P
SGOT	26.0	U/L	5 - 40	UV without P5P

*** End Of Report ***



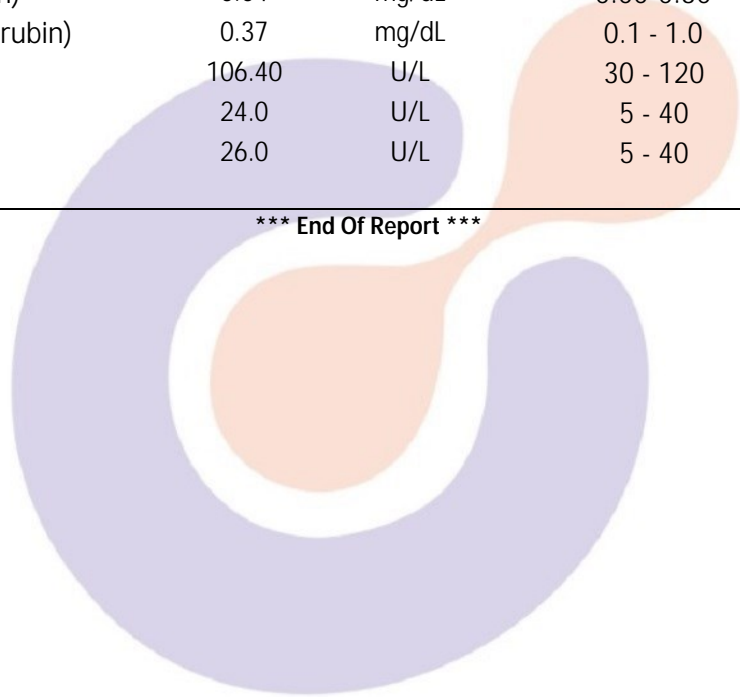

CHARAK



[Checked By]



DR. NISHANT SHARMA
PATHOLOGIST

DR. SHADAB
PATHOLOGIST

Dr. Aditi D Agarwal
DR. ADITI D AGARWAL
PATHOLOGIST

Patient Name : Ms.RAJ KUMARI Visit No : CHA250033873
Age/Gender : 35 Y/F Registration ON : 25/Feb/2025 11:26AM
Lab No : 10131169 Sample Collected ON : 25/Feb/2025 11:26AM
Referred By : Dr.ABDUL BARI Sample Received ON :
Refer Lab/Hosp : CHARAK NA Report Generated ON : 25/Feb/2025 02:27PM

ULTRASOUND STUDY OF WHOLE ABDOMEN

- **Liver** is mildly enlarged in size, and shows homogenously increased echotexture of liver parenchyma. No intrahepatic biliary radicle dilatation is seen. No space occupying lesion is seen. Hepatic veins and IVC are seen normally.
- **Gall bladder** is normal in size and shows anechoic lumen. No calculus / mass lesion is seen. GB walls are not thickened.
- **CBD** is normal at porta. No obstructive lesion is seen.
- **Portal vein** Portal vein is normal at porta.
- **Pancreas** is normal in size and shows homogenous echotexture of parenchyma. PD is not dilated. No parenchymal calcification is seen. No peripancreatic collection is seen.
- **Spleen** is normal in size and shows homogenous echotexture of parenchyma. No SOL is seen.
- No retroperitoneal adenopathy is seen.
- No ascites is seen.
- **Both kidneys** are normal in size and position. No hydronephrosis is seen. No calculus or mass lesion is seen. Cortico-medullary differentiation is well maintained. Parenchymal thickness is normal. No scarring is seen. Right kidney measures 83 x 36 mm in size. Left kidney measures 98 x 38 mm in size.
- **Ureters** Both ureters are not dilated. UVJ are seen normally.
- **Urinary bladder** is normal in contour with anechoic lumen. No calculus or mass lesion is seen. UB walls are not thickened.
- **Uterus** is normal in size, measures 74 x 36 x 48 mm and shows homogenous myometrial echotexture. Endometrial thickness measures 6.3mm. No endometrial collection is seen. No mass lesion is seen.
- **Cervix** is normal.
- **Both ovaries** are normal in size and echotexture.
- No adnexal mass lesion is seen.
- No free fluid is seen in Cul-de-Sac.

OPINION:

MILD HEPATOMEGALY WITH FATTY INFILTRATION OF LIVER GRADE-I.

(Possibility of acid peptic disease could not be ruled out).

[DR. R. K. SINGH, MD]



Patient Name	: Ms.RAJ KUMARI	Visit No	: CHA250033873
Age/Gender	: 35 Y/F	Registration ON	: 25/Feb/2025 11:26AM
Lab No	: 10131169	Sample Collected ON	: 25/Feb/2025 11:26AM
Referred By	: Dr.ABDUL BARI	Sample Received ON	:
Refer Lab/Hosp	: CHARAK NA	Report Generated ON	: 25/Feb/2025 01:03PM

CT STUDY OF HEAD

Infratentorial

- Cerebellopontine angle and prepontine cisterns are seen normally.
- Fourth ventricle is normal in size and midline in location.
- Cerebellar parenchyma and brain stem appears to be normal.

Supratentorial

- Bilateral cerebral parenchyma shows normal gray and white matter differentiation.
- Third and both lateral ventricles are normal in size.
- Basal cisterns are clear.
- No midline shift is seen.

IMPRESSION:

- NO EVIDENCE SUGGESTIVE OF ANY FOCAL PARENCHYMAL DISEASE OR ANY SPACE OCCUPYING LESION IS IDENTIFIED.

Clinical correlation is necessary.

[DR. RAJESH KUMAR SHARMA, MD]

*** End Of Report ***

