

292/05, Tulsidas Marg, Basement Chowk, Lucknow-226 003 Phone : 0522-4062223, 9305548277, 8400888844 9415577933, 9336154100, Tollfree No.: 8688360360 E-mail : charak1984@gmail.com

CMO Reg. No. RMEE 2445133 NABL Reg. No. MC-2491 Certificate No. MIS-2023-0218

| Patient Name | : Mr.SANTOSH TIWARI | Visit No | : CHA250033933 |
|----------------|---------------------|---------------------|-----------------------|
| Age/Gender | : 48 Y/M | Registration ON | : 25/Feb/2025 12:07PM |
| Lab No | : 10131229 | Sample Collected ON | : 25/Feb/2025 12:07PM |
| Referred By | : Dr.ANOOP GARG | Sample Received ON | : |
| Refer Lab/Hosp | : CHARAK NA | Report Generated ON | : 25/Feb/2025 01:31PM |

SKIAGRAM CHEST PA VIEW

- Both lung fields are clear.
- Bilateral hilar shadows are normal.
- Cardiac shadow is within normal limits.
- Both CP angles are clear.
- Soft tissue and body cage are seen normally.
- Both domes of diaphragm are sharply defined. **OPINION**
- NO ACTIVE LUNG PARENCHYMAL LESION IS DISCERNIBLE.

Clinical correlation is necessary.

Transcribed by Gausiya

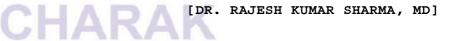

*** End Of Report ***

