

Patient Name : Ms.NIRMALA	Visit No : CHA250033976
Age/Gender : 38 Y/F	Registration ON : 25/Feb/2025 12:36PM
Lab No : 10131272	Sample Collected ON : 25/Feb/2025 12:40PM
Referred By : Dr.CL GAUTAM	Sample Received ON : 25/Feb/2025 12:46PM
Refer Lab/Hosp : CHARAK NA	Report Generated ON : 25/Feb/2025 02:30PM
Doctor Advice : WIDAL,LFT,CBC (WHOLE BLOOD),USG WHOLE ABDOMEN	



Test Name	Result	Unit	Bio. Ref. Range	Method
WIDAL				
Sample Type : SERUM				

SALMONELLA TYPHI O 1/80
SALMONELLA TYPHI H 1/80
NOTE: **POSITIVE**



[Checked By]

Print.Date/Time: 25-02-2025 17:13:06

*Patient Identity Has Not Been Verified. Not For Medicolegal

DR. NISHANT SHARMA DR. SHADAB DR. ADITI D AGARWAL
PATHOLOGIST PATHOLOGIST PATHOLOGIST

Patient Name : Ms.NIRMALA	Visit No : CHA250033976
Age/Gender : 38 Y/F	Registration ON : 25/Feb/2025 12:36PM
Lab No : 10131272	Sample Collected ON : 25/Feb/2025 12:40PM
Referred By : Dr.CL GAUTAM	Sample Received ON : 25/Feb/2025 01:10PM
Refer Lab/Hosp : CHARAK NA	Report Generated ON : 25/Feb/2025 02:29PM
Doctor Advice : WIDAL,LFT,CBC (WHOLE BLOOD),USG WHOLE ABDOMEN	



Test Name	Result	Unit	Bio. Ref. Range	Method
CBC (COMPLETE BLOOD COUNT)				
Hb	12.8	g/dl	12 - 15	Non Cyanide
R.B.C. COUNT	4.20	mil/cmm	3.8 - 4.8	Electrical Impedence
PCV	38.7	%	36 - 45	Pulse hieght detection
MCV	93.3	fL	80 - 96	calculated
MCH	30.8	pg	27 - 33	Calculated
MCHC	33.1	g/dL	30 - 36	Calculated
RDW	14.6	%	11 - 15	RBC histogram derivation
RETIC	0.8 %	%	0.5 - 2.5	Microscopy
TOTAL LEUCOCYTES COUNT	7300	/cmm	4000 - 10000	Flocytometry
DIFFERENTIAL LEUCOCYTE COUNT				
NEUTROPHIL	61	%	40 - 75	Flowcytometry
LYMPHOCYTES	32	%	25 - 45	Flowcytometry
EOSINOPHIL	3	%	1 - 6	Flowcytometry
MONOCYTE	4	%	2 - 10	Flowcytometry
BASOPHIL	0	%	00 - 01	Flowcytometry
PLATELET COUNT	156,000	/cmm	150000 - 450000	Elect Imped..
PLATELET COUNT (MANUAL)	156000	/cmm	150000 - 450000	Microscopy .
Absolute Neutrophils Count	4,453	/cmm	2000 - 7000	Calculated
Absolute Lymphocytes Count	2,336	/cmm	1000-3000	Calculated
Absolute Eosinophils Count	219	/cmm	20-500	Calculated
Absolute Monocytes Count	292	/cmm	200-1000	Calculated
Mentzer Index	22			
Peripheral Blood Picture	:			

Red blood cells are normocytic normochromic. Platelets are adequate. No immature cells or parasite seen.



[Checked By]

Patient Name : Ms.NIRMALA	Visit No : CHA250033976
Age/Gender : 38 Y/F	Registration ON : 25/Feb/2025 12:36PM
Lab No : 10131272	Sample Collected ON : 25/Feb/2025 12:40PM
Referred By : Dr.CL GAUTAM	Sample Received ON : 25/Feb/2025 12:46PM
Refer Lab/Hosp : CHARAK NA	Report Generated ON : 25/Feb/2025 02:15PM
Doctor Advice : WIDAL,LFT,CBC (WHOLE BLOOD),USG WHOLE ABDOMEN	



Test Name	Result	Unit	Bio. Ref. Range	Method
LIVER FUNCTION TEST				
TOTAL BILIRUBIN	0.65	mg/dl	0.4 - 1.1	Diazonium Ion
CONJUGATED (D. Bilirubin)	0.10	mg/dL	0.00-0.30	Diazotization
UNCONJUGATED (I.D. Bilirubin)	0.55	mg/dL	0.1 - 1.0	Calculated
ALK PHOS	91.50	U/L	30 - 120	PNPP, AMP Buffer
SGPT	25.0	U/L	5 - 40	UV without P5P
SGOT	22.0	U/L	5 - 40	UV without P5P

*** End Of Report ***



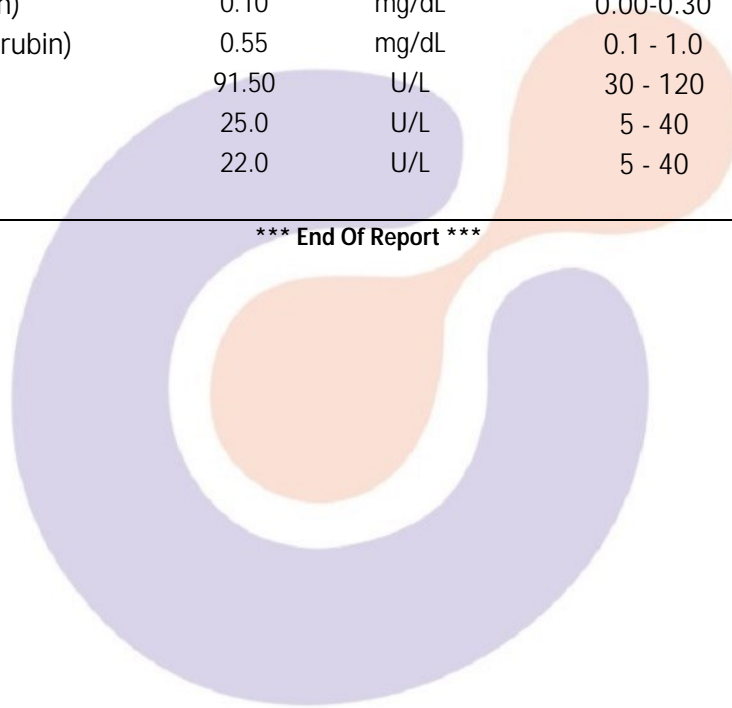

CHARAK



[Checked By]



Aditi D Agarwal

Patient Name	: Ms.NIRMALA	Visit No	: CHA250033976
Age/Gender	: 38 Y/F	Registration ON	: 25/Feb/2025 12:36PM
Lab No	: 10131272	Sample Collected ON	: 25/Feb/2025 12:36PM
Referred By	: Dr.CL GAUTAM	Sample Received ON	:
Refer Lab/Hosp	: CHARAK NA	Report Generated ON	: 25/Feb/2025 04:31PM

ULTRASOUND STUDY OF WHOLE ABDOMEN

Compromised assessment due to excessive bowel gases.

- **Liver is mildly enlarged in size, and shows increased echotexture of liver parenchyma.** No intrahepatic biliary radicle dilatation is seen. No space occupying lesion is seen. Hepatic veins and IVC are seen normally.
- **Gall bladder** is normal in size and shows anechoic lumen. No calculus / mass lesion is seen. GB walls are not thickened
- **CBD** is normal at porta. No obstructive lesion is seen.
- **Portal vein** Portal vein is normal at porta.
- **Pancreas** is normal in size and shows homogenous echotexture of parenchyma. PD is not dilated. No parenchymal calcification is seen. No peripancreatic collection is seen.
- **Spleen** is normal in size and shows homogenous echotexture of parenchyma. No SOL is seen.
- No retroperitoneal adenopathy is seen.
- No ascites is seen.
- **Both kidneys** are normal in size and position. No hydronephrosis is seen. No calculus or mass lesion is seen. Cortico-medullary differentiation is well maintained. Parenchymal thickness is normal. No scarring is seen. Right kidney measures 99 x 37mm in size. Left kidney measures 96 x 42 mm in size.
- **Ureters** Both ureters are not dilated. UVJ are seen normally.
- **Urinary bladder** is normal in contour with anechoic lumen. No calculus or mass lesion is seen. UB walls are not thickened.
- **Uterus** is normal in size, measures 81 x 34 x 39 mm and shows homogenous myometrial echotexture. Endometrial thickness measures 5.0 mm. No endometrial collection is seen. No mass lesion is seen.
- **Cervix** is normal.
- **Both ovaries** are normal in size and echotexture.
- No adnexal mass lesion is seen.
- No free fluid is seen in Cul-de-Sac.

OPINION:

- **Mild hepatomegaly with fatty infiltration of liver grade-I.**

(Possibility of acid peptic disease could not be ruled out).

Clinical correlation is necessary.

[DR. R.K. SINGH, MD]

Transcribed By: Purvi

*** End Of Report ***



Patient Name	: Ms.NIRMALA	Visit No	: CHA250033976
Age/Gender	: 38 Y/F	Registration ON	: 25/Feb/2025 12:36PM
Lab No	: 10131272	Sample Collected ON	: 25/Feb/2025 12:36PM
Referred By	: Dr.CL GAUTAM	Sample Received ON	:
Refer Lab/Hosp	: CHARAK NA	Report Generated ON	: 25/Feb/2025 04:31PM

