

Patient Name : Mr.MOHD FAIZAN	Visit No : CHA250034031
Age/Gender : 20 Y/M	Registration ON : 25/Feb/2025 01: 27PM
Lab No : 10131327	Sample Collected ON : 25/Feb/2025 01: 29PM
Referred By : Dr.MUKESH BHAGAT	Sample Received ON : 25/Feb/2025 01: 29PM
Refer Lab/Hosp : CHARAK NA	Report Generated ON : 25/Feb/2025 02: 53PM
Doctor Advice : URINE COM. EXMAMINATION,USG WHOLE ABDOMEN,LFT,CBC (WHOLE BLOOD)	



Test Name	Result	Unit	Bio. Ref. Range	Method
-----------	--------	------	-----------------	--------

URINE EXAMINATION REPORT

Colour-U	YELLOW		Light Yellow	
Appearance (Urine)	CLEAR		Clear	
Specific Gravity	1.015		1.005 - 1.025	
pH-Urine	Acidic (6.0)		4.5 - 8.0	
PROTEIN	Absent	mg/dl	ABSENT	Dipstick
Glucose	Absent			
Ketones	Absent		Absent	
Bilirubin-U	Absent		Absent	
Blood-U	Absent		Absent	
Urobilinogen-U	0.20	EU/dL	0.2 - 1.0	
Leukocytes-U	Absent		Absent	
NITRITE	Absent		Absent	
MICROSCOPIC EXAMINATION				
Pus cells / hpf	4-5	/hpf	< 5/hpf	
Epithelial Cells	Occasional	/hpf	0 - 5	
RBC / hpf	Nil		< 3/hpf	

CHARAK



[Checked By]

Print.Date/Time: 25-02-2025 17:34:36

*Patient Identity Has Not Been Verified. Not For Medicolegal

DR. NISHANT SHARMA
PATHOLOGIST

DR. SHADAB
PATHOLOGIST

Aditi D Agarwal
DR. ADITI D AGARWAL
PATHOLOGIST

Patient Name : Mr.MOHD FAIZAN	Visit No : CHA250034031
Age/Gender : 20 Y/M	Registration ON : 25/Feb/2025 01: 27PM
Lab No : 10131327	Sample Collected ON : 25/Feb/2025 01: 29PM
Referred By : Dr.MUKESH BHAGAT	Sample Received ON : 25/Feb/2025 01: 41PM
Refer Lab/Hosp : CHARAK NA	Report Generated ON : 25/Feb/2025 02: 42PM
Doctor Advice : URINE COM. EXMAMINATION,USG WHOLE ABDOMEN,LFT,CBC (WHOLE BLOOD)	



Test Name	Result	Unit	Bio. Ref. Range	Method
CBC (COMPLETE BLOOD COUNT)				
Hb	14.9	g/dl	12 - 15	Non Cyanide
R.B.C. COUNT	5.20	mil/cmm	3.8 - 4.8	Electrical Impedence
PCV	46.3	%	36 - 45	Pulse hieght detection
MCV	89.2	fL	80 - 96	calculated
MCH	28.7	pg	27 - 33	Calculated
MCHC	32.2	g/dL	30 - 36	Calculated
RDW	13.6	%	11 - 15	RBC histogram derivation
RETIC	0.6 %	%	0.5 - 2.5	Microscopy
TOTAL LEUCOCYTES COUNT	5340	/cmm	4000 - 10000	Flocytometry
DIFFERENTIAL LEUCOCYTE COUNT				
NEUTROPHIL	63	%	40 - 75	Flowcytometry
LYMPHOCYTES	32	%	25 - 45	Flowcytometry
EOSINOPHIL	2	%	1 - 6	Flowcytometry
MONOCYTE	3	%	2 - 10	Flowcytometry
BASOPHIL	0	%	00 - 01	Flowcytometry
PLATELET COUNT	127,000	/cmm	150000 - 450000	Elect Imped..
PLATELET COUNT (MANUAL)	140,000	/cmm	150000 - 450000	Microscopy .
Absolute Neutrophils Count	3,364	/cmm	2000 - 7000	Calculated
Absolute Lymphocytes Count	1,709	/cmm	1000-3000	Calculated
Absolute Eosinophils Count	107	/cmm	20-500	Calculated
Absolute Monocytes Count	160	/cmm	200-1000	Calculated
Mentzer Index	17			
Peripheral Blood Picture	:			

Red blood cells are normocytic normochromic. Platelets are just adequate. No immature cells or parasite seen.



[Checked By]



MC-2491

Print.Date/Time: 25-02-2025 17:34:41

*Patient Identity Has Not Been Verified. Not For Medicolegal

DR. NISHANT SHARMA
PATHOLOGIST

DR. SHADAB
PATHOLOGIST

Aditi D Agarwal
DR. ADITI D AGARWAL
PATHOLOGIST

Patient Name : Mr.MOHD FAIZAN	Visit No : CHA250034031
Age/Gender : 20 Y/M	Registration ON : 25/Feb/2025 01: 27PM
Lab No : 10131327	Sample Collected ON : 25/Feb/2025 01: 29PM
Referred By : Dr.MUKESH BHAGAT	Sample Received ON : 25/Feb/2025 01: 42PM
Refer Lab/Hosp : CHARAK NA	Report Generated ON : 25/Feb/2025 04: 10PM
Doctor Advice : URINE COM. EXMAMINATION,USG WHOLE ABDOMEN,LFT,CBC (WHOLE BLOOD)	



Test Name	Result	Unit	Bio. Ref. Range	Method
LIVER FUNCTION TEST				
TOTAL BILIRUBIN	0.88	mg/dl	0.4 - 1.1	Diazonium Ion
CONJUGATED (D. Bilirubin)	0.23	mg/dL	0.00-0.30	Diazotization
UNCONJUGATED (I.D. Bilirubin)	0.65	mg/dL	0.1 - 1.0	Calculated
ALK PHOS	110.00	U/L	30 - 120	PNPP, AMP Buffer
SGPT	21.0	U/L	5 - 40	UV without P5P
SGOT	23.0	U/L	5 - 40	UV without P5P

*** End Of Report ***



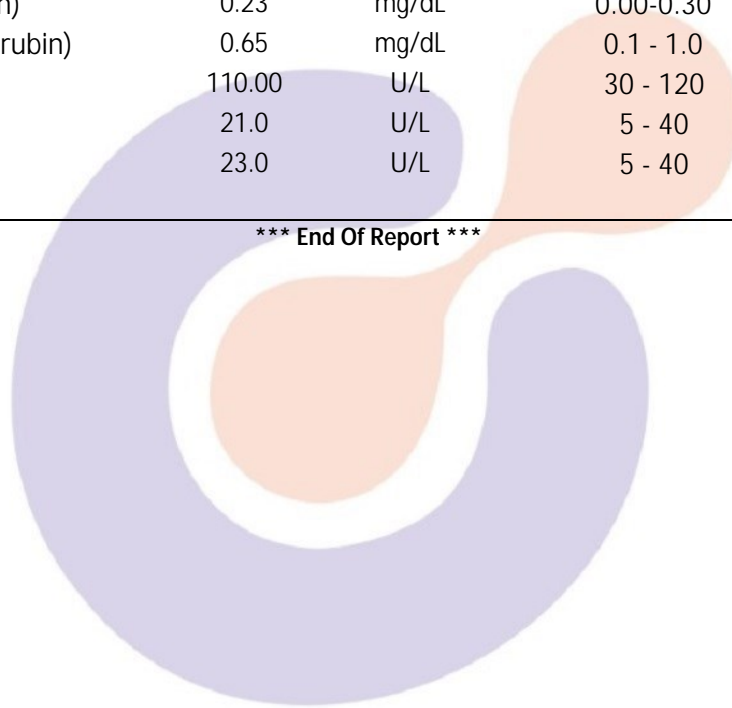

CHARAK



[Checked By]



Shadab Khan

Patient Name : Mr.MOHD FAIZAN Visit No : CHA250034031
Age/Gender : 20 Y/M Registration ON : 25/Feb/2025 01:27PM
Lab No : 10131327 Sample Collected ON : 25/Feb/2025 01:27PM
Referred By : Dr.MUKESH BHAGAT Sample Received ON :
Refer Lab/Hosp : CHARAK NA Report Generated ON : 25/Feb/2025 04:42PM

ULTRASOUND STUDY OF WHOLE ABDOMEN

Excessive gaseous abdomen

- **Liver** is mildly enlarged in size (~153mm) and shows homogenous echotexture of liver parenchyma. No intrahepatic biliary radicle dilatation is seen. No space occupying lesion is seen. Hepatic veins and IVC are seen normally.
- **Gall bladder** is normal in size and shows anechoic lumen. No calculus / mass lesion is seen. GB walls are not thickened.
- **CBD** is normal at porta. No obstructive lesion is seen.
- **Portal vein** Portal vein is normal at porta.
- **Pancreas** is normal in size and shows homogenous echotexture of parenchyma. PD is not dilated. No parenchymal calcification is seen. No peripancreatic collection is seen.
- **Spleen** is normal in size and shows homogenous echotexture of parenchyma. No SOL is seen.
- No retroperitoneal adenopathy is seen.
- No ascites is seen.
- **Both kidneys** are normal in size and position. No hydronephrosis is seen. **A concretion is seen at mid pole of right kidney measuring approx 3.1mm.** No mass lesion is seen. Cortico-medullary differentiation is well maintained. Parenchymal thickness is normal. No scarring is seen. Right kidney measures 91 x 39 mm in size. Left kidney measures 93 x 39 mm in size.
- **Ureters** Both ureters are not dilated. UVJ are seen normally.
- **Urinary bladder** is normal in contour with anechoic lumen. No calculus or mass lesion is seen. UB walls are not thickened.
- Bilateral seminal vesicles are seen normally.
- **Prostate** is normal in size, measures 38 x 35 x 24 mm with weight of 17gms and shows homogenous echotexture of parenchyma. No mass lesion is seen.

OPINION:

- **MILD HEPATOMEGALY.**
- **RIGHT RENAL CONCRETION.**

(Possibility of acid peptic disease could not be ruled out).

Clinical correlation is necessary.

[DR. R. K. SINGH, MD]

Transcribed by Gausiya

*** End Of Report ***

