

Patient Name : Mr.ANSHU KUMAR	Visit No : CHA250034220
Age/Gender : 21 Y/M	Registration ON : 25/Feb/2025 05:16PM
Lab No : 10131516	Sample Collected ON : 25/Feb/2025 05:19PM
Referred By : Dr.L	Sample Received ON : 25/Feb/2025 05:22PM
Refer Lab/Hosp : CHARAK NA	Report Generated ON : 26/Feb/2025 05:29PM
Doctor Advice : PERICARDIAL FLUID FOR CYTOLOGY,PERICARDIAL FLUID ADA	



PERICARDIAL FLUID FOR CYTOLOGY

284/25-CYTOLOGICAL EXAMINATION REPORT

SOURCE OF MATERIAL : Pericardial fluid for cytology.

MICROSCOPY : Cytology of smears reveals predominantly lymphomononuclear cells with polymorphs in a proteinaceous background with few RBCs.

IMPRESSION : Negative for malignant cells.

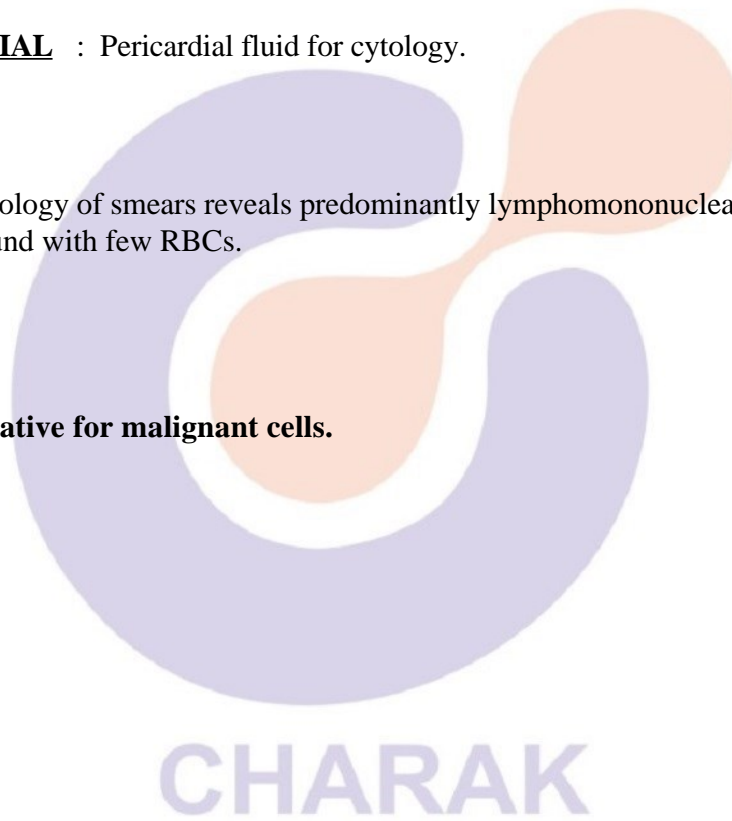

CHARAK

[Checked By]

Print.Date/Time: 26-02-2025 18:05:07

*Patient Identity Has Not Been Verified. Not For Medicolegal



DR. NISHANT SHARMA
PATHOLOGIST

DR. SHADABKHAN
PATHOLOGIST

Dr. SYED SAIF AHMAD
MD (MICROBIOLOGY)

Patient Name	: Mr.ANSHU KUMAR	Visit No	: CHA250034220
Age/Gender	: 21 Y/M	Registration ON	: 25/Feb/2025 05:16PM
Lab No	: 10131516	Sample Collected ON	: 25/Feb/2025 05:19PM
Referred By	: Dr.L	Sample Received ON	: 25/Feb/2025 05:22PM
Refer Lab/Hosp	: CHARAK NA	Report Generated ON	: 26/Feb/2025 05:29PM
Doctor Advice	: PERICARDIAL FLUID FOR CYTOLOGY,PERICARDIAL FLUID ADA		



*** End Of Report ***



[Checked By]

Print.Date/Time: 26-02-2025 18:05:07

*Patient Identity Has Not Been Verified. Not For Medicolegal



DR. NISHANT SHARMA
PATHOLOGIST

DR. SHADABKHAN
PATHOLOGIST

Dr. SYED SAIF AHMAD
MD (MICROBIOLOGY)