

Patient Name : Ms. POONAM	Visit No : CHA250034308
Age/Gender : 45 Y/F	Registration ON : 25/Feb/2025 07:31PM
Lab No : 10131604	Sample Collected ON : 25/Feb/2025 07:37PM
Referred By : Dr. RAJAT DIXIT	Sample Received ON : 25/Feb/2025 07:46PM
Refer Lab/Hosp : CHARAK NA	Report Generated ON : 25/Feb/2025 08:17PM
Doctor Advice : LFT, CBC (WHOLE BLOOD), USG UPPER ABDOMEN	



Test Name	Result	Unit	Bio. Ref. Range	Method
CBC (COMPLETE BLOOD COUNT)				
Hb	9.9	g/dl	12 - 15	Non Cyanide
R.B.C. COUNT	3.80	mil/cmm	3.8 - 4.8	Electrical Impedence
PCV	31.2	%	36 - 45	Pulse height detection
MCV	81.7	fL	80 - 96	calculated
MCH	25.9	pg	27 - 33	Calculated
MCHC	31.7	g/dL	30 - 36	Calculated
RDW	15.6	%	11 - 15	RBC histogram derivation
RETIC	1.0 %	%	0.5 - 2.5	Microscopy
TOTAL LEUCOCYTES COUNT	6210	/cmm	4000 - 10000	Flocytometry
DIFFERENTIAL LEUCOCYTE COUNT				
NEUTROPHIL	71	%	40 - 75	Flowcytometry
LYMPHOCYTES	25	%	25 - 45	Flowcytometry
EOSINOPHIL	1	%	1 - 6	Flowcytometry
MONOCYTE	3	%	2 - 10	Flowcytometry
BASOPHIL	0	%	00 - 01	Flowcytometry
PLATELET COUNT	162,000	/cmm	150000 - 450000	Elect Imped..
PLATELET COUNT (MANUAL)	162000	/cmm	150000 - 450000	Microscopy .
Absolute Neutrophils Count	4,409	/cmm	2000 - 7000	Calculated
Absolute Lymphocytes Count	1,552	/cmm	1000-3000	Calculated
Absolute Eosinophils Count	62	/cmm	20-500	Calculated
Absolute Monocytes Count	186	/cmm	200-1000	Calculated
Mentzer Index	22			
Peripheral Blood Picture	:			

Red blood cells are normocytic normochromic, few hypochromic with anisocytosis+. Platelets are adequate. No immature cells or parasite seen.



[Checked By]



Shadab Khan

Patient Name : Ms. POONAM	Visit No : CHA250034308
Age/Gender : 45 Y/F	Registration ON : 25/Feb/2025 07:31PM
Lab No : 10131604	Sample Collected ON : 25/Feb/2025 07:37PM
Referred By : Dr. RAJAT DIXIT	Sample Received ON : 25/Feb/2025 07:46PM
Refer Lab/Hosp : CHARAK NA	Report Generated ON : 25/Feb/2025 08:19PM
Doctor Advice : LFT, CBC (WHOLE BLOOD), USG UPPER ABDOMEN	



Test Name	Result	Unit	Bio. Ref. Range	Method
LIVER FUNCTION TEST				
TOTAL BILIRUBIN	0.44	mg/dl	0.4 - 1.1	Diazonium Ion
CONJUGATED (D. Bilirubin)	0.12	mg/dL	0.00-0.30	Diazotization
UNCONJUGATED (I.D. Bilirubin)	0.32	mg/dL	0.1 - 1.0	Calculated
ALK PHOS	107.00	U/L	30 - 120	PNPP, AMP Buffer
SGPT	13.6	U/L	5 - 40	UV without P5P
SGOT	17.6	U/L	5 - 40	UV without P5P

*** End Of Report ***



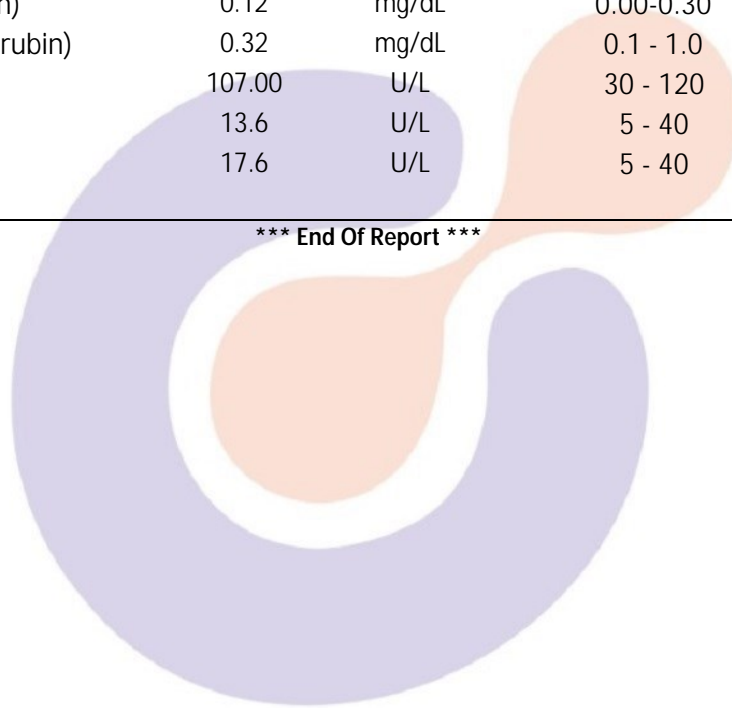

CHARAK



[Checked By]



Patient Name	: Ms.POONAM	Visit No	: CHA250034308
Age/Gender	: 45 Y/F	Registration ON	: 25/Feb/2025 07:31PM
Lab No	: 10131604	Sample Collected ON	: 25/Feb/2025 07:31PM
Referred By	: Dr.RAJAT DIXIT	Sample Received ON	:
Refer Lab/Hosp	: CHARAK NA	Report Generated ON	: 25/Feb/2025 09:28PM

ULTRASOUND STUDY OF UPPER ABDOMEN

- **Liver** is normal in size , and shows homogeneous echotexture of liver parenchyma. No intrahepatic biliary radicle dilatation is seen. No space occupying lesion is seen. Hepatic veins and IVC are seen normally.
- **Gall bladder** is not seen (H/O Surgery).
- **CBD** is normal at porta. No obstructive lesion is seen.
- **Portal vein** Portal vein is normal at porta.
- **Pancreas** is normal in size and shows homogenous echotexture of parenchyma. PD is not dilated. No parenchymal calcification is seen. No peripancreatic collection is seen.
- **Spleen** is normal in size and shows homogenous echotexture of parenchyma. No SOL is seen.
- No retroperitoneal adenopathy is seen.
- No ascites is seen.
- **Both kidneys** are normal in size and position. No hydronephrosis is seen. No calculus or mass lesion is seen. Cortico-medullary differentiation is well maintained. Parenchymal thickness is normal. No scarring is seen. Right kidney measures 82x40mm in size. Left kidney measures 94x49mm in size.

IMPRESSION:

- **NO SIGNIFICANT ABNORMALITY DETECTED.**

(Possibility of acid peptic disease could not be ruled out).

Clinical correlation is necessary.

[DR. K K SINGH , RADIOLOGIST]

[DR. R.K SINGH , MD]

*** End Of Report ***

