Patient Name : Ms.SAMA	Visit No : CHA250034456
Age/Gender : 42 Y/F	Registration ON : 26/Feb/2025 08:39AM
Lab No : 10131752	Sample Collected ON : 26/Feb/2025 08:42AM
Referred By : Dr.GUFRAN RASHID	Sample Received ON : 26/Feb/2025 09:14AM
Refer Lab/Hosp : CHARAK NA	Report Generated ON : 26/Feb/2025 09:53AM
Doctor Advice : CREATININE,IVP	



Test Name	Result	Unit	Bio. Ref. Range	Method
SERUM CREATININE				
CREATININE	0.60	mg/dl	0.50 - 1.40	Alkaline picrate-kinetic

*** End Of Report ***



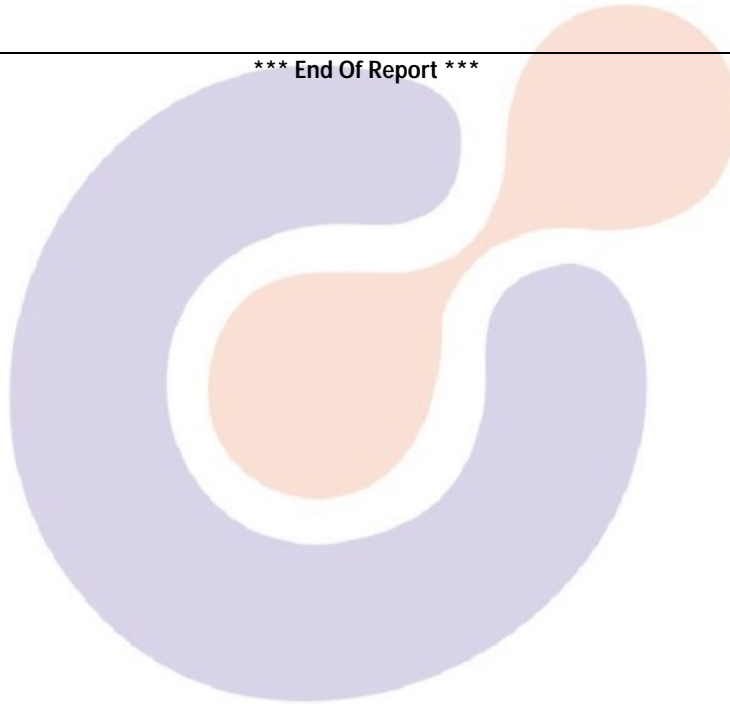

CHARAK



MC-2491

Print.Date/Time: 26-02-2025 16:56:16

*Patient Identity Has Not Been Verified. Not For Medicolegal



Sharma

DR. NISHANT SHARMA
PATHOLOGIST

DR. SHADAB
PATHOLOGIST

Dr. SYED SAIF AHMAD
MD (MICROBIOLOGY)

Patient Name	: Ms.SAMA	Visit No	: CHA250034456
Age/Gender	: 42 Y/F	Registration ON	: 26/Feb/2025 08:39AM
Lab No	: 10131752	Sample Collected ON	: 26/Feb/2025 08:39AM
Referred By	: Dr.GUFRAN RASHID	Sample Received ON	:
Refer Lab/Hosp	: CHARAK NA	Report Generated ON	: 26/Feb/2025 04:23PM

INTRAVENOUS PYELOGRAPHY
CONTROL

- Two radio opaque shadows are seen in right renal region.

IVP

- Both kidneys are normal in size, shape, position, axis and outline and show prompt and simultaneous excretion of contrast.
- Duplex moiety is seen on right side. Right pelvi calyceal system dilated. Right ureter is normal in course and caliber.
- Left pelvi calyceal system is seen normally. Cupping is well maintained. Left ureter is normal in course and caliber.
- Urinary bladder is normal in contour. No calculus or mass lesion is seen.
- Post void residue is insignificant.

IMPRESSION:

- **RIGHT RENAL CALCULUS IN INFERIOR MOIETY WITH HYDRONEPHROSIS.**

Clinical correlation is necessary.

[DR. RAJESH KUMAR SHARMA, MD]

*** End Of Report ***

