

| | |
|---|--|
| Patient Name : Mr. SATISH | Visit No : CHA250034533 |
| Age/Gender : 32 Y/M | Registration ON : 26/Feb/2025 09: 47AM |
| Lab No : 10131829 | Sample Collected ON : 26/Feb/2025 09: 49AM |
| Referred By : Dr. ANUPAM SRIVASTAVA | Sample Received ON : 26/Feb/2025 09: 49AM |
| Refer Lab/Hosp : CHARAK NA | Report Generated ON : 26/Feb/2025 11: 10AM |
| Doctor Advice : USG WHOLE ABDOMEN,LFT,URINE COM. EXMAMINATION,CBC (WHOLE BLOOD) | |



| Test Name | Result | Unit | Bio. Ref. Range | Method |
|-----------|--------|------|-----------------|--------|
|-----------|--------|------|-----------------|--------|

URINE EXAMINATION REPORT

| | | | | |
|--------------------------------|---------------|-------|---------------|----------|
| Colour-U | STRAW | | Light Yellow | |
| Appearance (Urine) | CLEAR | | Clear | |
| Specific Gravity | 1.005 | | 1.005 - 1.025 | |
| pH-Urine | Neutral (7.0) | | 4.5 - 8.0 | |
| PROTEIN | Absent | mg/dl | ABSENT | Dipstick |
| Glucose | Absent | | | |
| Ketones | Absent | | Absent | |
| Bilirubin-U | Absent | | Absent | |
| Blood-U | Absent | | Absent | |
| Urobilinogen-U | 0.20 | EU/dL | 0.2 - 1.0 | |
| Leukocytes-U | Absent | | Absent | |
| NITRITE | Absent | | Absent | |
| MICROSCOPIC EXAMINATION | | | | |
| Pus cells / hpf | Nil | /hpf | < 5/hpf | |
| Epithelial Cells | Occasional | /hpf | 0 - 5 | |
| RBC / hpf | Nil | | < 3/hpf | |

CHARAK

[Checked By]

Print.Date/Time: 26-02-2025 12:40:39

*Patient Identity Has Not Been Verified. Not For Medicolegal



Sharma

DR. NISHANT SHARMA DR. SHADAB Dr. SYED SAIF AHMAD
PATHOLOGIST PATHOLOGIST MD (MICROBIOLOGY)

| | |
|---|--|
| Patient Name : Mr.SATISH | Visit No : CHA250034533 |
| Age/Gender : 32 Y/M | Registration ON : 26/Feb/2025 09: 47AM |
| Lab No : 10131829 | Sample Collected ON : 26/Feb/2025 09: 49AM |
| Referred By : Dr.ANUPAM SRIVASTAVA | Sample Received ON : 26/Feb/2025 09: 59AM |
| Refer Lab/Hosp : CHARAK NA | Report Generated ON : 26/Feb/2025 12: 05PM |
| Doctor Advice : USG WHOLE ABDOMEN,LFT,URINE COM. EXMAMINATION,CBC (WHOLE BLOOD) | |



| Test Name | Result | Unit | Bio. Ref. Range | Method |
|-------------------------------------|----------------|---------|-----------------|--------------------------|
| CBC (COMPLETE BLOOD COUNT) | | | | |
| Hb | 14.1 | g/dl | 12 - 15 | Non Cyanide |
| R.B.C. COUNT | 4.40 | mil/cmm | 3.8 - 4.8 | Electrical Impedence |
| PCV | 43.6 | % | 36 - 45 | Pulse hieght detection |
| MCV | 98.0 | fL | 80 - 96 | calculated |
| MCH | 31.7 | pg | 27 - 33 | Calculated |
| MCHC | 32.3 | g/dL | 30 - 36 | Calculated |
| RDW | 14.9 | % | 11 - 15 | RBC histogram derivation |
| RETIC | 0.8 % | % | 0.5 - 2.5 | Microscopy |
| TOTAL LEUCOCYTES COUNT | 5940 | /cmm | 4000 - 10000 | Flocytometry |
| DIFFERENTIAL LEUCOCYTE COUNT | | | | |
| NEUTROPHIL | 59 | % | 40 - 75 | Flowcytometry |
| LYMPHOCYTES | 37 | % | 25 - 45 | Flowcytometry |
| EOSINOPHIL | 1 | % | 1 - 6 | Flowcytometry |
| MONOCYTE | 3 | % | 2 - 10 | Flowcytometry |
| BASOPHIL | 0 | % | 00 - 01 | Flowcytometry |
| PLATELET COUNT | 128,000 | /cmm | 150000 - 450000 | Elect Imped.. |
| PLATELET COUNT (MANUAL) | 150000 | /cmm | 150000 - 450000 | Microscopy . |
| Absolute Neutrophils Count | 3,505 | /cmm | 2000 - 7000 | Calculated |
| Absolute Lymphocytes Count | 2,198 | /cmm | 1000-3000 | Calculated |
| Absolute Eosinophils Count | 59 | /cmm | 20-500 | Calculated |
| Absolute Monocytes Count | 178 | /cmm | 200-1000 | Calculated |
| Mentzer Index | 22 | | | |
| Peripheral Blood Picture | : | | | |

Red blood cells are normocytic normochromic. Platelets are adequate. No immature cells or parasite seen.



[Checked By]



Sham

DR. NISHANT SHARMA PATHOLOGIST DR. SHADAB PATHOLOGIST Dr. SYED SAIF AHMAD MD (MICROBIOLOGY)

| | |
|---|--|
| Patient Name : Mr. SATISH | Visit No : CHA250034533 |
| Age/Gender : 32 Y/M | Registration ON : 26/Feb/2025 09: 47AM |
| Lab No : 10131829 | Sample Collected ON : 26/Feb/2025 09: 49AM |
| Referred By : Dr. ANUPAM SRIVASTAVA | Sample Received ON : 26/Feb/2025 09: 58AM |
| Refer Lab/Hosp : CHARAK NA | Report Generated ON : 26/Feb/2025 11: 44AM |
| Doctor Advice : USG WHOLE ABDOMEN,LFT,URINE COM. EXMAMINATION,CBC (WHOLE BLOOD) | |



| Test Name | Result | Unit | Bio. Ref. Range | Method |
|--------------------------------|---------------|-------|-----------------|------------------|
| LIVER FUNCTION TEST | | | | |
| TOTAL BILIRUBIN | 0.82 | mg/dl | 0.4 - 1.1 | Diazonium Ion |
| CONJUGATED (D. Bilirubin) | 0.13 | mg/dL | 0.00-0.30 | Diazotization |
| UNCONJUGATED (I.D. Bilirubin) | 0.69 | mg/dL | 0.1 - 1.0 | Calculated |
| ALK PHOS | 120.40 | U/L | 30 - 120 | PNPP, AMP Buffer |
| SGPT | 32.0 | U/L | 5 - 40 | UV without P5P |
| SGOT | 25.0 | U/L | 5 - 40 | UV without P5P |

*** End Of Report ***



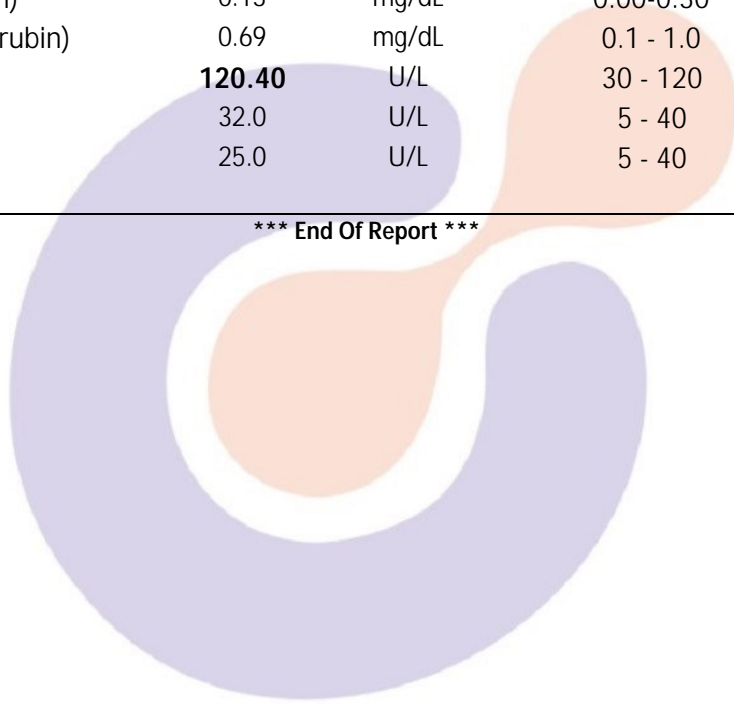

CHARAK



MC-2491

Print.Date/Time: 26-02-2025 12:40:47

*Patient Identity Has Not Been Verified. Not For Medicolegal



Sham

DR. NISHANT SHARMA DR. SHADAB Dr. SYED SAIF AHMAD
PATHOLOGIST PATHOLOGIST MD (MICROBIOLOGY)

| | | | |
|----------------|------------------------|---------------------|-----------------------|
| Patient Name | : Mr.SATISH | Visit No | : CHA250034533 |
| Age/Gender | : 32 Y/M | Registration ON | : 26/Feb/2025 09:47AM |
| Lab No | : 10131829 | Sample Collected ON | : 26/Feb/2025 09:47AM |
| Referred By | : Dr.ANUPAM SRIVASTAVA | Sample Received ON | : |
| Refer Lab/Hosp | : CHARAK NA | Report Generated ON | : 26/Feb/2025 11:21AM |

ULTRASOUND STUDY OF WHOLE ABDOMEN

- **Liver** is normal in size measures 131 mm and shows homogenous echotexture of liver parenchyma. No intrahepatic biliary radicle dilatation is seen. No space occupying lesion is seen. Hepatic veins and IVC are seen normally.
- **Gall bladder** is normal in size and shows anechoic lumen. No calculus / mass lesion is seen. GB walls are not thickened.
- **CBD** is normal measures 3 mm at porta. No obstructive lesion is seen.
- **Portal vein** Portal vein is normal measures 9 mm at porta.
- **Pancreas** is normal in size and shows homogenous echotexture of parenchyma. PD is not dilated. No parenchymal calcification is seen. No peripancreatic collection is seen.
- **Spleen** is normal in size and shows homogenous echotexture of parenchyma. No SOL is seen.
- No retroperitoneal adenopathy is seen.
- No ascites is seen.
- **Both kidneys** are normal in size and position. No hydronephrosis is seen. No calculus or mass lesion is seen. Cortico-medullary differentiation is well maintained. Parenchymal thickness is normal. No scarring is seen. Right kidney measures 88 x 35 mm in size. Left kidney measures 91 x 40 mm in size.
- **Ureters** Both ureters are not dilated. UVJ are seen normally.
- **Urinary bladder** is normal in contour with anechoic lumen. No calculus or mass lesion is seen. UB walls are not thickened.
- Bilateral seminal vesicles are seen normally.
- **Prostate** is normal in size measures 37 x 27 x 29 mm with weight of 15 gms and shows homogenous echotexture of parenchyma. No mass lesion is seen.

OPINION:

- **NO SIGNIFICANT ABNORMALITY DETECTED.**

Clinical correlation is necessary.

**DR. NISMA WAHEED
MD, RADIODIAGNOSIS**

(Transcribed by Rachna)

*** End Of Report ***

