Patient Name : Ms.GOPAL	Visit No : CHA250034686
Age/Gender : 48 Y/F	Registration ON : 26/Feb/2025 11:45AM
Lab No : 10131982	Sample Collected ON : 26/Feb/2025 11:47AM
Referred By : Dr.HARJEET SINGH	Sample Received ON : 26/Feb/2025 12:07PM
Refer Lab/Hosp : CHARAK NA	Report Generated ON : 26/Feb/2025 12:59PM
Doctor Advice : CREATININE,RANDOM,CT HEAD	



Test Name	Result	Unit	Bio. Ref. Range	Method
BLOOD SUGAR RANDOM				
BLOOD SUGAR RANDOM	87.6	mg/dl	70 - 170	Hexokinase
SERUM CREATININE				
CREATININE	0.60	mg/dl	0.50 - 1.40	Alkaline picrate-kinetic

*** End Of Report ***



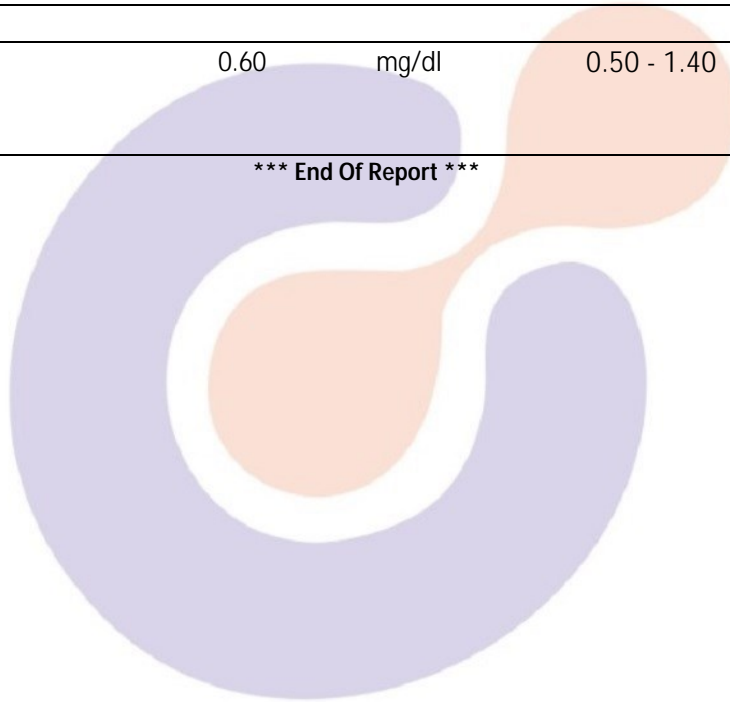

CHARAK



MC-2491

Print.Date/Time: 26-02-2025 14:55:14

*Patient Identity Has Not Been Verified. Not For Medicolegal



Sham

DR. NISHANT SHARMA
PATHOLOGIST

DR. SHADAB
PATHOLOGIST

Dr. SYED SAIF AHMAD
MD (MICROBIOLOGY)

Patient Name	: Ms.GOPAL	Visit No	: CHA250034686
Age/Gender	: 48 Y/F	Registration ON	: 26/Feb/2025 11:45AM
Lab No	: 10131982	Sample Collected ON	: 26/Feb/2025 11:45AM
Referred By	: Dr.HARJEET SINGH	Sample Received ON	:
Refer Lab/Hosp	: CHARAK NA	Report Generated ON	: 26/Feb/2025 02:20PM

CT STUDY OF HEAD PLAIN & CONTRAST

CT STUDY PERFORMED BEFORE AND AFTER INJECTING [INTRAVENEOUS] 40ML OF NON IONIC CONTRAST MEDIA

Infratentorial

- Fourth ventricle is normal in size and midline in location.
- Cerebellar parenchyma and brain stem appears to be normal.

Supratentorial

- A well defined mildly enhancing space occupying lesion is seen in midline in sellar and suprasellar region. This space occupying lesion measures 44x29x32mm. Sella is widened with focal erosion. No calcification is seen.
- Both the cerebral hemispheres show normal gray and white matter differentiation.
- Basal cisterns are effaced.
- Third ventricle is compressed. Both lateral ventricles are dilated right > left].
- Midline shift to left is seen [5mm] .
- Right maxillary sinus is opacified...Chronic sinusitis.

IMPRESSION:

- **WELL DEFINED MILDLY ENHANCING SPACE OCCUPYING LESION IN MIDLINE IN SELLAR AND SUPRASELLAR REGION AS DESCRIBED WITH OBSTRUCTIVE HYDROCEPHALOUS MOST LIKELY PITUITARY MACROADENOMA.**

Clinical correlation is necessary.

[DR. RAJESH KUMAR SHARMA, MD]

TRANSCRIBED BY: ANUP

*** End Of Report ***

