

Patient Name : Ms. ZAHEER FATIMA	Visit No : CHA250035057
Age/Gender : 33 Y/F	Registration ON : 26/Feb/2025 08:16PM
Lab No : 10132353	Sample Collected ON : 26/Feb/2025 08:37PM
Referred By : Dr. ATUL CHAND RASTOGI	Sample Received ON : 26/Feb/2025 08:41PM
Refer Lab/Hosp : CHARAK NA	Report Generated ON : 27/Feb/2025 09:31AM
Doctor Advice : RANDOM,CBC (WHOLE BLOOD),CREATININE,URIC ACID,USG WHOLE ABDOMEN,DIGITAL 2	



Test Name	Result	Unit	Bio. Ref. Range	Method
URIC ACID				
Sample Type : SERUM				
SERUM URIC ACID	4.2	mg/dL	2.40 - 5.70	Uricase,Colorimetric



[Checked By]

Print.Date/Time: 27-02-2025 12:30:19

*Patient Identity Has Not Been Verified. Not For Medicolegal

Sharma

DR. NISHANT SHARMA DR. SHADAB Dr. SYED SAIF AHMAD
PATHOLOGIST PATHOLOGIST MD (MICROBIOLOGY)

Patient Name : Ms. ZAHEER FATIMA	Visit No : CHA250035057
Age/Gender : 33 Y/F	Registration ON : 26/Feb/2025 08:16PM
Lab No : 10132353	Sample Collected ON : 26/Feb/2025 08:37PM
Referred By : Dr. ATUL CHAND RASTOGI	Sample Received ON : 26/Feb/2025 10:24PM
Refer Lab/Hosp : CHARAK NA	Report Generated ON : 27/Feb/2025 09:54AM
Doctor Advice : RANDOM,CBC (WHOLE BLOOD),CREATININE,URIC ACID,USG WHOLE ABDOMEN,DIGITAL 2	



Test Name	Result	Unit	Bio. Ref. Range	Method
CBC (COMPLETE BLOOD COUNT)				
Hb	11.9	g/dl	12 - 15	Non Cyanide
R.B.C. COUNT	4.40	mil/cmm	3.8 - 4.8	Electrical Impedence
PCV	38.3	%	36 - 45	Pulse hieght detection
MCV	87.2	fL	80 - 96	calculated
MCH	27.1	pg	27 - 33	Calculated
MCHC	31.1	g/dL	30 - 36	Calculated
RDW	13.8	%	11 - 15	RBC histogram derivation
RETIC	0.7 %	%	0.5 - 2.5	Microscopy
TOTAL LEUCOCYTES COUNT	11210	/cmm	4000 - 10000	Flocytometry
DIFFERENTIAL LEUCOCYTE COUNT				
NEUTROPHIL	62	%	40 - 75	Flowcytometry
LYMPHOCYTES	32	%	25 - 45	Flowcytometry
EOSINOPHIL	4	%	1 - 6	Flowcytometry
MONOCYTE	2	%	2 - 10	Flowcytometry
BASOPHIL	0	%	00 - 01	Flowcytometry
PLATELET COUNT	363,000	/cmm	150000 - 450000	Elect Imped..
PLATELET COUNT (MANUAL)	363000	/cmm	150000 - 450000	Microscopy .
Absolute Neutrophils Count	6,950	/cmm	2000 - 7000	Calculated
Absolute Lymphocytes Count	3,587	/cmm	1000-3000	Calculated
Absolute Eosinophils Count	448	/cmm	20-500	Calculated
Absolute Monocytes Count	224	/cmm	200-1000	Calculated
Mentzer Index	20			
Peripheral Blood Picture	:			

Red blood cells are normocytic normochromic. Platelets are adequate. No parasite seen.



[Checked By]



Sham

DR. NISHANT SHARMA PATHOLOGIST DR. SHADAB PATHOLOGIST Dr. SYED SAIF AHMAD MD (MICROBIOLOGY)

Patient Name : Ms. ZAHEER FATIMA	Visit No : CHA250035057
Age/Gender : 33 Y/F	Registration ON : 26/Feb/2025 08: 16PM
Lab No : 10132353	Sample Collected ON : 26/Feb/2025 08: 37PM
Referred By : Dr. ATUL CHAND RASTOGI	Sample Received ON : 26/Feb/2025 08: 41PM
Refer Lab/Hosp : CHARAK NA	Report Generated ON : 27/Feb/2025 09: 31AM
Doctor Advice : RANDOM,CBC (WHOLE BLOOD),CREATININE,URIC ACID,USG WHOLE ABDOMEN,DIGITAL 2	



Test Name	Result	Unit	Bio. Ref. Range	Method
BLOOD SUGAR RANDOM				
BLOOD SUGAR RANDOM	102	mg/dl	70 - 170	Hexokinase
SERUM CREATININE				
CREATININE	0.60	mg/dl	0.50 - 1.40	Alkaline picrate-kinetic

*** End Of Report ***



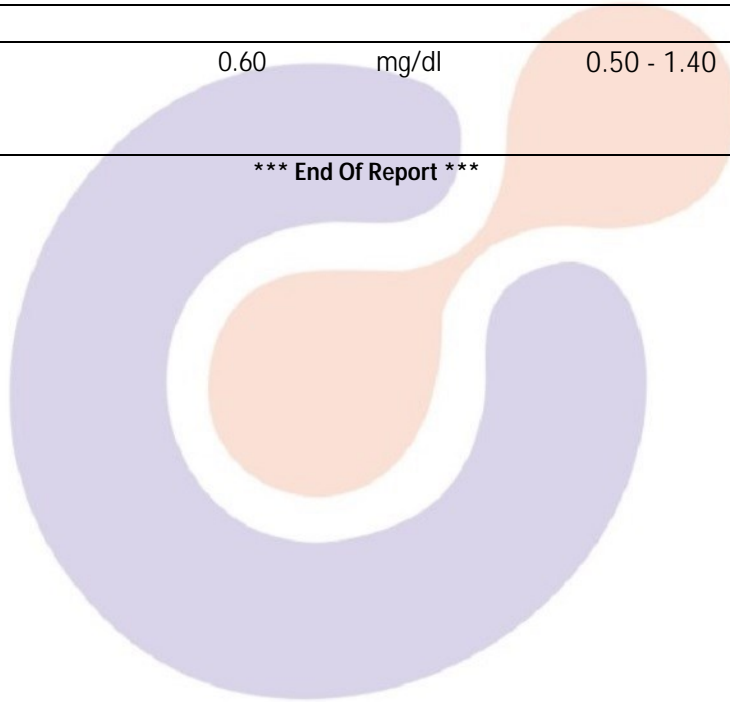

CHARAK



MC-2491

Print.Date/Time: 27-02-2025 12:30:27

*Patient Identity Has Not Been Verified. Not For Medicolegal



Sharma

DR. NISHANT SHARMA
PATHOLOGIST

DR. SHADAB
PATHOLOGIST

Dr. SYED SAIF AHMAD
MD (MICROBIOLOGY)

Patient Name	: Ms.ZAHEER FATIMA	Visit No	: CHA250035057
Age/Gender	: 33 Y/F	Registration ON	: 26/Feb/2025 08:16PM
Lab No	: 10132353	Sample Collected ON	: 26/Feb/2025 08:16PM
Referred By	: Dr.ATUL CHAND RASTOGI	Sample Received ON	:
Refer Lab/Hosp	: CHARAK NA	Report Generated ON	: 27/Feb/2025 11:56AM

ULTRASOUND STUDY OF WHOLE ABDOMEN

- **Liver is enlarged in size~186mm, and shows increased echotexture of liver parenchyma.** No intrahepatic biliary radicle dilatation is seen. No space occupying lesion is seen. Hepatic veins and IVC are seen normally.
- **Gall bladder** is normal in size and shows anechoic lumen. No calculus / mass lesion is seen. GB walls are not thickened.
- **CBD** is normal at porta. No obstructive lesion is seen.
- **Portal vein** Portal vein is normal at porta.
- **Pancreas** head & body of pancreas appear grossly normal. *Rest of the pancreas is obscured due to bowel gases.*
- **Spleen** is normal in size and shows homogenous echotexture of parenchyma. No SOL is seen.
- No ascites is seen.
- **Both kidneys** are normal in size and position. No hydronephrosis is seen. No calculus or mass lesion is seen. Cortico-medullary differentiation is well maintained. Parenchymal thickness is normal. No scarring is seen. Right kidney measures 123 x 41 mm in size. Left kidney measures 119 x 45 mm in size.
- **Urinary bladder** is partially distended.
- **Uterus** is retroflexed, measures 64 x 47 x 64 mm and shows homogenous myometrial echotexture. Endometrial thickness measures 5mm. No endometrial collection is seen. No mass lesion is seen.
- **Cervix** is normal.
- **Right ovary** is normal in size and echotexture.
- Left ovary and adnexa are obscured by bowel gases.
- No free fluid is seen in Cul-de-Sac.

OPINION:

- **Hepatomegaly with fatty infiltration of liver grade-I.**

Clinical correlation is necessary.

(DR. JAYENDRA KUMAR, MD)



Patient Name	: Ms.ZAHEER FATIMA	Visit No	: CHA250035057
Age/Gender	: 33 Y/F	Registration ON	: 26/Feb/2025 08:22PM
Lab No	: 10132353	Sample Collected ON	: 26/Feb/2025 08:22PM
Referred By	: Dr.ATUL CHAND RASTOGI	Sample Received ON	:
Refer Lab/Hosp	: CHARAK NA	Report Generated ON	: 27/Feb/2025 09:29AM

SKIAGRAM BOTH KNEES AP [STANDING]

- Bone density is normal.
- Articular margins are smooth.
- Joint spaces are mildly reduced .
- Tibial spines are prominent on left side.
- No soft tissue calcification is seen.

Clinical correlation is necessary.

[DR. R. K. SINGH, MD]

TRANSCRIBED BY: ANUP

*** End Of Report ***

