

Patient Name : Mr. RAJENDRA RATHOUR	Visit No : CHA250035142
Age/Gender : 36 Y/M	Registration ON : 27/Feb/2025 08:31AM
<b>Lab No : 10132438</b>	Sample Collected ON : 27/Feb/2025 08:34AM
Referred By : Dr. RAVI BIGGHE	Sample Received ON : 27/Feb/2025 08:34AM
Refer Lab/Hosp : CHARAK NA	Report Generated ON : 27/Feb/2025 10:23AM
Doctor Advice : URINE COM. EXMAMINATION, USG KUB, CREATININE, UREA, RANDOM, CBC (WHOLE BLOOD)	



Test Name	Result	Unit	Bio. Ref. Range	Method
-----------	--------	------	-----------------	--------

**URINE EXAMINATION REPORT**

Colour-U	STRAW		Light Yellow	
Appearance (Urine)	CLEAR		Clear	
Specific Gravity	<b>1.005</b>		1.005 - 1.025	
pH-Urine	Acidic (6.0)		4.5 - 8.0	
PROTEIN	Absent	mg/dl	ABSENT	Dipstick
Glucose	Absent			
Ketones	Absent		Absent	
Bilirubin-U	Absent		Absent	
Blood-U	Absent		Absent	
Urobilinogen-U	0.20	EU/dL	0.2 - 1.0	
Leukocytes-U	Absent		Absent	
NITRITE	Absent		Absent	
<b>MICROSCOPIC EXAMINATION</b>				
Pus cells / hpf	Nil	/hpf	< 5/hpf	
Epithelial Cells	Occasional	/hpf	0 - 5	
RBC / hpf	Nil		< 3/hpf	

**CHARAK**

[Checked By]

Print.Date/Time: 27-02-2025 11:29:40

\*Patient Identity Has Not Been Verified. Not For Medicolegal



*Sharma*

DR. NISHANT SHARMA  
PATHOLOGIST

DR. SHADAB  
PATHOLOGIST

Dr. SYED SAIF AHMAD  
MD (MICROBIOLOGY)

Patient Name : Mr. RAJENDRA RATHOUR	Visit No : CHA250035142
Age/Gender : 36 Y/M	Registration ON : 27/Feb/2025 08:31AM
<b>Lab No : 10132438</b>	Sample Collected ON : 27/Feb/2025 08:34AM
Referred By : Dr. RAVI BIGGHE	Sample Received ON : 27/Feb/2025 09:25AM
Refer Lab/Hosp : CHARAK NA	Report Generated ON : 27/Feb/2025 10:50AM
Doctor Advice : URINE COM. EXMAMINATION, USG KUB, CREATININE, UREA, RANDOM, CBC (WHOLE BLOOD)	



Test Name	Result	Unit	Bio. Ref. Range	Method
<b>CBC (COMPLETE BLOOD COUNT)</b>				
Hb	14.7	g/dl	12 - 15	Non Cyanide
R.B.C. COUNT	4.60	mil/cmm	3.8 - 4.8	Electrical Impedence
PCV	44.7	%	36 - 45	Pulse hieght detection
MCV	<b>98.0</b>	fL	80 - 96	calculated
MCH	32.2	pg	27 - 33	Calculated
MCHC	32.9	g/dL	30 - 36	Calculated
RDW	14.9	%	11 - 15	RBC histogram derivation
RETIC	0.8 %	%	0.5 - 2.5	Microscopy
TOTAL LEUCOCYTES COUNT	4640	/cmm	4000 - 10000	Flocytometry
<b>DIFFERENTIAL LEUCOCYTE COUNT</b>				
NEUTROPHIL	70	%	40 - 75	Flowcytometry
LYMPHOCYTES	25	%	25 - 45	Flowcytometry
EOSINOPHIL	2	%	1 - 6	Flowcytometry
MONOCYTE	3	%	2 - 10	Flowcytometry
BASOPHIL	<b>0</b>	%	00 - 01	Flowcytometry
PLATELET COUNT	<b>104,000</b>	/cmm	150000 - 450000	Elect Imped..
PLATELET COUNT (MANUAL)	<b>120000</b>	/cmm	150000 - 450000	Microscopy .
Absolute Neutrophils Count	3,248	/cmm	2000 - 7000	Calculated
Absolute Lymphocytes Count	1,160	/cmm	1000-3000	Calculated
Absolute Eosinophils Count	93	/cmm	20-500	Calculated
Absolute Monocytes Count	139	/cmm	200-1000	Calculated
Mentzer Index	21			
Peripheral Blood Picture	:			

Red blood cells are normocytic normochromic. Platelets are reduced. No immature cells or parasite seen.



[Checked By]



*Sham*

DR. NISHANT SHARMA DR. SHADAB Dr. SYED SAIF AHMAD  
PATHOLOGIST PATHOLOGIST MD (MICROBIOLOGY)

Patient Name : Mr. RAJENDRA RATHOUR	Visit No : CHA250035142
Age/Gender : 36 Y/M	Registration ON : 27/Feb/2025 08:31AM
<b>Lab No : 10132438</b>	Sample Collected ON : 27/Feb/2025 08:34AM
Referred By : Dr. RAVI BIGGHE	Sample Received ON : 27/Feb/2025 09:04AM
Refer Lab/Hosp : CHARAK NA	Report Generated ON : 27/Feb/2025 10:50AM
Doctor Advice : URINE COM. EXMAMINATION, USG KUB, CREATININE, UREA, RANDOM, CBC (WHOLE BLOOD)	



Test Name	Result	Unit	Bio. Ref. Range	Method
<b>BLOOD SUGAR RANDOM</b>				
BLOOD SUGAR RANDOM	95.8	mg/dl	70 - 170	Hexokinase
<b>BLOOD UREA</b>				
BLOOD UREA	19.50	mg/dl	15 - 45	Urease, UV, Serum
<b>SERUM CREATININE</b>				
CREATININE	0.80	mg/dl	0.50 - 1.40	Alkaline picrate-kinetic

\*\*\* End Of Report \*\*\*



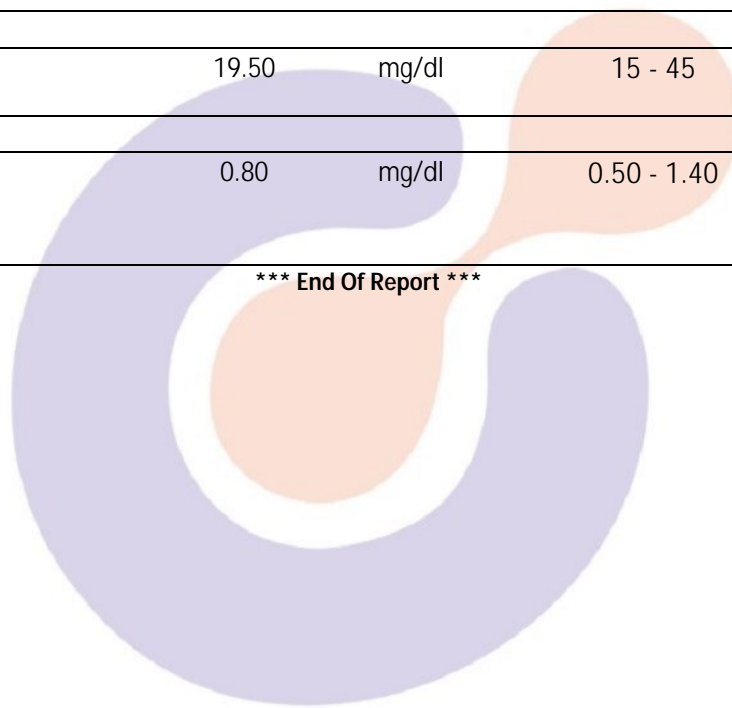

**CHARAK**



[Checked By]



*Sharma*

DR. NISHANT SHARMA DR. SHADAB Dr. SYED SAIF AHMAD  
PATHOLOGIST PATHOLOGIST MD (MICROBIOLOGY)

---

Patient Name	: Mr.RAJENDRA RATHOUR	Visit No	: CHA250035142
Age/Gender	: 36 Y/M	Registration ON	: 27/Feb/2025 08:31AM
<b>Lab No</b>	<b>: 10132438</b>	Sample Collected ON	: 27/Feb/2025 08:31AM
Referred By	: Dr.RAVI BIGGHE	Sample Received ON	:
Refer Lab/Hosp	: CHARAK NA	Report Generated ON	: 27/Feb/2025 09:36AM

---

### ULTRASOUND STUDY OF KUB

- **Right kidney** is normal in size and position. No hydronephrosis is seen. No calculus or mass lesion is seen. Cortico-medullary differentiation is well maintained. Parenchymal thickness is normal. No scarring is seen. Right kidney measures 90 x 42 mm in size.
- **Left kidney** is normal in size and position. No hydronephrosis is seen. No calculus or mass lesion is seen. Cortico-medullary differentiation is well maintained. Parenchymal thickness is normal. No scarring is seen. Left kidney measures 110 x 40 mm in size.
- **Ureters** Both ureters are not dilated. UVJ are seen normally.
- **Urinary bladder** is normal in contour with **few floating internal echoes in lumen**. No calculus or mass lesion is seen. UB walls are not thickened.
- Bilateral seminal vesicles are seen normally.
- **Prostate** is normal in size and shows homogenous echotexture of parenchyma. No mass lesion is seen.
- **Post void residual urine volume approx 14cc.**

#### IMPRESSION:

- **FEW FLOATING INTERNAL ECHOES IN UB LUMEN - ? CYSTITIS (ADV: URINE R/M).**

Clinical correlation is necessary.

(DR. R.K. SINGH, MD)

Transcribed by Gausiya

---

\*\*\* End Of Report \*\*\*

