Patient Name : Mr. ANIL KUMAR VERMA	Visit No : CHA250035209
Age/Gender : 51 Y/M	Registration ON : 27/Feb/2025 09:38AM
Lab No : 10132505	Sample Collected ON : 27/Feb/2025 09:41AM
Referred By : Dr. DINESH KUMAR BIND	Sample Received ON : 27/Feb/2025 10:05AM
Refer Lab/Hosp : CGHS (DEBIT)	Report Generated ON : 27/Feb/2025 11:26AM
Doctor Advice : USG WHOLE ABDOMEN, LFT, STOOL R/M, CBC+ESR	



Test Name	Result	Unit	Bio. Ref. Range	Method
CBC+ESR (COMPLETE BLOOD COUNT)				
Erythrocyte Sedimentation Rate ESR	8.00		0 - 20	Westergreen



CHARAK

[Checked By]

Print.Date/Time: 27-02-2025 12:05:19

*Patient Identity Has Not Been Verified. Not For Medicolegal



Sharma

DR. NISHANT SHARMA DR. SHADAB Dr. SYED SAIF AHMAD
PATHOLOGIST PATHOLOGIST MD (MICROBIOLOGY)

Patient Name : Mr. ANIL KUMAR VERMA	Visit No : CHA250035209
Age/Gender : 51 Y/M	Registration ON : 27/Feb/2025 09: 38AM
Lab No : 10132505	Sample Collected ON : 27/Feb/2025 09: 41AM
Referred By : Dr. DINESH KUMAR BIND	Sample Received ON : 27/Feb/2025 09: 41AM
Refer Lab/Hosp : CGHS (DEBIT)	Report Generated ON : 27/Feb/2025 10: 21AM
Doctor Advice : USG WHOLE ABDOMEN, LFT, STOOL R/M, CBC+ESR	



Test Name	Result	Unit	Bio. Ref. Range	Method
-----------	--------	------	-----------------	--------

STOOL R/M

STOOL EXAMINATION

Colour (Stool)	Brown	Brown
FORM & CONSISTENCY	SEMI SOLID	Semi Solid
pH-Stool	Acidic (6.5)	
MUCUS	Absent	Absent
BLOOD	Absent	Absent
Parasites	Absent	Absent

CHEMICAL EXAMINATION

Reducing Substance	Absent	
Occult blood (Stool)	Absent	Absent
Microscopic	No ova or cyst seen.	

CHARAK

[Checked By]

Print.Date/Time: 27-02-2025 12:05:22

*Patient Identity Has Not Been Verified. Not For Medicolegal



Sharma

DR. NISHANT SHARMA DR. SHADAB Dr. SYED SAIF AHMAD
PATHOLOGIST PATHOLOGIST MD (MICROBIOLOGY)

Patient Name : Mr. ANIL KUMAR VERMA	Visit No : CHA250035209
Age/Gender : 51 Y/M	Registration ON : 27/Feb/2025 09:38AM
Lab No : 10132505	Sample Collected ON : 27/Feb/2025 09:41AM
Referred By : Dr. DINESH KUMAR BIND	Sample Received ON : 27/Feb/2025 10:05AM
Refer Lab/Hosp : CGHS (DEBIT)	Report Generated ON : 27/Feb/2025 11:26AM
Doctor Advice : USG WHOLE ABDOMEN, LFT, STOOL R/M, CBC+ESR	



Test Name	Result	Unit	Bio. Ref. Range	Method
CBC+ESR (COMPLETE BLOOD COUNT)				
Hb	13.3	g/dl	12 - 15	Non Cyanide
R.B.C. COUNT	6.80	mil/cmm	3.8 - 4.8	Electrical Impedence
PCV	45.9	%	36 - 45	Pulse height detection
MCV	67.3	fL	80 - 96	calculated
MCH	19.5	pg	27 - 33	Calculated
MCHC	29	g/dL	30 - 36	Calculated
RDW	18	%	11 - 15	RBC histogram derivation
RETIC	2.0 %	%	0.5 - 2.5	Microscopy
TOTAL LEUCOCYTES COUNT	6940	/cmm	4000 - 10000	Flocytometry
DIFFERENTIAL LEUCOCYTE COUNT				
NEUTROPHIL	54	%	40 - 75	Flowcytometry
LYMPHOCYTE	39	%	20-40	Flowcytometry
EOSINOPHIL	3	%	1 - 6	Flowcytometry
MONOCYTE	4	%	2 - 10	Flowcytometry
BASOPHIL	0	%	00 - 01	Flowcytometry
PLATELET COUNT	296,000	/cmm	150000 - 450000	Elect Imped..
PLATELET COUNT (MANUAL)	296000	/cmm	150000 - 450000	Microscopy .
Mentzer Index	10			
Peripheral Blood Picture	:			

Red blood cells are increased with microcytic hypochromic, anisocytosis+. Platelets are adequate. No immature cells or parasite seen.



[Checked By]



Sham

DR. NISHANT SHARMA DR. SHADAB Dr. SYED SAIF AHMAD
PATHOLOGIST PATHOLOGIST MD (MICROBIOLOGY)

Patient Name : Mr. ANIL KUMAR VERMA	Visit No : CHA250035209
Age/Gender : 51 Y/M	Registration ON : 27/Feb/2025 09:38AM
Lab No : 10132505	Sample Collected ON : 27/Feb/2025 09:41AM
Referred By : Dr. DINESH KUMAR BIND	Sample Received ON : 27/Feb/2025 10:08AM
Refer Lab/Hosp : CGHS (DEBIT)	Report Generated ON : 27/Feb/2025 11:22AM
Doctor Advice : USG WHOLE ABDOMEN, LFT, STOOL R/M, CBC+ESR	



Test Name	Result	Unit	Bio. Ref. Range	Method
LIVER FUNCTION TEST				
TOTAL BILIRUBIN	0.60	mg/dl	0.4 - 1.1	Diazonium Ion
CONJUGATED (D. Bilirubin)	0.10	mg/dL	0.00-0.30	Diazotization
UNCONJUGATED (I.D. Bilirubin)	0.50	mg/dL	0.1 - 1.0	Calculated
ALK PHOS	91.70	U/L	30 - 120	PNPP, AMP Buffer
SGPT	20.0	U/L	5 - 40	UV without P5P
SGOT	18.0	U/L	5 - 40	UV without P5P

*** End Of Report ***



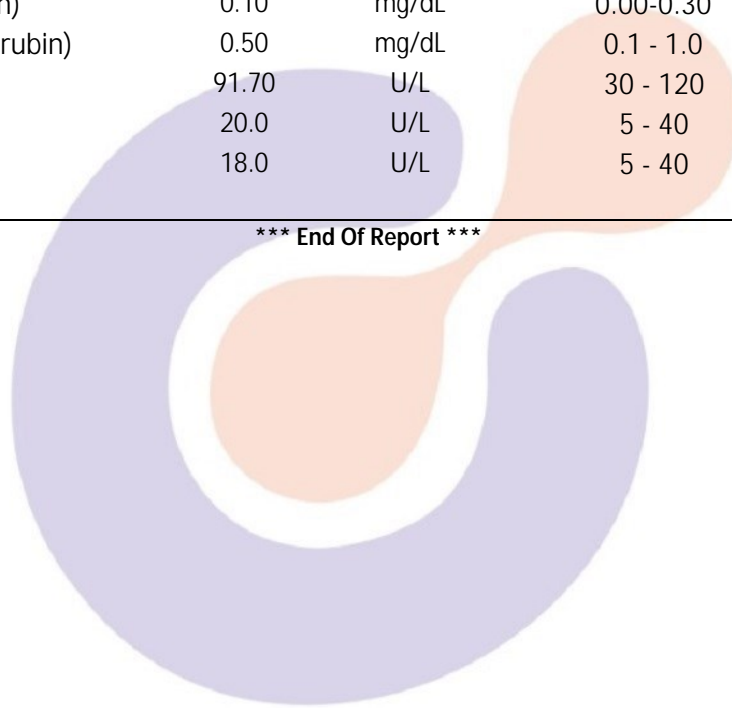

CHARAK



MC-2491

Print.Date/Time: 27-02-2025 12:05:29

*Patient Identity Has Not Been Verified. Not For Medicolegal

[Checked By]



Sham

DR. NISHANT SHARMA PATHOLOGIST
DR. SHADAB PATHOLOGIST
Dr. SYED SAIF AHMAD MD (MICROBIOLOGY)

Patient Name	: Mr. ANIL KUMAR VERMA	Visit No	: CHA250035209
Age/Gender	: 51 Y/M	Registration ON	: 27/Feb/2025 09:38AM
Lab No	: 10132505	Sample Collected ON	: 27/Feb/2025 09:38AM
Referred By	: Dr. DINESH KUMAR BIND	Sample Received ON	:
Refer Lab/Hosp	: CGHS (DEBIT)	Report Generated ON	: 27/Feb/2025 11:29AM

ULTRASOUND STUDY OF WHOLE ABDOMEN

Compromised assessment due to excessive bowel gases.

- **Liver is mildly enlarged in size and shows increased echotexture of liver parenchyma.** No intrahepatic biliary radicle dilatation is seen. No space occupying lesion is seen. Hepatic veins and IVC are seen normally.
- **Gall bladder** is normal in size and shows anechoic lumen. No calculus / mass lesion is seen. GB walls are not thickened.
- **CBD** is normal at porta. No obstructive lesion is seen.
- **Portal vein** Portal vein is normal at porta.
- **Pancreas** is normal in size and shows homogenous echotexture of parenchyma. PD is not dilated. No parenchymal calcification is seen. No peripancreatic collection is seen.
- **Spleen** is normal in size and shows homogenous echotexture of parenchyma. No SOL is seen.
- No retroperitoneal adenopathy is seen.
- No ascites is seen.
- **Both kidneys** are normal in size and position. No hydronephrosis is seen. No calculus or mass lesion is seen. Cortico-medullary differentiation is well maintained. Parenchymal thickness is normal. No scarring is seen. Right kidney measures 85 x 39 mm in size. Left kidney measures 99 x 39 mm in size.
- **Ureters** Both ureters are not dilated. UVJ are seen normally.
- **Urinary bladder** is normal in contour with anechoic lumen. No calculus or mass lesion is seen. UB walls are not thickened.
- Bilateral seminal vesicles are seen normally.
- **Prostate is enlarged in size, measures 34 x 41 x 32 mm with weight of 24gms** and shows homogenous echotexture of parenchyma. No mass lesion is seen.

OPINION:

- **MILD HEPATOMEGALY WITH FATTY INFILTRATION OF LIVER GRADE-I.**
- **PROSTATOMEGALY GRADE-I**

(Possibility of acid peptic disease could not be ruled out).

Clinical correlation is necessary.

[DR. R.K. SINGH, MD]

Transcribed By: Purvi

*** End Of Report ***

