Patient Name : Mr.RAJ KUMAR	Visit No : CHA250035348
Age/Gender : 50 Y/M	Registration ON : 27/Feb/2025 11:38AM
Lab No : 10132644	Sample Collected ON : 27/Feb/2025 11:41AM
Referred By : Dr.BHAGWATI ROOP HOSPITAL	Sample Received ON : 27/Feb/2025 12:05PM
Refer Lab/Hosp : CHARAK NA	Report Generated ON : 27/Feb/2025 01:04PM
Doctor Advice : USG WHOLE ABDOMEN,CHEST PA,LFT	



Test Name	Result	Unit	Bio. Ref. Range	Method
LIVER FUNCTION TEST				
TOTAL BILIRUBIN	1.28	mg/dl	0.4 - 1.1	Diazonium Ion
CONJUGATED (D. Bilirubin)	0.16	mg/dL	0.00-0.30	Diazotization
UNCONJUGATED (I.D. Bilirubin)	1.12	mg/dL	0.1 - 1.0	Calculated
ALK PHOS	109.40	U/L	30 - 120	PNPP, AMP Buffer
SGPT	37.0	U/L	5 - 40	UV without P5P
SGOT	30.0	U/L	5 - 40	UV without P5P

*** End Of Report ***



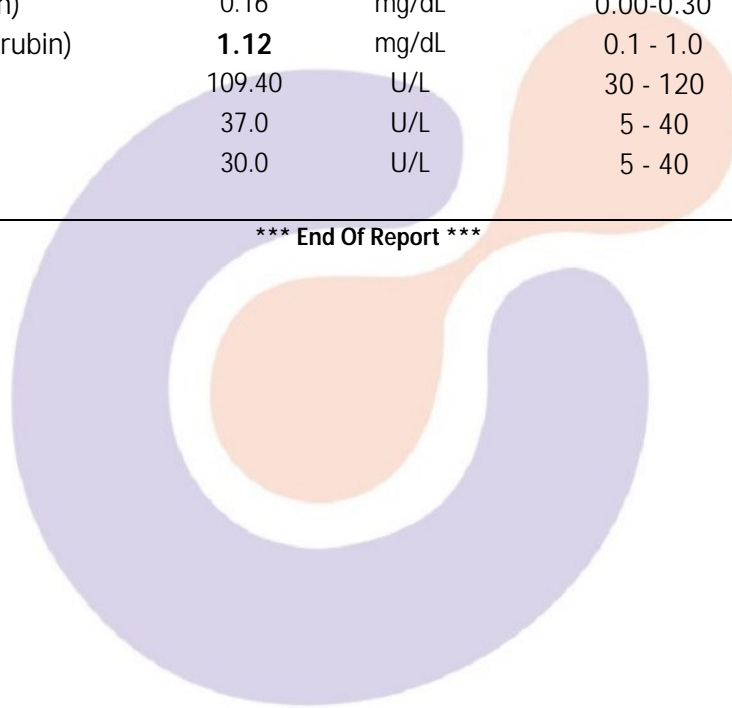

CHARAK



[Checked By]



Sham

DR. NISHANT SHARMA DR. SHADAB Dr. SYED SAIF AHMAD
PATHOLOGIST PATHOLOGIST MD (MICROBIOLOGY)

Patient Name	: Mr.RAJ KUMAR	Visit No	: CHA250035348
Age/Gender	: 50 Y/M	Registration ON	: 27/Feb/2025 11:38AM
Lab No	: 10132644	Sample Collected ON	: 27/Feb/2025 11:38AM
Referred By	: Dr.BHAGWATI ROOP HOSPITAL	Sample Received ON	:
Refer Lab/Hosp	: CHARAK NA	Report Generated ON	: 27/Feb/2025 01:32PM

ULTRASOUND STUDY OF WHOLE ABDOMEN

Compromised assessment due to excessive bowel gases.

- **Liver is mildly enlarged in size and shows increased echotexture of liver parenchyma.** No intrahepatic biliary radicle dilatation is seen. No space occupying lesion is seen. Hepatic veins and IVC are seen normally.
- **Gall bladder** is normal in size and shows anechoic lumen. No calculus / mass lesion is seen. GB walls are not thickened.
- **CBD** is normal at porta. No obstructive lesion is seen.
- **Portal vein** Portal vein is normal at porta.
- **Pancreas** is normal in size and shows homogenous echotexture of parenchyma. PD is not dilated. No parenchymal calcification is seen. No peripancreatic collection is seen.
- **Spleen** is normal in size and shows homogenous echotexture of parenchyma. No SOL is seen.
- No retroperitoneal adenopathy is seen.
- No ascites is seen.
- **Both kidneys** are normal in size and position. No hydronephrosis is seen. **Left kidney shows a concretion measuring 1.9mm at mid pole.** No mass lesion is seen. Cortico-medullary differentiation is well maintained. Parenchymal thickness is normal. No scarring is seen. Right kidney measures 85 x 39 mm in size. Left kidney measures 99 x 39 mm in size.
- **Ureters** Both ureters are not dilated. UVJ are seen normally.
- **Urinary bladder** is normal in contour with anechoic lumen. No calculus or mass lesion is seen. UB walls are not thickened.
- Bilateral seminal vesicles are seen normally.
- **Prostrate** is normal in size, measures 31 x 35 x 35 mm with weight of 20gms and shows homogenous echotexture of parenchyma. No mass lesion is seen.

OPINION:

- **MILD HEPATOMEGALY WITH FATTY INFILTRATION OF LIVER GRADE-I.**
- **LEFT RENAL TINY CONCRETION**

Clinical correlation is necessary.

[DR. R.K. SINGH, MD]

Transcribed By: Purvi



Patient Name	: Mr.RAJ KUMAR	Visit No	: CHA250035348
Age/Gender	: 50 Y/M	Registration ON	: 27/Feb/2025 11:38AM
Lab No	: 10132644	Sample Collected ON	: 27/Feb/2025 11:38AM
Referred By	: Dr.BHAGWATI ROOP HOSPITAL	Sample Received ON	:
Refer Lab/Hosp	: CHARAK NA	Report Generated ON	: 27/Feb/2025 01:43PM

SKIAGRAM CHEST PA VIEW

- Fibro-calcific opacities are seen in right mid zone.
- Calcified nodular opacity is seen in left mid zone .
- Bilateral hilar shadows are prominent.
- Borderline cardiomegaly is present .
- Both CP angles are clear.
- Old fracture right 5-8th ribs are seen .
- Both domes of diaphragm are sharply outlined.

OPINION : ? SEQUELAE OF KOCH'S CHEST.

please compare with previous skiagram.

[DR. RAJESH KUMAR SHARMA, MD]

TRANSCRIBED BY: ANUP

*** End Of Report ***

