

292/05, Tulsidas Marg, Basement Chowk, Lucknow-226 003 Phone: 0522-4062223, 9305548277, 8400888844

9415577933, 9336154100, **Tollfree No.**: 8688360360 **E-mail**: charak1984@gmail.com

CMO Reg. No. RMEE 2445133 NABL Reg. No. MC-2491 Certificate No. MIS-2023-0218

Patient Name : Mr.PRINCE GUPTA Visit No : CHA250035374

 Age/Gender
 : 19 Y/M
 Registration ON
 : 27/Feb/2025 11:58AM

 Lab No
 : 10132670
 Sample Collected ON
 : 27/Feb/2025 11:58AM

Referred By : Dr.KGMU Sample Received ON

Refer Lab/Hosp : CHARAK NA Report Generated ON : 27/Feb/2025 04:05PM

RETROGRADE URETHROGRAM

• There is evidence of a short segment of narrowing at proximal penile urethra with proximal dilatation --? stricture.

MICTURATING CYSTOURETHROGRAM

- Urinary bladder is well distended. No filling defect is seen.
- Posterior urethra is dilated.
- Grade III vesico-ureteric reflux is seen on left side .

Clinical correlation is necessary.

TRANSCRIBED BY: ANUP

[DR. RAJESH KUMAR SHARMA, MD]

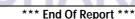



Page 1 of 1