

Patient Name : Mr. SHIV PRASAD CHAUDHARY	Visit No : CHA250035424
Age/Gender : 69 Y/M	Registration ON : 27/Feb/2025 12:32PM
Lab No : 10132720	Sample Collected ON : 27/Feb/2025 12:34PM
Referred By : Dr. RAJIV RASTOGI	Sample Received ON : 27/Feb/2025 12:51PM
Refer Lab/Hosp : CHARAK NA	Report Generated ON : 27/Feb/2025 01:59PM
Doctor Advice : CHEST PA, CREATININE, RANDOM, CBC (WHOLE BLOOD)	



Test Name	Result	Unit	Bio. Ref. Range	Method
CBC (COMPLETE BLOOD COUNT)				
Hb	13.5	g/dl	12 - 15	Non Cyanide
R.B.C. COUNT	4.50	mil/cmm	3.8 - 4.8	Electrical Impedence
PCV	42.6	%	36 - 45	Pulse height detection
MCV	95.5	fL	80 - 96	calculated
MCH	30.3	pg	27 - 33	Calculated
MCHC	31.7	g/dL	30 - 36	Calculated
RDW	12.9	%	11 - 15	RBC histogram derivation
RETIC	0.5 %	%	0.5 - 2.5	Microscopy
TOTAL LEUCOCYTES COUNT	9970	/cmm	4000 - 10000	Flocytometry
DIFFERENTIAL LEUCOCYTE COUNT				
NEUTROPHIL	72	%	40 - 75	Flowcytometry
LYMPHOCYTES	21	%	25 - 45	Flowcytometry
EOSINOPHIL	3	%	1 - 6	Flowcytometry
MONOCYTE	4	%	2 - 10	Flowcytometry
BASOPHIL	0	%	00 - 01	Flowcytometry
PLATELET COUNT	277,000	/cmm	150000 - 450000	Elect Imped..
PLATELET COUNT (MANUAL)	277000	/cmm	150000 - 450000	Microscopy .
Absolute Neutrophils Count	7,178	/cmm	2000 - 7000	Calculated
Absolute Lymphocytes Count	2,094	/cmm	1000-3000	Calculated
Absolute Eosinophils Count	299	/cmm	20-500	Calculated
Absolute Monocytes Count	399	/cmm	200-1000	Calculated
Mentzer Index	21			
Peripheral Blood Picture	:			

Red blood cells are normocytic normochromic. Platelets are adequate. No immature cells or parasite seen



[Checked By]



DR. NISHANT SHARMA
PATHOLOGIST

DR. SHADAB
PATHOLOGIST

Aditi D Agarwal
DR. ADITI D AGARWAL
PATHOLOGIST

Patient Name : Mr. SHIV PRASAD CHAUDHARY	Visit No : CHA250035424
Age/Gender : 69 Y/M	Registration ON : 27/Feb/2025 12:32PM
Lab No : 10132720	Sample Collected ON : 27/Feb/2025 12:34PM
Referred By : Dr. RAJIV RASTOGI	Sample Received ON : 27/Feb/2025 12:39PM
Refer Lab/Hosp : CHARAK NA	Report Generated ON : 27/Feb/2025 01:59PM
Doctor Advice : CHEST PA, CREATININE, RANDOM, CBC (WHOLE BLOOD)	



Test Name	Result	Unit	Bio. Ref. Range	Method
BLOOD SUGAR RANDOM				
BLOOD SUGAR RANDOM	106.7	mg/dl	70 - 170	Hexokinase
SERUM CREATININE				
CREATININE	1.20	mg/dl	0.50 - 1.40	Alkaline picrate-kinetic

*** End Of Report ***



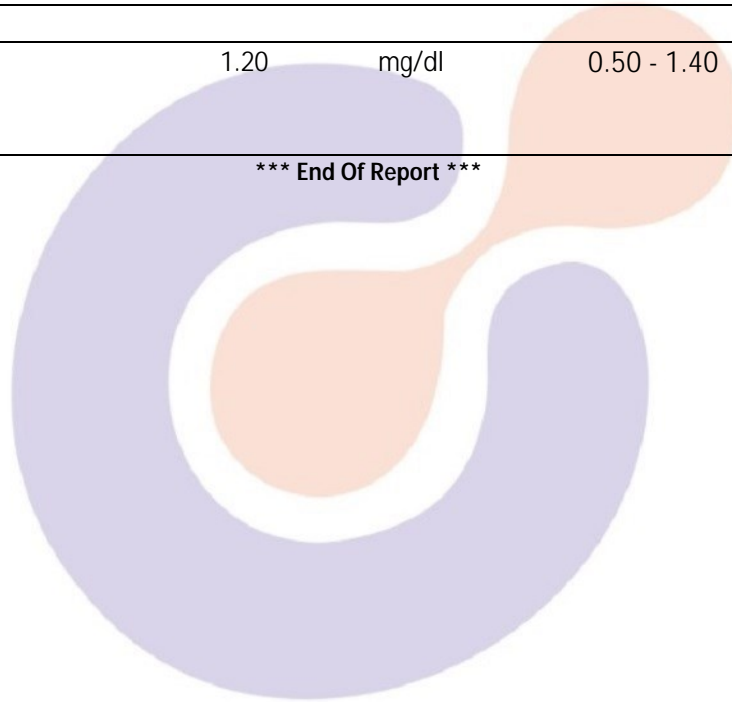

CHARAK



[Checked By]

DR. NISHANT SHARMA PATHOLOGIST
DR. SHADAB PATHOLOGIST
DR. ADITI D AGARWAL PATHOLOGIST

Aditi D. Agarwal

Patient Name	: Mr. SHIV PRASAD CHAUDHARY	Visit No	: CHA250035424
Age/Gender	: 69 Y/M	Registration ON	: 27/Feb/2025 12:32PM
Lab No	: 10132720	Sample Collected ON	: 27/Feb/2025 12:32PM
Referred By	: Dr. RAJIV RASTOGI	Sample Received ON	:
Refer Lab/Hosp	: CHARAK NA	Report Generated ON	: 27/Feb/2025 02:00PM

SKIAGRAM CHEST PA VIEW

- Both lung fields are clear.
- Bilateral hilar shadows are normal.
- Cardiac shadow is at upper limits of normal.
- Both CP angles are clear.
- Soft tissue and bony cage are seen normally.
- Both domes of diaphragm are sharply defined.

OPINION

- **NO ACTIVE LUNG PARENCHYMAL LESION IS DISCERNIBLE.**

ADV: CARDIAC EVALUATION .

Clinical correlation is necessary.

[DR. RAJESH KUMAR SHARMA, MD]

TRANSCRIBED BY: ANUP

*** End Of Report ***

