

292/05, Tulsidas Marg, Basement Chowk, Lucknow-226 003 Phone : 0522-4062223, 9305548277, 8400888844 9415577933, 9336154100, Tollfree No.: 8688360360 E-mail : charak1984@gmail.com

CMO Reg. No. RMEE 2445133 NABL Reg. No. MC-2491 Certificate No. MIS-2023-0218

Patient Name	: Ms.ALIZA	Visit No	: CHA250035473
Age/Gender	: 20 Y/F	Registration ON	: 27/Feb/2025 01:06PM
Lab No	: 10132769	Sample Collected ON	: 27/Feb/2025 01:06PM
Referred By	: Dr.PARVEZ NADEEM	Sample Received ON	:
Refer Lab/Hosp	: CHARAK NA	Report Generated ON	: 27/Feb/2025 02:28PM

CT STUDY OF HEAD

<u>Infratentorial</u>

ЪR

- Cerebellopontine angle and prepontine cisterns are seen normally.
- Fourth ventricle is normal in size and midline in location.
- Cerebellar parenchyma and brain stem appears to be normal.

Supratentorial

- Bilateral cerebral parenchyma shows normal gray and white matter differentiation.
- Third and both lateral ventricles are normal in size.
- Basal cisterns are clear.
- No midline shift is seen.

IMPRESSION:

• NO EVIDENCE SUGGESTIVE OF ANY FOCAL PARENCHYMAL DISEASE OR ANY SPACE OCCUPYING LESION IS IDENTIFIED.

Clinical correlation is necessary.



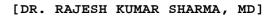

TRANSCRIBED BY: ANUP

*** End Of Report ***

