

292/05, Tulsidas Marg, Basement Chowk, Lucknow-226 003 Phone : 0522-4062223, 9305548277, 8400888844 9415577933, 9336154100, Tollfree No.: 8688360360 E-mail : charak1984@gmail.com

CMO Reg. No. RMEE 2445133 NABL Reg. No. MC-2491 Certificate No. MIS-2023-0218

Patient Name	: Mr.MOHD ASIF	Visit No	: CHA250035485
Age/Gender	: 39 Y/M	Registration ON	: 27/Feb/2025 01:24PM
Lab No	: 10132781	Sample Collected ON	: 27/Feb/2025 01:24PM
Referred By	: Dr.MANISH TANDON	Sample Received ON	:
Refer Lab/Hosp	: CHARAK NA	Report Generated ON	: 27/Feb/2025 03:19PM

ULTRASOUND STUDY OF WHOLE ABDOMEN

- Liver is mildly enlarged in size, and shows homogenously increased echotexture of liver parenchyma. No intrahepatic biliary radicle dilatation is seen. No space occupying lesion is seen. Hepatic veins and IVC are seen normally.
- <u>Gall bladder</u> is normal in size and shows anechoic lumen. No calculus / mass lesion is seen. GB walls are not thickened.
- <u>CBD</u> is normal at porta. No obstructive lesion is seen.
- **<u>Portal vein</u>** Portal vein is normal at porta.
- <u>Pancreas</u> is normal in size and shows homogenous echotexture of parenchyma. PD is not dilated. No parenchymal calcification is seen. No peripancreatic collection is seen.
- <u>Spleen</u> is normal in size and shows homogenous echotexture of parenchyma. No SOL is seen.
- No retroperitoneal adenopathy is seen.
- No ascites is seen.

ЪR

- <u>Both kidneys</u> are normal in size and position. No hydronephrosis is seen. A concretion measuring 3.3mm is seen in mid pole of left kidney .No mass lesion is seen. Cortico-medullary differentiation is well maintained. Parenchymal thickness is normal. No scarring is seen. Right kidney measures 86 x 41 mm in size. Left kidney measures 86 x 44 mm in size.
- **<u>Ureters</u>** Both ureters are not dilated. UVJ are seen normally.
- <u>Urinary bladder</u> is normal in contour with anechoic lumen. No calculus or mass lesion is seen. UB walls are not thickened.
- Bilateral seminal vesicles are seen normally.
- <u>Prostate</u> is normal in size measures 33 x 30 x 26 mm with weight of 13 gms and shows homogenous echotexture of parenchyma. No mass lesion is seen. <u>OPINION:</u>
- MILD HEPATOMEGALY WITH FATTY INFILTRATION OF LIVER GRADE-I.
- LEFT RENAL CONCRETION .

(Possibility of acid peptic disease could not be ruled out).

[DR. R.K SINGH , MD]





Я

292/05, Tulsidas Marg, Basement Chowk, Lucknow-226 003 Phone: 0522-4062223, 9305548277, 8400888844 9415577933, 9336154100, Tollfree No.: 8688360360 E-mail: charak1984@gmail.com

CMO Reg. No. RMEE 2445133 NABL Reg. No. MC-2491 Certificate No. MIS-2023-0218

Patient Name	: Mr.MOHD ASIF	Visit No	: CHA250035485
Age/Gender	: 39 Y/M	Registration ON	: 27/Feb/2025 01:24PM
Lab No	: 10132781	Sample Collected ON	: 27/Feb/2025 01:24PM
Referred By	: Dr.MANISH TANDON	Sample Received ON	:
Refer Lab/Hosp	: CHARAK NA	Report Generated ON	: 27/Feb/2025 03:39PM

SKIAGRAM CHEST PA VIEW

- Both lung fields are clear.
- Bilateral hilar shadows are normal.
- Cardiac shadow is within normal limits.
- Both CP angles are clear.
- Soft tissue and bony cage are seen normally.
- Both domes of diaphragm are sharply defined. <u>IMPRESSION:</u>
- NO ACTIVE LUNG PARENCHYMAL LESI<mark>ON IS DISCERN</mark>IBLE.

SKIAGRAM ABDOMEN (ERECT) AP VIEW

- No free gas is seen under both dome of diaphragm.
- No abnormal air fluid levels are seen.

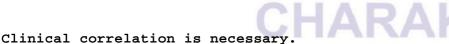

[DR. RAJESH KUMAR SHARMA, MD]

Report typed by GAUSIYA





292/05, Tulsidas Marg, Basement Chowk, Lucknow-226 003 Phone : 0522-4062223, 9305548277, 8400888844 9415577933, 9336154100, Tollfree No.: 8688360360 E-mail : charak1984@gmail.com

CMO Reg. No. RMEE 2445133 NABL Reg. No. MC-2491 Certificate No. MIS-2023-0218

Patient Name	: Mr.MOHD ASIF	Visit No	: CHA250035485
Age/Gender	: 39 Y/M	Registration ON	: 27/Feb/2025 01:24PM
Lab No	: 10132781	Sample Collected ON	: 27/Feb/2025 01:24PM
Referred By	: Dr.MANISH TANDON	Sample Received ON	:
Refer Lab/Hosp	: CHARAK NA	Report Generated ON	: 27/Feb/2025 03:39PM

SKIAGRAM CHEST PA VIEW

- Both lung fields are clear.
- Bilateral hilar shadows are normal.
- Cardiac shadow is within normal limits.
- Both CP angles are clear.
- Soft tissue and bony cage are seen normally.
- Both domes of diaphragm are sharply defined. <u>IMPRESSION:</u>
- NO ACTIVE LUNG PARENCHYMAL LESION IS DISCERNIBLE.

SKIAGRAM ABDOMEN (ERECT) AP VIEW

- No free gas is seen under both dome of diaphragm.
- No abnormal air fluid levels are seen.

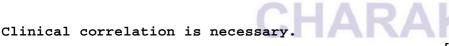

[DR. RAJESH KUMAR SHARMA, MD]

Report typed by GAUSIYA

*** End Of Report ***

