

|  |  |
|--|--|
| Patient Name : Mr.CHAND BABU   | Visit No : CHA250035883                    |
| Age/Gender : 36 Y/M  | Registration ON : 28/Feb/2025 08: 32AM     |
| <b>Lab No : 10133179</b>   | Sample Collected ON : 28/Feb/2025 08: 35AM |
| Referred By : Dr.SUBHASH MISHRA  | Sample Received ON : 28/Feb/2025 08: 35AM  |
| Refer Lab/Hosp : CHARAK NA   | Report Generated ON : 28/Feb/2025 11: 46AM |
| Doctor Advice : CREATININE,FASTING,URIC ACID,URINE COM. EXMAMINATION,ECG,USG WHOLE ABDOMEN |  |



| Test Name           | Result | Unit  | Bio. Ref. Range | Method               |
|---------------------|--------|-------|-----------------|----------------------|
| <b>URIC ACID</b>    |        |       |                 |                      |
| Sample Type : SERUM |        |       |                 |                      |
| SERUM URIC ACID     | 5.5    | mg/dL | 2.40 - 5.70     | Uricase,Colorimetric |

| <b>URINE EXAMINATION REPORT</b> |               |       |               |          |
|---------------------------------|---------------|-------|---------------|----------|
| Colour-U                        | YELLOW        |       | Light Yellow  |          |
| Appearance (Urine)              | CLEAR         |       | Clear         |          |
| Specific Gravity                | <b>1.010</b>  |       | 1.005 - 1.025 |          |
| pH-Urine                        | Neutral (7.0) |       | 4.5 - 8.0     |          |
| PROTEIN                         | PRESENT IN    | mg/dl | ABSENT        | Dipstick |
|                                 | TRACE         |       |               |          |
| Glucose                         | Absent        |       | Absent        |          |
| Ketones                         | Absent        |       | Absent        |          |
| Bilirubin-U                     | Absent        |       | Absent        |          |
| Blood-U                         | Absent        |       | Absent        |          |
| Urobilinogen-U                  | 0.20          | EU/dL | 0.2 - 1.0     |          |
| Leukocytes-U                    | Absent        |       | Absent        |          |
| NITRITE                         | Absent        |       | Absent        |          |
| <b>MICROSCOPIC EXAMINATION</b>  |               |       |               |          |
| Pus cells / hpf                 | Nil           | /hpf  | < 5/hpf       |          |
| Epithelial Cells                | 1-2           | /hpf  | 0 - 5         |          |
| RBC / hpf                       | Nil           |       | < 3/hpf       |          |

CHARAK

[Checked By]



*Sharma*

DR. NISHANT SHARMA PATHOLOGIST    DR. SHADAB PATHOLOGIST    Dr. SYED SAIF AHMAD MD (MICROBIOLOGY)

Print.Date/Time: 28-02-2025 12:20:31

\*Patient Identity Has Not Been Verified. Not For Medicolegal

|  |  |
|--|--|
| Patient Name : Mr.CHAND BABU   | Visit No : CHA250035883                    |
| Age/Gender : 36 Y/M  | Registration ON : 28/Feb/2025 08: 32AM     |
| <b>Lab No : 10133179</b>   | Sample Collected ON : 28/Feb/2025 08: 35AM |
| Referred By : Dr.SUBHASH MISHRA  | Sample Received ON : 28/Feb/2025 09: 11AM  |
| Refer Lab/Hosp : CHARAK NA   | Report Generated ON : 28/Feb/2025 10: 42AM |
| Doctor Advice : CREATININE,FASTING,URIC ACID,URINE COM. EXMAMINATION,ECG,USG WHOLE ABDOMEN |  |



| Test Name               | Result | Unit  | Bio. Ref. Range | Method                   |
|-------------------------|--------|-------|-----------------|--------------------------|
| <b>FASTING</b>          |        |       |                 |                          |
| Blood Sugar Fasting     | 115.0  | mg/dl | 70 - 110        | Hexokinase               |
| <b>SERUM CREATININE</b> |        |       |                 |                          |
| CREATININE              | 0.70   | mg/dl | 0.50 - 1.40     | Alkaline picrate-kinetic |

\*\*\* End Of Report \*\*\*



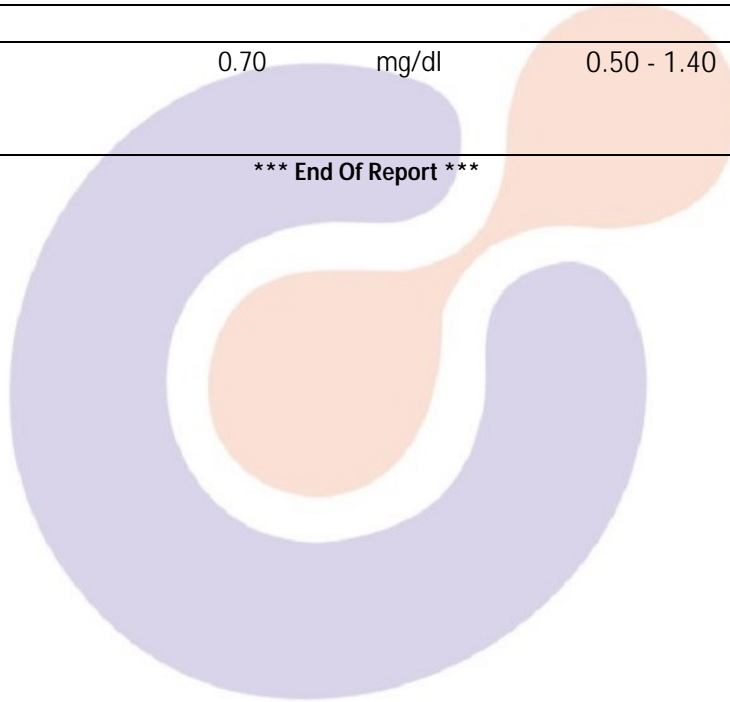

**CHARAK**



*Sham*

---

|                |                     |                     |                       |
|----------------|---------------------|---------------------|-----------------------|
| Patient Name   | : Mr.CHAND BABU     | Visit No            | : CHA250035883        |
| Age/Gender     | : 36 Y/M            | Registration ON     | : 28/Feb/2025 08:32AM |
| <b>Lab No</b>  | <b>: 10133179</b>   | Sample Collected ON | : 28/Feb/2025 08:32AM |
| Referred By    | : Dr.SUBHASH MISHRA | Sample Received ON  | :                     |
| Refer Lab/Hosp | : CHARAK NA         | Report Generated ON | : 28/Feb/2025 10:41AM |

---

### **ECG -REPORT**

RATE : 70 bpm

\* RHYTHM : Sinus Rhythm with VPC

\* P wave : Normal

\* PR interval : Normal

\* QRS Axis : Normal

Duration : Normal

Configuration : Normal

\* ST-T Changes : None

\* QT interval :

\* QTc interval : Sec.

\* Other :

**OPINION:** VPC , REST NORMAL ECG  
(FINDING TO BE CORRELATED CLINICALLY )

**[DR. PANKAJ RASTOGI, MD, DM]**



PR.

---

|                |                     |                     |                       |
|----------------|---------------------|---------------------|-----------------------|
| Patient Name   | : Mr.CHAND BABU     | Visit No            | : CHA250035883        |
| Age/Gender     | : 36 Y/M            | Registration ON     | : 28/Feb/2025 08:32AM |
| <b>Lab No</b>  | <b>: 10133179</b>   | Sample Collected ON | : 28/Feb/2025 08:32AM |
| Referred By    | : Dr.SUBHASH MISHRA | Sample Received ON  | :                     |
| Refer Lab/Hosp | : CHARAK NA         | Report Generated ON | : 28/Feb/2025 09:22AM |

---



---

|                |                     |                     |                       |
|----------------|---------------------|---------------------|-----------------------|
| Patient Name   | : Mr.CHAND BABU     | Visit No            | : CHA250035883        |
| Age/Gender     | : 36 Y/M            | Registration ON     | : 28/Feb/2025 08:32AM |
| <b>Lab No</b>  | <b>: 10133179</b>   | Sample Collected ON | : 28/Feb/2025 08:32AM |
| Referred By    | : Dr.SUBHASH MISHRA | Sample Received ON  | :                     |
| Refer Lab/Hosp | : CHARAK NA         | Report Generated ON | : 28/Feb/2025 09:22AM |

---

### **ULTRASOUND STUDY OF WHOLE ABDOMEN**

#### ***Excessive gaseous abdomen***

- **Liver** is **mildly enlarged in size measures 155 mm and shows increased echotexture of liver parenchyma**. No intrahepatic biliary radicle dilatation is seen. No space occupying lesion is seen. Hepatic veins and IVC are seen normally.
- **Gall bladder** is normal in size and shows anechoic lumen. No calculus / mass lesion is seen. GB walls are not thickened.
- **CBD** is normal at porta. No obstructive lesion is seen.
- **Portal vein** Portal vein is normal at porta.
- **Pancreas** is normal in size and shows homogenous echotexture of parenchyma. PD is not dilated. No parenchymal calcification is seen. No peripancreatic collection is seen.
- **Spleen** is normal in size and shows homogenous echotexture of parenchyma. No SOL is seen.
- No retroperitoneal adenopathy is seen.
- No ascites is seen.
- **Both kidneys** are normal in size and position. No hydronephrosis is seen. **A small concretion of size 3.1 mm is seen at mid pole of left kidney**. No mass lesion is seen. Cortico-medullary differentiation is well maintained. Parenchymal thickness is normal. No scarring is seen. Right kidney measures 95 x 45 mm in size. Left kidney measures 95 x 44 mm in size.
- **Ureters** Both ureters are not dilated. UVJ are seen normally.
- **Urinary bladder** is partially distended with anechoic lumen. No calculus or mass lesion is seen. UB walls are not thickened.
- Bilateral seminal vesicles are seen normally.
- **Prostate** is normal in size and shows homogenous echotexture of parenchyma. No mass lesion is seen.

#### **OPINION:**

- **Mild hepatomegaly with fatty infiltration of liver grade-I.**
- **Small left renal concretion.**

**(Possibility of acid peptic disease could not be ruled out).**

**Clinical correlation is necessary.**

**[DR. R. K. SINGH, MD]**

Transcribed by Rachna

---

\*\*\* End Of Report \*\*\*



---

|                |                     |                     |                       |
|----------------|---------------------|---------------------|-----------------------|
| Patient Name   | : Mr.CHAND BABU     | Visit No            | : CHA250035883        |
| Age/Gender     | : 36 Y/M            | Registration ON     | : 28/Feb/2025 08:32AM |
| <b>Lab No</b>  | <b>: 10133179</b>   | Sample Collected ON | : 28/Feb/2025 08:32AM |
| Referred By    | : Dr.SUBHASH MISHRA | Sample Received ON  | :                     |
| Refer Lab/Hosp | : CHARAK NA         | Report Generated ON | : 28/Feb/2025 09:22AM |

---

