

292/05, Tulsidas Marg, Basement Chowk, Lucknow-226 003 Phone : 0522-4062223, 9305548277, 8400888844 9415577933, 9336154100, Tollfree No.: 8688360360 E-mail : charak1984@gmail.com

CMO Reg. No. RMEE 2445133 NABL Reg. No. MC-2491 Certificate No. MIS-2023-0218

Patient Name	: Ms.KARISHMA	Visit No	: CHA250036022
Age/Gender	: 24 Y/F	Registration ON	: 28/Feb/2025 10:35AM
Lab No	: 10133318	Sample Collected ON	: 28/Feb/2025 10:35AM
Referred By	: Dr.PRASHANT SHUKLA	Sample Received ON	:
Refer Lab/Hosp	: CHARAK NA	Report Generated ON	: 28/Feb/2025 11:18AM

CT STUDY OF HEAD

<u>Infratentorial</u>

ЪЯ.

- Cerebellopontine angle and prepontine cisterns are seen normally.
- Fourth ventricle is normal in size and midline in location.
- Cerebellar parenchyma and brain stem appears to be normal.

Supratentorial

- Bilateral cerebral parenchyma shows normal gray and white matter differentiation.
- Third and both lateral ventricles are normal in size.
- Basal cisterns are clear.
- No midline shift is seen.

IMPRESSION:

• NO EVIDENCE SUGGESTIVE OF ANY FOCAL PARENCHYMAL DISEASE OR ANY SPACE OCCUPYING LESION IS IDENTIFIED.

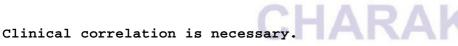

[DR. RAJESH KUMAR SHARMA, MD]

Report typed by GAUSIYA

