Charak dhar DIAGNOSTICS Pvt. Ltd.

292/05, Tulsidas Marg, Basement Chowk, Lucknow-226 003 Phone: 0522-4062223, 9305548277, 8400888844 9415577933, 9336154100, Tollfree No.: 8688360360 E-mail: charak1984@gmail.com

CMO Reg. No. RMEE 2445133 NABL Reg. No. MC-2491 Certificate No. MIS-2023-0218

Patient Name	: Baby.JAYA	Visit No	: CHA250036449
Age/Gender	: 5 Y/F	Registration ON	: 28/Feb/2025 05:30PM
Lab No	: 10133745	Sample Collected ON	: 28/Feb/2025 05:30PM
Referred By	: Dr.CANKIDS-KIDSCAN	Sample Received ON	:
Refer Lab/Hosp	: CREDIT CLIENT	Report Generated ON	: 28/Feb/2025 07:11PM

CT THORAX

PR.

HRCT STUDY OF THORAX

- Few fibro-atelectatic bands are seen in bilateral lungs. Rest of the lung fields are clear and show normal pulmonary architecture. No evidence of any other parenchymal opacity is seen.
- No pleural effusion is seen on either side.
- Few subcentimeteric mediastinal lymph nodes are seen
- Trachea is central.
- Heart size is normal.
- Esophagus is seen normally.

OPINION:

• NO OBVIOUS SIGNIFICANT ABNORMALITY DETECTED.

Clinical correlation is necessary.



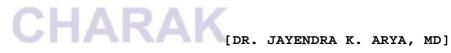

*** End Of Report ***

