

Patient Name : Ms. POONAM	Visit No : CHA250036739
Age/Gender : 40 Y/F	Registration ON : 01/Mar/2025 09:50AM
Lab No : 10134035	Sample Collected ON : 01/Mar/2025 09:53AM
Referred By : SELF	Sample Received ON : 01/Mar/2025 10:14AM
Refer Lab/Hosp : CHARAK NA	Report Generated ON : 01/Mar/2025 11:42AM
Doctor Advice : LFT,CBC (WHOLE BLOOD),USG WHOLE ABDOMEN	



Test Name	Result	Unit	Bio. Ref. Range	Method
CBC (COMPLETE BLOOD COUNT)				
Hb	11.5	g/dl	12 - 15	Non Cyanide
R.B.C. COUNT	4.60	mil/cmm	3.8 - 4.8	Electrical Impedence
PCV	41.3	%	36 - 45	Pulse hieght detection
MCV	89.2	fL	80 - 96	calculated
MCH	24.8	pg	27 - 33	Calculated
MCHC	27.8	g/dL	30 - 36	Calculated
RDW	21.3	%	11 - 15	RBC histogram derivation
RETIC	1.0 %	%	0.5 - 2.5	Microscopy
TOTAL LEUCOCYTES COUNT	4060	/cmm	4000 - 10000	Flocytometry
DIFFERENTIAL LEUCOCYTE COUNT				
NEUTROPHIL	65	%	40 - 75	Flowcytometry
LYMPHOCYTES	28	%	25 - 45	Flowcytometry
EOSINOPHIL	2	%	1 - 6	Flowcytometry
MONOCYTE	5	%	2 - 10	Flowcytometry
BASOPHIL	0	%	00 - 01	Flowcytometry
PLATELET COUNT	141,000	/cmm	150000 - 450000	Elect Imped..
PLATELET COUNT (MANUAL)	150,000	/cmm	150000 - 450000	Microscopy .
Absolute Neutrophils Count	2,639	/cmm	2000 - 7000	Calculated
Absolute Lymphocytes Count	1,137	/cmm	1000-3000	Calculated
Absolute Eosinophils Count	81	/cmm	20-500	Calculated
Absolute Monocytes Count	203	/cmm	200-1000	Calculated
Mentzer Index	19			
Peripheral Blood Picture	:			

Red blood cells are macrocytic with microcytic hypochromic. Platelets are adequate. No immature cells or parasite seen.



[Checked By]



Sham

DR. NISHANT SHARMA PATHOLOGIST DR. SHADAB PATHOLOGIST Dr. SYED SAIF AHMAD MD (MICROBIOLOGY)

Patient Name : Ms.POONAM	Visit No : CHA250036739
Age/Gender : 40 Y/F	Registration ON : 01/Mar/2025 09:50AM
Lab No : 10134035	Sample Collected ON : 01/Mar/2025 09:53AM
Referred By : SELF	Sample Received ON : 01/Mar/2025 10:14AM
Refer Lab/Hosp : CHARAK NA	Report Generated ON : 01/Mar/2025 11:09AM
Doctor Advice : LFT,CBC (WHOLE BLOOD),USG WHOLE ABDOMEN	



Test Name	Result	Unit	Bio. Ref. Range	Method
LIVER FUNCTION TEST				
TOTAL BILIRUBIN	0.82	mg/dl	0.4 - 1.1	Diazonium Ion
CONJUGATED (D. Bilirubin)	0.17	mg/dL	0.00-0.30	Diazotization
UNCONJUGATED (I.D. Bilirubin)	0.65	mg/dL	0.1 - 1.0	Calculated
ALK PHOS	80.70	U/L	30 - 120	PNPP, AMP Buffer
SGPT	19.0	U/L	5 - 40	UV without P5P
SGOT	28.0	U/L	5 - 40	UV without P5P

*** End Of Report ***



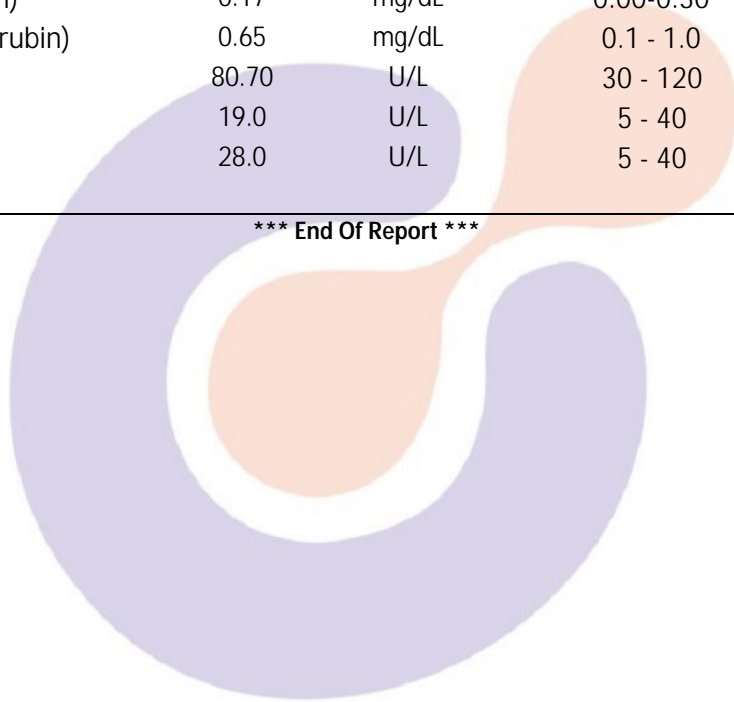

CHARAK



[Checked By]



Sham

DR. NISHANT SHARMA DR. SHADAB Dr. SYED SAIF AHMAD
PATHOLOGIST PATHOLOGIST MD (MICROBIOLOGY)

Patient Name : Ms.POONAM Visit No : CHA250036739
Age/Gender : 40 Y/F Registration ON : 01/Mar/2025 09:50AM
Lab No : 10134035 Sample Collected ON : 01/Mar/2025 09:50AM
Referred By : Dr.SELF Sample Received ON :
Refer Lab/Hosp : CHARAK NA Report Generated ON : 01/Mar/2025 12:26PM

ULTRASOUND STUDY OF WHOLE ABDOMEN

Excessive gaseous abdomen

- **Liver** is mildly enlarged in size (~155mm) and shows increased echotexture of liver parenchyma. No intrahepatic biliary radicle dilatation is seen. No space occupying lesion is seen. Hepatic veins and IVC are seen normally.
- **Gall bladder** is normal in size and shows anechoic lumen. No calculus / mass lesion is seen. GB walls are not thickened.
- **CBD** is normal at porta. No obstructive lesion is seen.
- **Portal vein** Portal vein is normal at porta.
- **Pancreas** is normal in size and shows homogenous echotexture of parenchyma. PD is not dilated. No parenchymal calcification is seen. No peripancreatic collection is seen.
- **Spleen** is normal in size and shows homogenous echotexture of parenchyma. No SOL is seen.
- No retroperitoneal adenopathy is seen.
- No ascites is seen.
- **Both kidneys** are normal in size and position. No hydronephrosis is seen. No calculus or mass lesion is seen. Cortico-medullary differentiation is well maintained. Parenchymal thickness is normal. No scarring is seen. Right kidney measures 92 x 42 mm in size. Left kidney measures 101 x 44 mm in size.
- **Ureters** Both ureters are not dilated. UVJ are seen normally.
- **Urinary bladder** is inadequate distended (patient is unable to wait for full bladder on persistence request).
- **Uterus** is mildly bulky in size, measures 91 x 54 x 43 mm and shows homogenous myometrial echotexture. Endometrial thickness measures 10 mm. **Tiny echogenic focus size approx 6 x 5mm in endometrial cavity - ? nature / ? polyp.**
- **Cervix** is normal.
- **Both ovaries** are normal in size and echotexture.
- No adnexal mass lesion is seen.
- No free fluid is seen in Cul-de-Sac.

OPINION:

- **MILD HEPATOMEGALY WITH FATTY INFILTRATION OF LIVER GRADE-I.**
- **MILDLY BULKY UTERUS WITH TINY ECHOGENIC FOCUS IN ENDOMETRIAL CAVITY - ? NATURE / ? ENDOMETRIAL POLYP (ADV: TVS FOR FURTHER EVALUATION).**

(Possibility of acid peptic disease could not be ruled out).

Clinical correlation is necessary.

[DR. R. K. SINGH, MD]

Transcribed by Gausiya

*** End Of Report ***



Patient Name	: Ms.POONAM	Visit No	: CHA250036739
Age/Gender	: 40 Y/F	Registration ON	: 01/Mar/2025 09:50AM
Lab No	: 10134035	Sample Collected ON	: 01/Mar/2025 09:50AM
Referred By	: Dr.SELF	Sample Received ON	:
Refer Lab/Hosp	: CHARAK NA	Report Generated ON	: 01/Mar/2025 12:26PM

