Patient Name : Mr. DEEPANSHU	Visit No : CHA250036880
Age/Gender : 21 Y/M	Registration ON : 01/Mar/2025 11:24AM
Lab No : 10134176	Sample Collected ON : 01/Mar/2025 11:25AM
Referred By : Dr. UC SRIVASTAVA	Sample Received ON : 01/Mar/2025 11:52AM
Refer Lab/Hosp : CHARAK NA	Report Generated ON : 01/Mar/2025 01:14PM
Doctor Advice : CBC (WHOLE BLOOD), TYPHOID IGG & IGM, LFT, USG WHOLE ABDOMEN	



Test Name	Result	Unit	Bio. Ref. Range	Method
TYPHOID IGG & IGM				
TYPHOID IgG	POSITIVE		NEGATIVE	
TYPHOID IGM	POSITIVE		NEGATIVE	



CHARAK

[Checked By]



Print.Date/Time: 01-03-2025 13:50:22

*Patient Identity Has Not Been Verified. Not For Medicolegal

DR. NISHANT SHARMA
PATHOLOGIST

DR. SHADAB
PATHOLOGIST

Dr. SYED SAIF AHMAD
MD (MICROBIOLOGY)

Patient Name : Mr. DEEPANSHU	Visit No : CHA250036880
Age/Gender : 21 Y/M	Registration ON : 01/Mar/2025 11:24AM
Lab No : 10134176	Sample Collected ON : 01/Mar/2025 11:25AM
Referred By : Dr. UC SRIVASTAVA	Sample Received ON : 01/Mar/2025 11:52AM
Refer Lab/Hosp : CHARAK NA	Report Generated ON : 01/Mar/2025 01:04PM
Doctor Advice : CBC (WHOLE BLOOD), TYPHOID IGG & IGM, LFT, USG WHOLE ABDOMEN	



Test Name	Result	Unit	Bio. Ref. Range	Method
CBC (COMPLETE BLOOD COUNT)				
Hb	14.1	g/dl	12 - 15	Non Cyanide
R.B.C. COUNT	4.50	mil/cmm	3.8 - 4.8	Electrical Impedence
PCV	41.9	%	36 - 45	Pulse height detection
MCV	92.9	fL	80 - 96	calculated
MCH	31.3	pg	27 - 33	Calculated
MCHC	33.7	g/dL	30 - 36	Calculated
RDW	12.4	%	11 - 15	RBC histogram derivation
RETIC	0.9 %	%	0.5 - 2.5	Microscopy
TOTAL LEUCOCYTES COUNT	9200	/cmm	4000 - 10000	Flocytometry
DIFFERENTIAL LEUCOCYTE COUNT				
NEUTROPHIL	70	%	40 - 75	Flowcytometry
LYMPHOCYTES	24	%	25 - 45	Flowcytometry
EOSINOPHIL	2	%	1 - 6	Flowcytometry
MONOCYTE	4	%	2 - 10	Flowcytometry
BASOPHIL	0	%	00 - 01	Flowcytometry
PLATELET COUNT	225,000	/cmm	150000 - 450000	Elect Imped..
PLATELET COUNT (MANUAL)	225000	/cmm	150000 - 450000	Microscopy .
Absolute Neutrophils Count	6,440	/cmm	2000 - 7000	Calculated
Absolute Lymphocytes Count	2,208	/cmm	1000-3000	Calculated
Absolute Eosinophils Count	184	/cmm	20-500	Calculated
Absolute Monocytes Count	368	/cmm	200-1000	Calculated
Mentzer Index	21			
Peripheral Blood Picture	:			

Red blood cells are normocytic normochromic. Platelets are adequate. No immature cells or parasite seen.



[Checked By]



Sham

DR. NISHANT SHARMA DR. SHADAB Dr. SYED SAIF AHMAD
PATHOLOGIST PATHOLOGIST MD (MICROBIOLOGY)

Patient Name : Mr. DEEPANSHU	Visit No : CHA250036880
Age/Gender : 21 Y/M	Registration ON : 01/Mar/2025 11:24AM
Lab No : 10134176	Sample Collected ON : 01/Mar/2025 11:25AM
Referred By : Dr. UC SRIVASTAVA	Sample Received ON : 01/Mar/2025 11:52AM
Refer Lab/Hosp : CHARAK NA	Report Generated ON : 01/Mar/2025 12:48PM
Doctor Advice : CBC (WHOLE BLOOD), TYPHOID IGG & IGM, LFT, USG WHOLE ABDOMEN	



Test Name	Result	Unit	Bio. Ref. Range	Method
LIVER FUNCTION TEST				
TOTAL BILIRUBIN	0.89	mg/dl	0.4 - 1.1	Diazonium Ion
CONJUGATED (D. Bilirubin)	0.19	mg/dL	0.00-0.30	Diazotization
UNCONJUGATED (I.D. Bilirubin)	0.70	mg/dL	0.1 - 1.0	Calculated
ALK PHOS	104.20	U/L	30 - 120	PNPP, AMP Buffer
SGPT	22.0	U/L	5 - 40	UV without P5P
SGOT	21.0	U/L	5 - 40	UV without P5P

*** End Of Report ***



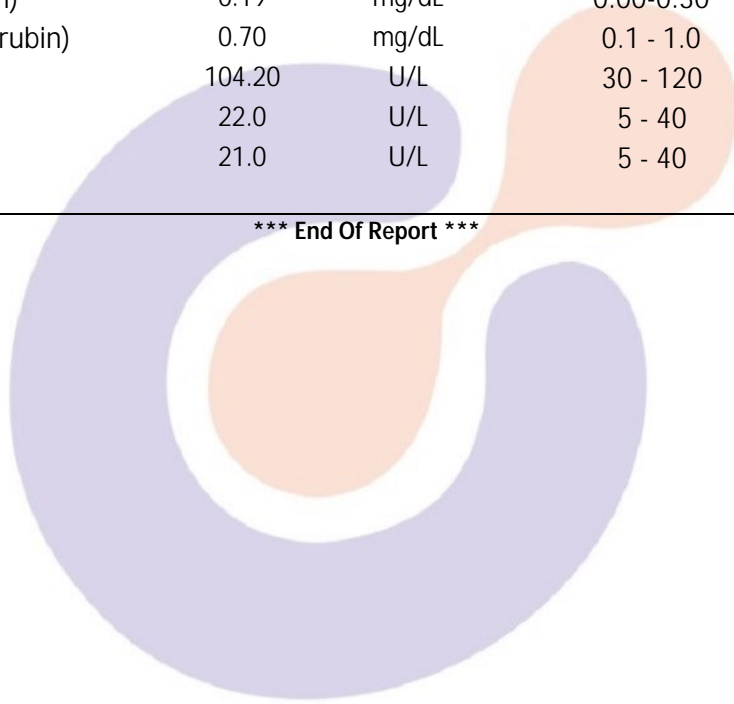

CHARAK



[Checked By]



Sham

DR. NISHANT SHARMA
PATHOLOGIST

DR. SHADAB
PATHOLOGIST

Dr. SYED SAIF AHMAD
MD (MICROBIOLOGY)

Patient Name	: Mr.DEEPANSHU	Visit No	: CHA250036880
Age/Gender	: 21 Y/M	Registration ON	: 01/Mar/2025 11:24AM
Lab No	: 10134176	Sample Collected ON	: 01/Mar/2025 11:24AM
Referred By	: Dr.UC SRIVASTAVA	Sample Received ON	:
Refer Lab/Hosp	: CHARAK NA	Report Generated ON	: 01/Mar/2025 11:57AM

ULTRASOUND STUDY OF WHOLE ABDOMEN

Excessive gaseous abdomen

- **Liver** is mildly enlarged in size, and shows homogenously increased echotexture of liver parenchyma. No intrahepatic biliary radicle dilatation is seen. No space occupying lesion is seen. Hepatic veins and IVC are seen normally.
- **Gall bladder** is normal in size and shows anechoic lumen. No calculus / mass lesion is seen. GB walls are not thickened.
- **CBD** is normal at porta. No obstructive lesion is seen.
- **Portal vein** Portal vein is normal at porta.
- **Pancreas** is normal in size and shows homogenous echotexture of parenchyma. PD is not dilated. No parenchymal calcification is seen. No peripancreatic collection is seen.
- **Spleen** is normal in size and shows homogenous echotexture of parenchyma. No SOL is seen.
- No retroperitoneal adenopathy is seen.
- No ascites is seen.
- **Both kidneys** are normal in size and position. No hydronephrosis is seen. No calculus or mass lesion is seen. Cortico-medullary differentiation is well maintained. Parenchymal thickness is normal. No scarring is seen. Right kidney measures 90 x 39 mm in size. Left kidney measures 91 x 43 mm in size.
- **Ureters** Both ureters are not dilated. UVJ are seen normally.
- **Urinary bladder** is normal in contour with anechoic lumen. No calculus or mass lesion is seen. UB walls are not thickened.
- Bilateral seminal vesicles are seen normally.
- **Prostate** is normal in size measures 31 x 29 x 36 mm with weight of 17 gms and shows homogenous echotexture of parenchyma. No mass lesion is seen.

OPINION:

- **MILD HEPATOMEGALY WITH FATTY INFILTRATION OF LIVER GRADE-I.**
(Possibility of acid peptic disease could not be ruled out).

Clinical correlation is necessary.

[DR. R.K SINGH , MD]

*** End Of Report ***

