

Patient Name : Ms.YUSBA	Visit No : CHA250036971
Age/Gender : 25 Y/F	Registration ON : 01/Mar/2025 12:24PM
Lab No : 10134267	Sample Collected ON : 01/Mar/2025 12:26PM
Referred By : Dr.KAYNAT FATIMA	Sample Received ON : 01/Mar/2025 12:43PM
Refer Lab/Hosp : CHARAK NA	Report Generated ON : 01/Mar/2025 02:39PM
Doctor Advice : CBC (WHOLE BLOOD),LFT,USG OBSTETRICS	



Test Name	Result	Unit	Bio. Ref. Range	Method
CBC (COMPLETE BLOOD COUNT)				
Hb	12.6	g/dl	12 - 15	Non Cyanide
R.B.C. COUNT	4.70	mil/cmm	3.8 - 4.8	Electrical Impedence
PCV	40.2	%	36 - 45	Pulse hieght detection
MCV	85.9	fL	80 - 96	calculated
MCH	26.9	pg	27 - 33	Calculated
MCHC	31.3	g/dL	30 - 36	Calculated
RDW	15.2	%	11 - 15	RBC histogram derivation
RETIC	0.9 %	%	0.5 - 2.5	Microscopy
TOTAL LEUCOCYTES COUNT	8850	/cmm	4000 - 10000	Flocytometry
DIFFERENTIAL LEUCOCYTE COUNT				
NEUTROPHIL	77	%	40 - 75	Flowcytometry
LYMPHOCYTES	15	%	25 - 45	Flowcytometry
EOSINOPHIL	5	%	1 - 6	Flowcytometry
MONOCYTE	3	%	2 - 10	Flowcytometry
BASOPHIL	0	%	00 - 01	Flowcytometry
PLATELET COUNT	287,000	/cmm	150000 - 450000	Elect Imped..
PLATELET COUNT (MANUAL)	287000	/cmm	150000 - 450000	Microscopy .
Absolute Neutrophils Count	6,814	/cmm	2000 - 7000	Calculated
Absolute Lymphocytes Count	1,328	/cmm	1000-3000	Calculated
Absolute Eosinophils Count	442	/cmm	20-500	Calculated
Absolute Monocytes Count	266	/cmm	200-1000	Calculated
Mentzer Index	18			
Peripheral Blood Picture	:			

Red blood cells are normocytic normochromic with anisocytosis+. Platelets are adequate. No immature cells or parasite seen.



[Checked By]



Sham

DR. NISHANT SHARMA PATHOLOGIST
DR. SHADAB PATHOLOGIST
Dr. SYED SAIF AHMAD MD (MICROBIOLOGY)

Patient Name : Ms.YUSBA	Visit No : CHA250036971
Age/Gender : 25 Y/F	Registration ON : 01/Mar/2025 12:24PM
Lab No : 10134267	Sample Collected ON : 01/Mar/2025 12:26PM
Referred By : Dr.KAYNAT FATIMA	Sample Received ON : 01/Mar/2025 12:43PM
Refer Lab/Hosp : CHARAK NA	Report Generated ON : 01/Mar/2025 02:13PM
Doctor Advice : CBC (WHOLE BLOOD),LFT,USG OBSTETRICS	



Test Name	Result	Unit	Bio. Ref. Range	Method
LIVER FUNCTION TEST				
TOTAL BILIRUBIN	0.64	mg/dl	0.4 - 1.1	Diazonium Ion
CONJUGATED (D. Bilirubin)	0.15	mg/dL	0.00-0.30	Diazotization
UNCONJUGATED (I.D. Bilirubin)	0.49	mg/dL	0.1 - 1.0	Calculated
ALK PHOS	149.50	U/L	30 - 120	PNPP, AMP Buffer
SGPT	80.0	U/L	5 - 40	UV without P5P
SGOT	34.0	U/L	5 - 40	UV without P5P

*** End Of Report ***



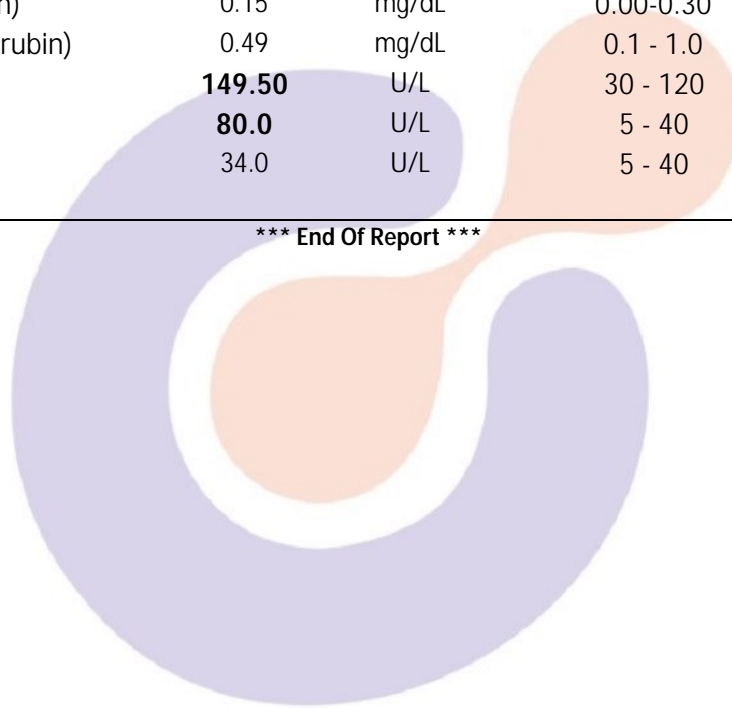

CHARAK



[Checked By]



Sham

DR. NISHANT SHARMA DR. SHADAB Dr. SYED SAIF AHMAD
PATHOLOGIST PATHOLOGIST MD (MICROBIOLOGY)

Patient Name	: Ms. YUSBA	Visit No	: CHA250036971
Age/Gender	: 25 Y/F	Registration ON	: 01/Mar/2025 02:01PM
Lab No	: 10134267	Sample Collected ON	: 01/Mar/2025 02:01PM
Referred By	: Dr.KAYNAT FATIMA	Sample Received ON	:
Refer Lab/Hosp	: CHARAK NA	Report Generated ON	: 01/Mar/2025 02:39PM

ULTRASOUND STUDY FOR FETAL WELL BEING (NOT ANOMALY SCAN)

- Single gestation sac with single live foetus is seen in uterine cavity.
- CRL measures 13.8 mm corresponding to POG of 7 weeks + 5 days.
- Foetal heart rate is 162/minute.
- Decidual reaction is normal. No perigestational collection is seen.
- Cervical OS is closed.
- Cervical length (measures 3.4 cm) and width is normal.
- Both ovaries are normal in size and echotexture.
- No adnexal mass lesion is seen.
- EDD is approximately 13/10/2025.

IMPRESSION:

- **EARLY LIVE INTRAUTERINE PREGNANCY OF 7 WEEKS + 5 DAYS (\pm 7 DAYS).**

**ADV : NT-NB scan between 12-13 weeks 6 days with double marker
TIFFA scan between 18-21 weeks with quadruple marker between 16-21 weeks.**

Note:-- I Dr. Nisma Waheed, declare that while conducting ultrasound study of Mrs. Yusba, I have neither detected nor disclosed the sex of her foetus to any body in any manner. All congenital anomalies can't be excluded on ultrasound.

Clinical correlation is necessary.

**DR. NISMA WAHEED
MD, RADIODIAGNOSIS**

(Transcribed by Rachna)

*** End Of Report ***

