

Patient Name : Mr. VP PANDEY	Visit No : CHA250037511
Age/Gender : 88 Y/M	Registration ON : 02/Mar/2025 09:59AM
Lab No : 10134806	Sample Collected ON : 02/Mar/2025 10:01AM
Referred By : Dr. MANISH MAURYA	Sample Received ON : 02/Mar/2025 10:19AM
Refer Lab/Hosp : CGHS (BILLING)	Report Generated ON : 02/Mar/2025 11:26AM
Doctor Advice : CT UROGRAPHY, CT KUB (contrast), URINE C/S, URINE COM. EXAMINATION, PT/PC/INR, KIDNEY FUNCTION TEST - I, CBC+ESR	



Test Name	Result	Unit	Bio. Ref. Range	Method
CBC+ESR (COMPLETE BLOOD COUNT)				
Erythrocyte Sedimentation Rate ESR	8.00		0 - 20	Westergreen



CHARAK

[Checked By]

Print.Date/Time: 02-03-2025 16:55:08

*Patient Identity Has Not Been Verified. Not For Medicolegal



Sharma

DR. NISHANT SHARMA DR. SHADAB Dr. SYED SAIF AHMAD
PATHOLOGIST PATHOLOGIST MD (MICROBIOLOGY)

Patient Name : Mr. VP PANDEY	Visit No : CHA250037511
Age/Gender : 88 Y/M	Registration ON : 02/Mar/2025 09:59AM
Lab No : 10134806	Sample Collected ON : 02/Mar/2025 10:01AM
Referred By : Dr. MANISH MAURYA	Sample Received ON : 02/Mar/2025 10:01AM
Refer Lab/Hosp : CGHS (BILLING)	Report Generated ON : 02/Mar/2025 01:42PM
Doctor Advice : CT UROGRAPHY, CT KUB (contrast), URINE C/S, URINE COM. EXAMINATION, PT/PC/INR, KIDNEY FUNCTION TEST - I, CBC+ESR	



Test Name	Result	Unit	Bio. Ref. Range	Method
PT/PC/INR				
PROTHROMBIN TIME	13 Second		13 Second	Clotting Assay
Prothrombin concentration	100 %		100 %	
INR (International Normalized Ratio)	1.00		1.0	

URINE EXAMINATION REPORT

Colour-U	YELLOW		Light Yellow	
Appearance (Urine)	CLEAR		Clear	
Specific Gravity	1.005		1.005 - 1.025	
pH-Urine	Neutral (7.0)		4.5 - 8.0	
PROTEIN	Absent	mg/dl	ABSENT	Dipstick
Glucose	Absent			
Ketones	Absent		Absent	
Bilirubin-U	Absent		Absent	
Blood-U	Absent		Absent	
Urobilinogen-U	0.20	EU/dL	0.2 - 1.0	
Leukocytes-U	Absent		Absent	
NITRITE	Absent		Absent	

MICROSCOPIC EXAMINATION

Pus cells / hpf	Occasional	/hpf	< 5/hpf
Epithelial Cells	Occasional	/hpf	0 - 5
RBC / hpf	Nil		< 3/hpf



[Checked By]

Print.Date/Time: 02-03-2025 16:55:12

*Patient Identity Has Not Been Verified. Not For Medicolegal

DR. NISHANT SHARMA
PATHOLOGIST

DR. SHADAB
PATHOLOGIST

DR. ADITI D AGARWAL
PATHOLOGIST

Aditi D Agarwal

Patient Name : Mr. VP PANDEY	Visit No : CHA250037511
Age/Gender : 88 Y/M	Registration ON : 02/Mar/2025 09:59AM
Lab No : 10134806	Sample Collected ON : 02/Mar/2025 10:01AM
Referred By : Dr. MANISH MAURYA	Sample Received ON : 02/Mar/2025 10:19AM
Refer Lab/Hosp : CGHS (BILLING)	Report Generated ON : 02/Mar/2025 11:26AM
Doctor Advice : CT UROGRAPHY, CT KUB (contrast), URINE C/S, URINE COM. EXAMINATION, PT/PC/INR, KIDNEY FUNCTION TEST - I, CBC+ESR	



Test Name	Result	Unit	Bio. Ref. Range	Method
CBC+ESR (COMPLETE BLOOD COUNT)				
Hb	14.1	g/dl	12 - 15	Non Cyanide
R.B.C. COUNT	4.40	mil/cmm	3.8 - 4.8	Electrical Impedence
PCV	45.2	%	36 - 45	Pulse height detection
MCV	101.8	fL	80 - 96	calculated
MCH	31.8	pg	27 - 33	Calculated
MCHC	31.2	g/dL	30 - 36	Calculated
RDW	14.5	%	11 - 15	RBC histogram derivation
RETIC	0.7 %	%	0.5 - 2.5	Microscopy
TOTAL LEUCOCYTES COUNT	5670	/cmm	4000 - 10000	Flocytometry
DIFFERENTIAL LEUCOCYTE COUNT				
NEUTROPHIL	54	%	40 - 75	Flowcytometry
LYMPHOCYTE	27	%	20-40	Flowcytometry
EOSINOPHIL	14	%	1 - 6	Flowcytometry
MONOCYTE	5	%	2 - 10	Flowcytometry
BASOPHIL	0	%	00 - 01	Flowcytometry
PLATELET COUNT	131,000	/cmm	150000 - 450000	Elect Imped..
PLATELET COUNT (MANUAL)	160,000	/cmm	150000 - 450000	Microscopy .
Mentzer Index	23			
Peripheral Blood Picture	:			

Red blood cells are macrocytic . WBCs show mild eosinophilia. Platelets are adequate. No immature cells or parasite seen.



[Checked By]



Sham

DR. NISHANT SHARMA DR. SHADAB Dr. SYED SAIF AHMAD
PATHOLOGIST PATHOLOGIST MD (MICROBIOLOGY)

Patient Name : Mr. VP PANDEY	Visit No : CHA250037511
Age/Gender : 88 Y/M	Registration ON : 02/Mar/2025 09:59AM
Lab No : 10134806	Sample Collected ON : 02/Mar/2025 10:01AM
Referred By : Dr. MANISH MAURYA	Sample Received ON : 02/Mar/2025 10:28AM
Refer Lab/Hosp : CGHS (BILLING)	Report Generated ON : 02/Mar/2025 01:21PM
Doctor Advice : CT UROGRAPHY, CT KUB (contrast), URINE C/S, URINE COM. EXAMINATION, PT/PC/INR, KIDNEY FUNCTION TEST - I, CBC+ESR	



Test Name	Result	Unit	Bio. Ref. Range	Method
KIDNEY FUNCTION TEST - I				
Sample Type : SERUM				
BLOOD UREA	49.60	mg/dl	15 - 45	Urease, UV, Serum
CREATININE	1.20	mg/dl	0.50 - 1.40	Alkaline picrate-kinetic
SODIUM Serum	136.0	MEq/L	135 - 155	ISE Direct
POTASSIUM Serum	5.8	MEq/L	3.5 - 5.5	ISE Direct

*** End Of Report ***

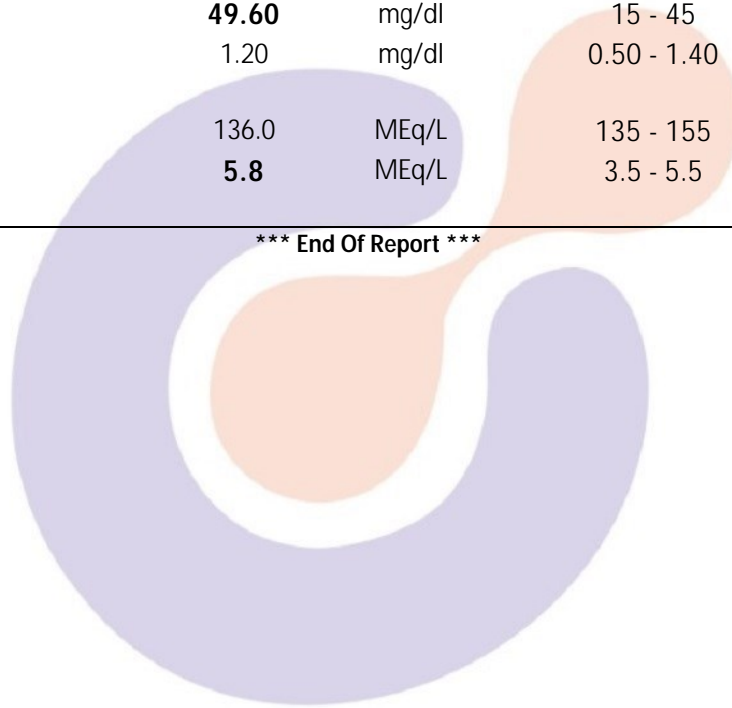

CHARAK



MC-2491

Print.Date/Time: 02-03-2025 16:55:18

*Patient Identity Has Not Been Verified. Not For Medicolegal



Sham

DR. NISHANT SHARMA PATHOLOGIST
DR. SHADAB PATHOLOGIST
Dr. SYED SAIF AHMAD MD (MICROBIOLOGY)

Patient Name : Mr.VP PANDEY Visit No : CHA250037511
Age/Gender : 88 Y/M Registration ON : 02/Mar/2025 09:59AM
Lab No : 10134806 Sample Collected ON : 02/Mar/2025 09:59AM
Referred By : Dr.MANISH MAURYA Sample Received ON :
Refer Lab/Hosp : CGHS (BILLING) Report Generated ON : 02/Mar/2025 12:14PM

CT UROGRAPHY STUDY

- **Right kidney** is at lower limits of normal size. Few bosniak type-I small cortical cysts are seen, largest measuring approx. 20 x 20mm at mid pole. No hydronephrosis is seen. No calculus is seen. Right kidney measures 78 x 39mm.
- **Left kidney** is at lower limits of normal size. Few bosniak type-I small cortical cysts are seen, largest measuring approx. 21 x 14mm at upper pole. No hydronephrosis is seen. No calculus is seen. Left kidney measures 80 x 48mm.
- Bilateral kidneys show symmetric post contrast enhancement with prompt and synchronous contrast excretion.
- **Ureters** Both ureters are not dilated. UVJ are seen normally.
- **Urinary bladder** is normal in contour with normal lumen. No calculus or mass lesion is seen. UB walls are not thickened
- Bilateral seminal vesicles are seen normally.
- **Prostate** is enlarged in size measures 46 x 44 x 42mm with volume of 44cc and shows median lobe bulge into bladder base.
- Few subcentimetric mesenteric and retroperitoneal lymphnodes are seen.
- Degenerative changes are seen in visualized part of spine.

IMPRESSION:

- BILATERAL RENAL CORTICAL CYSTS (BOSNIAK TYPE-I).
- PROSTATOMEGALY.

Clinical correlation is necessary.

[DR. JAYENDRA KR. ARYA, MD]

Transcribed by R R...



Patient Name	: Mr.VP PANDEY	Visit No	: CHA250037511
Age/Gender	: 88 Y/M	Registration ON	: 02/Mar/2025 09:59AM
Lab No	: 10134806	Sample Collected ON	: 02/Mar/2025 09:59AM
Referred By	: Dr.MANISH MAURYA	Sample Received ON	:
Refer Lab/Hosp	: CGHS (BILLING)	Report Generated ON	: 02/Mar/2025 04:20PM

*** End Of Report ***

