Patient Name : Mr. BABBA JANI Visit No : CHA250037607
Age/Gender : 74 Y/M Registration ON : 02/Mar/2025 11:35AM
Lab No : 10134902 Sample Collected ON : 02/Mar/2025 11:35AM
Referred By : Dr. MADHULIKA SINGH Sample Received ON :
Refer Lab/Hosp : CGHS (BILLING) Report Generated ON : 02/Mar/2025 12:53PM

ECG -REPORT

* RATE : 70 bpm.
* RHYTHM : Normal
* P wave : Normal
* PR interval : Normal
* QRS Axis : Left axis
Duration : Normal
Configuration : rs L2,L3, avF
* ST-T Changes : None
* QT interval :
* QTc interval : Sec.
* Other :

OPINION: LEFT ANTERIOR HEMI BLOCK
(FINDING TO BE CORRELATED CLINICALLY)



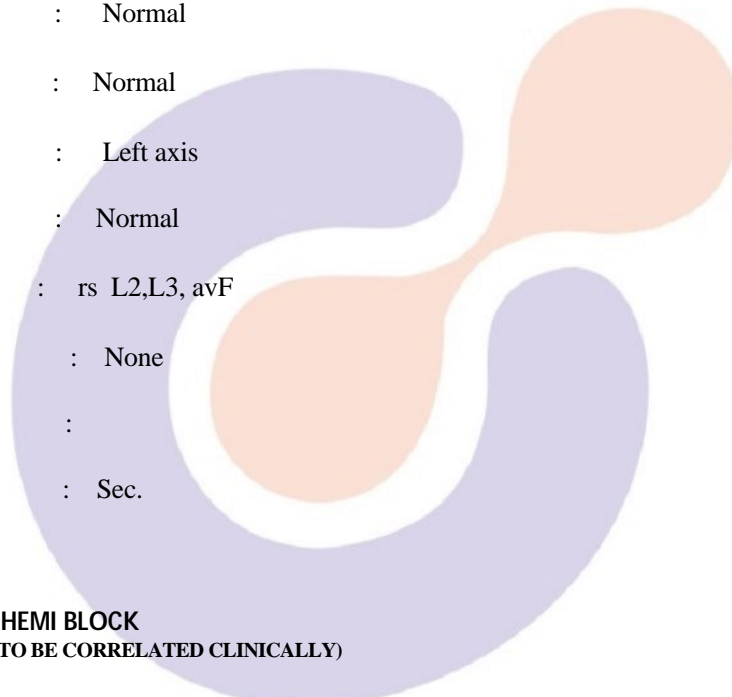

CHARAK

[DR. PANKAJ RASTOGI, MD, DM]

Transcribed By: JAVED



Patient Name	: Mr. BABBA JANI	Visit No	: CHA250037607
Age/Gender	: 74 Y/M	Registration ON	: 02/Mar/2025 11:35AM
Lab No	: 10134902	Sample Collected ON	: 02/Mar/2025 11:35AM
Referred By	: Dr. MADHULIKA SINGH	Sample Received ON	:
Refer Lab/Hosp	: CGHS (BILLING)	Report Generated ON	: 02/Mar/2025 11:58AM

2D- ECHO & COLOR DOPPLER REPORT

1. MITRAL VALVE STUDY : MVOA - Normal (perimetry) cm2 (PHT)

Anterior Mitral Leaflet:

(a) Motion: Normal (b) Thickness : Normal (c) DE : 1.5 cm.
(d) EF : 75 mm/sec (e) EPSS : 06 mm (f) Vegetation : -
(g) Calcium : -

Posterior mitral leaflet : Normal

(a). Motion : Normal (b) Calcium: - (c) Vegetation : -
Valve Score : Mobility /4 Thickness /4 SVA /4
Calcium /4 Total /16

2. AORTIC VALVE STUDY

(a) Aortic root : 3.2cms (b) Aortic Opening : 1.8cms (c) Closure: Central
(d) Calcium : - (e) Eccentricity Index : 1 (f) Vegetation : -

(g) Valve Structure : THICK

3. PULMONARY VALVE STUDY Normal

(a) EF Slope : - (b) A Wave : + (c) MSN : -

(D) Thickness : (e) Others :

4. TRICUSPID VALVE : Normal

5. SEPTAL AORTIC CONTINUITY 6. AORTIC MITRAL CONTINUITY

Left Atrium : 2.7 cms Clot : - Others :
Right Atrium : Normal Clot : - Others : -

Contd.....



Patient Name	: Mr. BABBA JANI	Visit No	: CHA250037607
Age/Gender	: 74 Y/M	Registration ON	: 02/Mar/2025 11:35AM
Lab No	: 10134902	Sample Collected ON	: 02/Mar/2025 11:35AM
Referred By	: Dr. MADHULIKA SINGH	Sample Received ON	:
Refer Lab/Hosp	: CGHS (BILLING)	Report Generated ON	: 02/Mar/2025 11:58AM

VENTRICLES

RIGHT VENTRICLE : Normal

RVD (D)
RVOT

LEFT VENTRICLE :

LVIVS (D) 1.4 cm (s) 1.9 cm

Motion : normal

LVPW (D) 1.4cm (s) 1.6 cm

Motion : Normal

LVID (D) 4.2 cm (s) 2.1 cm

Ejection Fraction : **81%**

Fractional Shortening : **50 %**

TOMOGRAPHIC VIEWS

Parasternal Long axis view :

CONCENTRIC LVH
GOOD LV CONTRACTILITY.

Short axis view

Aortic valve level :

AOV - THICK
PV - **NORMAL**
TV - NORMAL

Mitral valve level :

MV - NORMAL

Papillary Muscle Level :

NO RWMA

Apical 4 chamber View :

No LV CLOT



Patient Name	: Mr. BABBA JANI	Visit No	: CHA250037607
Age/Gender	: 74 Y/M	Registration ON	: 02/Mar/2025 11:35AM
Lab No	: 10134902	Sample Collected ON	: 02/Mar/2025 11:35AM
Referred By	: Dr. MADHULIKA SINGH	Sample Received ON	:
Refer Lab/Hosp	: CGHS (BILLING)	Report Generated ON	: 02/Mar/2025 11:58AM

PERICARDIUM

Normal

DOPPLER STUDIES

	Velocity (m/sec)	Flow pattern (/4)	Regurgitation	Gradient (mm Hg)	Valve area (cm ²)
MITRAL	e = 0.5 a = 0.9	a > e	Trivial	-	-
AORTIC	1.6	Normal	Trivial	-	-
TRICUSPID	0.4	Normal	-	-	-
PULMONARY	1.0	Normal	-	-	-

OTHER HAEMODYNAMIC DATA

COLOUR DOPPLER

TRIVIAL MR
TRIVIAL AR

CONCLUSIONS :

- CONCENTRIC LVH
- GOOD LV SYSTOLIC FUNCTION
- LVEF = 81 %
- NO RWMA
- TRIVIAL MR
- TRIVIAL AR ; THICK AOV
- NO CLOT / VEGETATION
- NO PERICARDIAL EFFUSION

OPINION – CONCENTRIC LVH

DR. PANKAJ RASTOGI, MD,DM

*** End Of Report ***

