Patient Name : Ms.ARFEEN	Visit No : CHA250037952
Age/Gender : 30 Y/F	Registration ON : 03/Mar/2025 09:55AM
<b>Lab No : 10135247</b>	Sample Collected ON : 03/Mar/2025 09:57AM
Referred By : Dr.SHAKEEL AHMAD	Sample Received ON : 03/Mar/2025 10:21AM
Refer Lab/Hosp : CHARAK NA	Report Generated ON : 03/Mar/2025 10:55AM
Doctor Advice : LFT,USG UPPER ABDOMEN	



Test Name	Result	Unit	Bio. Ref. Range	Method
<b>LIVER FUNCTION TEST</b>				
TOTAL BILIRUBIN	0.41	mg/dl	0.4 - 1.1	Diazonium Ion
CONJUGATED ( D. Bilirubin)	0.08	mg/dL	0.00-0.30	Diazotization
UNCONJUGATED ( I.D. Bilirubin)	0.33	mg/dL	0.1 - 1.0	Calculated
ALK PHOS	<b>164.50</b>	U/L	30 - 120	PNPP, AMP Buffer
SGPT	39.0	U/L	5 - 40	UV without P5P
SGOT	29.0	U/L	5 - 40	UV without P5P

\*\*\* End Of Report \*\*\*



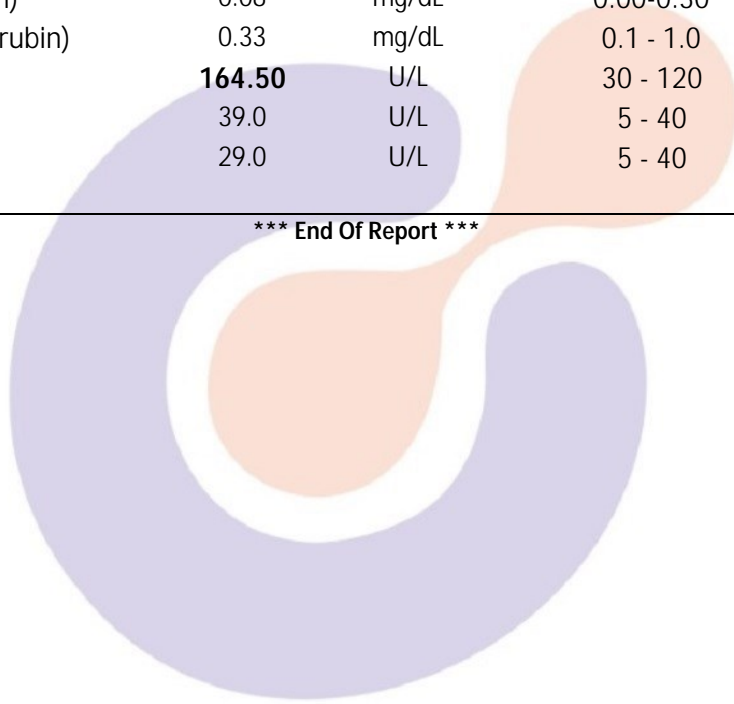

**CHARAK**



[Checked By]



*Sham*

DR. NISHANT SHARMA  
PATHOLOGIST

DR. SHADAB  
PATHOLOGIST

Dr. SYED SAIF AHMAD  
MD (MICROBIOLOGY)

---

Patient Name	: Ms.ARFEEN	Visit No	: CHA250037952
Age/Gender	: 30 Y/F	Registration ON	: 03/Mar/2025 09:55AM
<b>Lab No</b>	<b>: 10135247</b>	Sample Collected ON	: 03/Mar/2025 09:55AM
Referred By	: Dr.SHAKEEL AHMAD	Sample Received ON	:
Refer Lab/Hosp	: CHARAK NA	Report Generated ON	: 03/Mar/2025 10:56AM

---

### **ULTRASOUND STUDY OF UPPER ABDOMEN**

- **Liver** is **mildly enlarged in size measures 159 mm** and shows homogenous echotexture of liver parenchyma. No intrahepatic biliary radicle dilatation is seen. No space occupying lesion is seen. Hepatic veins and IVC are seen normally.
- **Gall bladder** is **over distended and shows a calculus of size 10 mm in neck region. Mild sludge is noted.** No mass lesion is seen. **GB wall is diffusely thickened measures 6 mm and edematous.**
- **CBD** is normal measures 4 mm at porta. No obstructive lesion is seen.
- **Portal vein** is normal measures 8 mm at porta.
- **Pancreas** is normal in size and shows homogenous echotexture of parenchyma. PD is not dilated. No parenchymal calcification is seen. No peripancreatic collection is seen.
- **Spleen** is **borderline enlarged in size measures 122 mm** and shows homogenous echotexture of parenchyma. No SOL is seen.
- No retroperitoneal adenopathy is seen.
- No ascites is seen.
- **Both kidneys** are normal in size and position. No hydronephrosis is seen. No calculus or mass lesion is seen. Cortico-medullary differentiation is well maintained. Parenchymal thickness is normal. No scarring is seen. Right kidney measures 98 x 32 mm in size. Left kidney measures 101 x 44 mm in size.

#### **IMPRESSION:**

- **MILD HEPATOMEGALY.**
- **OVER DISTENDED GB WITH CHOLELITHIASIS WITH DIFFUSELY THICKENED & EDEMATOUS GB WALL.**
- **BORDERLINE SPLENOMEGALY.**

**Clinical correlation is necessary.**

**DR. NISMA WAHEED  
MD, RADIODIAGNOSIS**

(Transcribed by Rachna)

---

\*\*\* End Of Report \*\*\*

