Patient Name : MasterMOHD ABUZAR	Visit No : CHA250037975
Age/Gender : 2 Y/M	Registration ON : 03/Mar/2025 10: 20AM
Lab No : 10135270	Sample Collected ON : 03/Mar/2025 10: 22AM
Referred By : Dr. WASEEM MIRZA	Sample Received ON : 03/Mar/2025 10: 49AM
Refer Lab/Hosp : CHARAK NA	Report Generated ON : 03/Mar/2025 12: 34PM
Doctor Advice : USG WHOLE ABDOMEN,WIDAL,CBC (WHOLE BLOOD)	



Test Name	Result	Unit	Bio. Ref. Range	Method
WIDAL				
Sample Type : SERUM				

SALMONELLA TYPHI O	1/40
SALMONELLA TYPHI H	1/40
NOTE:	Negative



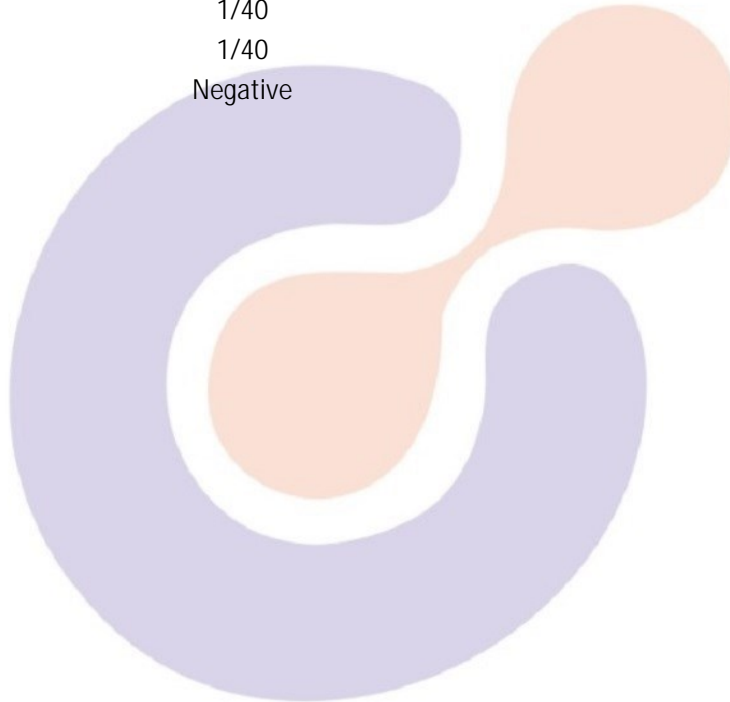

CHARAK

[Checked By]

Print.Date/Time: 03-03-2025 13:10:10

*Patient Identity Has Not Been Verified. Not For Medicolegal



Sharma

DR. NISHANT SHARMA DR. SHADAB Dr. SYED SAIF AHMAD
PATHOLOGIST PATHOLOGIST MD (MICROBIOLOGY)

Patient Name : MasterMOHD ABUZAR	Visit No : CHA250037975
Age/Gender : 2 Y/M	Registration ON : 03/Mar/2025 10:20AM
Lab No : 10135270	Sample Collected ON : 03/Mar/2025 10:22AM
Referred By : Dr. WASEEM MIRZA	Sample Received ON : 03/Mar/2025 10:50AM
Refer Lab/Hosp : CHARAK NA	Report Generated ON : 03/Mar/2025 12:07PM
Doctor Advice : USG WHOLE ABDOMEN,WIDAL,CBC (WHOLE BLOOD)	



Test Name	Result	Unit	Bio. Ref. Range	Method
CBC (COMPLETE BLOOD COUNT)				
Hb	8.6	g/dl	11 - 15	Non Cyanide
R.B.C. COUNT	4.50	mil/cmm	3.5 - 4.9	Electrical Impedence
PCV	28.8	%	30 - 40	Pulse hieght detection
MCV	64.6	fL	73 - 77	calculated
MCH	19.3	pg	23 - 25	Calculated
MCHC	29.9	g/dL	31 - 33	Calculated
RDW	18.9	%	11 - 15	RBC histogram derivation
RETIC	2.5 %	%	0.3 - 1	Microscopy
TOTAL LEUCOCYTES COUNT	19080	/cmm	6000 - 18000	Flocytrometry
DIFFERENTIAL LEUCOCYTE COUNT				
NEUTROPHIL	68	%	15 - 45	Flowcytometry
LYMPHOCYTES	23	%	45 - 75	Flowcytometry
EOSINOPHIL	2	%	1 - 6	Flowcytometry
MONOCYTE	7	%	2 - 8	Flowcytometry
BASOPHIL	0	%	00 - 01	Flowcytometry
PLATELET COUNT	308,000	/cmm	150000 - 500000	Elect Imped..
PLATELET COUNT (MANUAL)	308000	/cmm	150000 - 500000	Microscopy .
Absolute Neutrophils Count	12,974	/cmm	2000 - 7000	Calculated
Absolute Lymphocytes Count	4,388	/cmm	1000-3000	Calculated
Absolute Eosinophils Count	382	/cmm	20-500	Calculated
Absolute Monocytes Count	1,336	/cmm	200-1000	Calculated
Mentzer Index	14			
Peripheral Blood Picture	:			

Red blood cells are microcytic hypochromic, anisocytosis +. WBCs show neutrophilic leucocytosis. Platelets are adequate. No immature cells or parasite seen.

*** End Of Report ***



[Checked By]



Sham

DR. NISHANT SHARMA DR. SHADAB DR. SYED SAIF AHMAD
PATHOLOGIST PATHOLOGIST MD (MICROBIOLOGY)

Patient Name	: MasterMOHD ABUZAR	Visit No	: CHA250037975
Age/Gender	: 2 Y/M	Registration ON	: 03/Mar/2025 10:20AM
Lab No	: 10135270	Sample Collected ON	: 03/Mar/2025 10:20AM
Referred By	: Dr.WASEEM MIRZA	Sample Received ON	:
Refer Lab/Hosp	: CHARAK NA	Report Generated ON	: 03/Mar/2025 10:55AM

ULTRASOUND STUDY OF WHOLE ABDOMEN

- **Liver** is mildly enlarged in size, and shows homogenous echotexture of liver parenchyma. No intrahepatic biliary radicle dilatation is seen. No space occupying lesion is seen. Hepatic veins and IVC are seen normally.
- **Gall bladder** is normal in size and shows anechoic lumen. No calculus / mass lesion is seen. GB walls are not thickened.
- **CBD** is normal at porta. No obstructive lesion is seen.
- **Portal vein** Portal vein is normal at porta.
- **Pancreas** is normal in size and shows homogenous echotexture of parenchyma. PD is not dilated. No parenchymal calcification is seen. No peripancreatic collection is seen.
- **Spleen** is normal in size and shows homogenous echotexture of parenchyma. No SOL is seen.
- No retroperitoneal adenopathy is seen.
- No ascites is seen.
- **Both kidneys** are normal in size and position. No hydronephrosis is seen. No calculus or mass lesion is seen. Cortico-medullary differentiation is well maintained. Parenchymal thickness is normal. No scarring is seen. Right kidney measures 70 x 31 mm in size. Left kidney measures 60 x 33 mm in size.
- **Ureters** Both ureters are not dilated. UVJ are seen normally.
- **Urinary bladder** is normal in contour with anechoic lumen. No calculus or mass lesion is seen. UB walls are not thickened.

OPINION:

- **MILD HEPATOMEGALY.**

(Possibility of acid peptic disease could not be ruled out).

[DR. R.K SINGH , MD]

transcribed by: anup

*** End Of Report ***

