

Patient Name : Ms. MANNAT	Visit No : CHA250038036
Age/Gender : 23 Y/F	Registration ON : 03/Mar/2025 11:12AM
Lab No : 10135331	Sample Collected ON : 03/Mar/2025 11:13AM
Referred By : Dr. BHAWANA M SINGH	Sample Received ON : 03/Mar/2025 11:30AM
Refer Lab/Hosp : CGHS (BILLING)	Report Generated ON : 03/Mar/2025 12:35PM
Doctor Advice : 25 OH vit. D, PROLACTIN, USG PELVIS	



Test Name	Result	Unit	Bio. Ref. Range	Method
25 OH vit. D				
25 Hydroxy Vitamin D	33.59	ng/ml		ECLIA

Deficiency < 10
Insufficiency 10 - 30
Sufficiency 30 - 100
Toxicity > 100

DONE BY: ELECTROCHEMILUMINESCENCE IMMUNOASSAY (Cobas e 411, Unicel DxI600, vitros ECI)



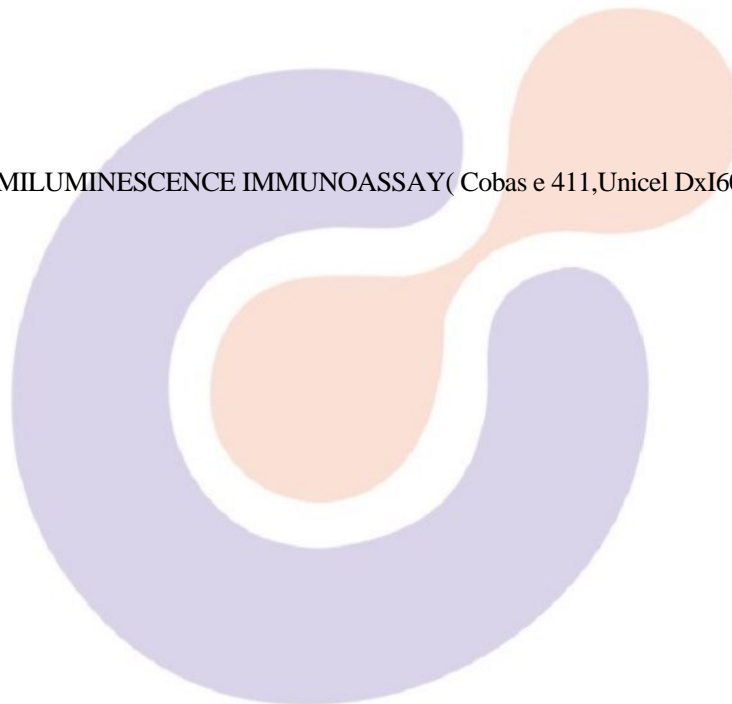

CHARAK

[Checked By]

Print.Date/Time: 03-03-2025 13:30:18

*Patient Identity Has Not Been Verified. Not For Medicolegal



Sharma

DR. NISHANT SHARMA DR. SHADAB Dr. SYED SAIF AHMAD
PATHOLOGIST PATHOLOGIST MD (MICROBIOLOGY)

Patient Name : Ms. MANNAT	Visit No : CHA250038036
Age/Gender : 23 Y/F	Registration ON : 03/Mar/2025 11:12AM
Lab No : 10135331	Sample Collected ON : 03/Mar/2025 11:13AM
Referred By : Dr. BHAWANA M SINGH	Sample Received ON : 03/Mar/2025 11:30AM
Refer Lab/Hosp : CGHS (BILLING)	Report Generated ON : 03/Mar/2025 12:35PM
Doctor Advice : 25 OH vit. D, PROLACTIN, USG PELVIS	



Test Name	Result	Unit	Bio. Ref. Range	Method
PROLACTIN				
PROLACTIN Serum	9.10	ng/ml	2.64 - 13.130	CLIA

*** End Of Report ***



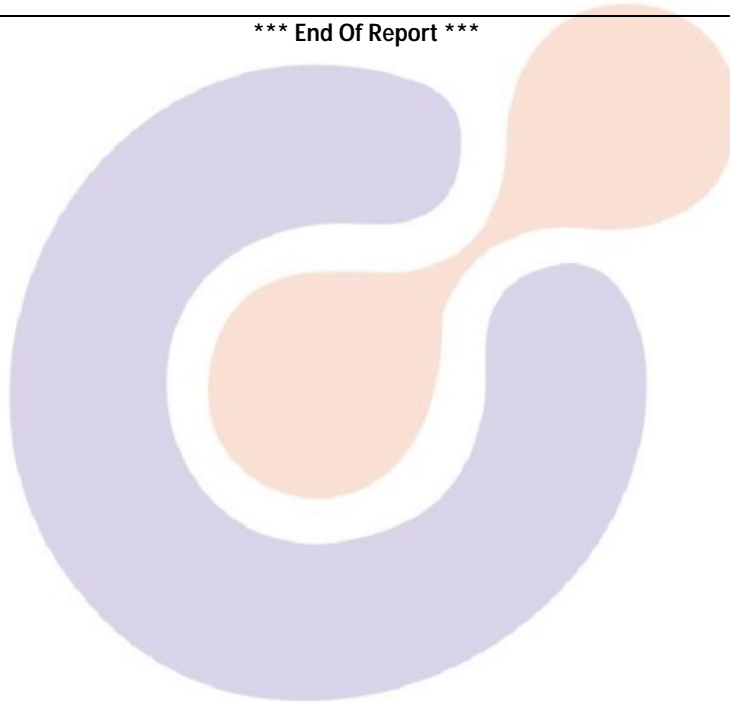

CHARAK



Sharma

Patient Name : Ms.MANNAT Visit No : CHA250038036
Age/Gender : 23 Y/F Registration ON : 03/Mar/2025 11:12AM
Lab No : 10135331 Sample Collected ON : 03/Mar/2025 11:12AM
Referred By : Dr.BHAWANA M SINGH Sample Received ON :
Refer Lab/Hosp : CGHS (BILLING) Report Generated ON : 03/Mar/2025 12:55PM

ULTRASOUND STUDY OF PELVIS

- **Urinary bladder** is normal in contour with anechoic lumen. No calculus or mass lesion is seen. UB walls are not thickened.
- **Uterus** is normal in size, measures 85 x 30 mm and shows homogenous myometrial echotexture. Endometrial thickness measures 8.2 mm. No endometrial collection is seen. No mass lesion is seen.
- **Cervix** is normal in size & echotexture.
- **Both ovaries** are normal in size and **show multiple small peripherally arranged follicles with central echogenic stroma**. Right ovary measures 21 x 15 x 28 mm vol. 5.1 cc. Left ovary measures 29 x 18 x 31 mm vol. 9.2 cc.
- No adnexal mass lesion is seen.
- No free fluid is seen in Cul-de-Sac.

IMPRESSION:

- **BILATERAL POLY CYSTIC OVARIAN DISEASE.**

ADV : HORMONAL ASSAY.

Clinical correlation is necessary.

**DR. NISMA WAHEED
MD, RADIODIAGNOSIS**

(Transcribed by Rachna)

*** End Of Report ***

