Patient Name : Mr. VIJAY KUMAR	Visit No : CHA250038160
Age/Gender : 36 Y/M	Registration ON : 03/Mar/2025 12:51PM
Lab No : 10135455	Sample Collected ON : 03/Mar/2025 12:53PM
Referred By : Dr. KGMU	Sample Received ON : 03/Mar/2025 01:03PM
Refer Lab/Hosp : CHARAK NA	Report Generated ON : 03/Mar/2025 04:59PM
Doctor Advice : USG WHOLE ABDOMEN,CHEST PA,CREATININE,UREA,NA+K+,PP,FASTING,Albumin,PROTEIN ,LFT	



Test Name	Result	Unit	Bio. Ref. Range	Method
PROTEIN				
PROTEIN Serum	8.40	mg/dl	6.8 - 8.5	
SERUM ALBUMIN				
ALBUMIN	3.0	gm/dl	3.20 - 5.50	Bromcresol Green (BCG)



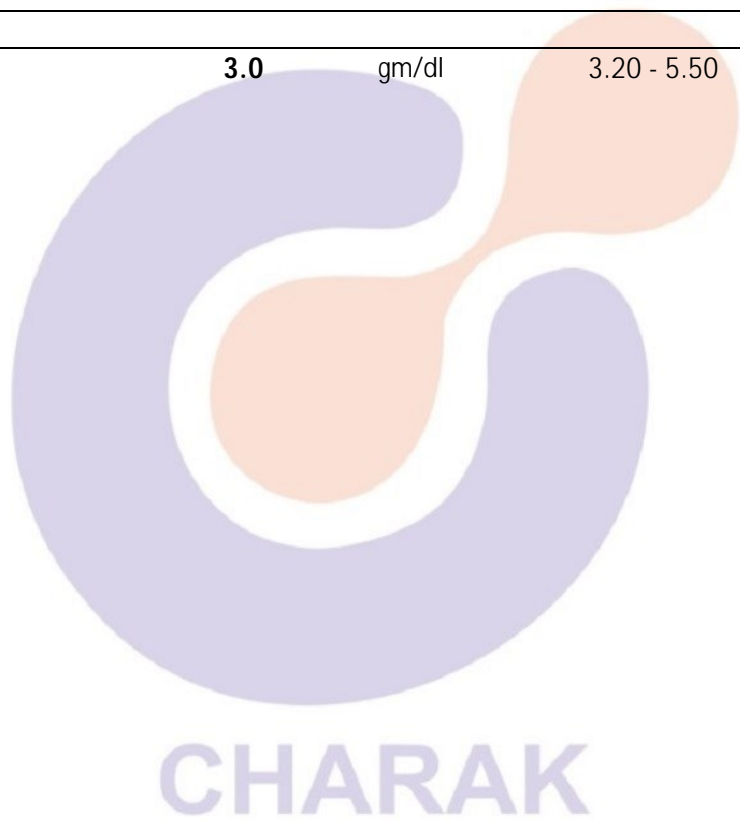

CHARAK

[Checked By]

Print.Date/Time: 03-03-2025 17:35:08

*Patient Identity Has Not Been Verified. Not For Medicolegal



DR. NISHANT SHARMA
PATHOLOGIST

DR. SHADAB
PATHOLOGIST

Aditi D Agarwal
DR. ADITI D AGARWAL
PATHOLOGIST

Patient Name : Mr. VIJAY KUMAR Visit No : CHA250038160
Age/Gender : 36 Y/M Registration ON : 03/Mar/2025 12:51PM
Lab No : 10135455 Sample Collected ON : 03/Mar/2025 12:53PM
Referred By : Dr. KGMU Sample Received ON : 03/Mar/2025 01:03PM
Refer Lab/Hosp : CHARAK NA Report Generated ON : 03/Mar/2025 04:59PM
Doctor Advice : USG WHOLE ABDOMEN,CHEST PA,CREATININE,UREA,NA+K+,PP,FASTING,Albumin,PROTEIN ,LFT



Test Name	Result	Unit	Bio. Ref. Range	Method
FASTING				
Blood Sugar Fasting	169.5	mg/dl	70 - 110	Hexokinase
PP				
Blood Sugar PP	244.4	mg/dl	up to - 170	Hexokinase
NA+K+				
SODIUM Serum	136.0	MEq/L	135 - 155	ISE Direct
POTASSIUM Serum	4.3	MEq/L	3.5 - 5.5	ISE Direct
BLOOD UREA				
BLOOD UREA	16.50	mg/dl	15 - 45	Urease, UV, Serum
SERUM CREATININE				
CREATININE	0.60	mg/dl	0.50 - 1.40	Alkaline picrate-kinetic
LIVER FUNCTION TEST				
TOTAL BILIRUBIN	1.63	mg/dl	0.4 - 1.1	Diazonium Ion
CONJUGATED (D. Bilirubin)	0.62	mg/dL	0.00-0.30	Diazotization
UNCONJUGATED (I.D. Bilirubin)	1.01	mg/dL	0.1 - 1.0	Calculated
ALK PHOS	187.60	U/L	30 - 120	PNPP, AMP Buffer
SGPT	19.0	U/L	5 - 40	UV without P5P
SGOT	37.0	U/L	5 - 40	UV without P5P

*** End Of Report ***



[Checked By]



DR. NISHANT SHARMA
PATHOLOGIST

DR. SHADAB
PATHOLOGIST

Signature
DR. ADITI D AGARWAL
PATHOLOGIST

Patient Name	: Mr.VIJAY KUMAR	Visit No	: CHA250038160
Age/Gender	: 36 Y/M	Registration ON	: 03/Mar/2025 12:51PM
Lab No	: 10135455	Sample Collected ON	: 03/Mar/2025 12:51PM
Referred By	: Dr.KGMU	Sample Received ON	:
Refer Lab/Hosp	: CHARAK NA	Report Generated ON	: 03/Mar/2025 01:54PM

ULTRASOUND STUDY OF WHOLE ABDOMEN

- **Liver** is mildly enlarged in size (~167mm) and shows homogenous echotexture of liver parenchyma. No intrahepatic biliary radicle dilatation is seen. No space occupying lesion is seen. Hepatic veins and IVC are seen normally.
- **Gall bladder** is normal in size and shows anechoic lumen. No calculus / mass lesion is seen. GB walls are not thickened.
- **CBD** is normal at porta. No obstructive lesion is seen.
- **Portal vein** Portal vein is dilated measuring approx 11.3mm at porta.
- **Pancreas** is normal in size and shows homogenous echotexture of parenchyma. PD is not dilated. No parenchymal calcification is seen. No peripancreatic collection is seen.
- **Spleen** is moderately enlarged in size (~151mm) and shows homogenous echotexture of parenchyma. No SOL is seen.
- No retroperitoneal adenopathy is seen.
- **Minimal ascites is seen.**
- **Both kidneys** are normal in size and position. No hydronephrosis is seen. **Bilateral renal parenchymal echogenicity is increased with attenuated cortico-medullary differentiation.** No calculus or mass lesion is seen. No scarring is seen. Right kidney measures 98 x 53 mm in size. Left kidney measures 111 x 58 mm in size.
- **Ureters** Both ureters are not dilated. UVJ are seen normally.
- **Urinary bladder** is normal in contour with anechoic lumen. No calculus or mass lesion is seen. UB walls are not thickened.
- Bilateral seminal vesicles are seen normally.
- **Prostate** is normal in size, measures 34 x 32 x 19 mm with weight of 11gms and shows homogenous echotexture of parenchyma. No mass lesion is seen.

OPINION:

- **MILD HEPATOMEGALY WITH MODERATE SPLENOMEGALY WITH MINIMAL ASCITES WITH DILATED PORTAL VEIN - LIVER PARENCHYMAL DISEASE WITH PORTAL HYPERTENSION (ADV: LFT & FIBRO SCAN).**
- **BILATERAL MEDICAL RENAL DISEASE (ADV: RFT CORRELATION).**

Clinical correlation is necessary.

([DR. R. K. SINGH, MD])

Transcribed by Gausiya



Patient Name	: Mr.VIJAY KUMAR	Visit No	: CHA250038160
Age/Gender	: 36 Y/M	Registration ON	: 03/Mar/2025 12:51PM
Lab No	: 10135455	Sample Collected ON	: 03/Mar/2025 12:51PM
Referred By	: Dr.KGMU	Sample Received ON	:
Refer Lab/Hosp	: CHARAK NA	Report Generated ON	: 03/Mar/2025 02:54PM

SKIAGRAM CHEST PA VIEW

- Heterogenous radio opacities are seen in right lung and left mid zones with few fibrotic opacities .
- Cardiac shadow is within normal limits.
- Both CP angles are clear.
- Soft tissue and bony cage are seen normally.
- Both domes of diaphragm are sharply outlined.

OPINION:

- **F.U.C KOCH'S CHEST.**

To be correlated with previous records.

[DR. RAJESH KUMAR SHARMA, MD]

TRANSCRIBED BY: ANUP

*** End Of Report ***

