

Patient Name	: Mr.RAVI DAS RAHI	Visit No	: CHA250038242
Age/Gender	: 72 Y/M	Registration ON	: 03/Mar/2025 01: 50PM
Lab No	: 10135537	Sample Collected ON	: 03/Mar/2025 01: 52PM
Referred By	: Dr.SOBH NATH	Sample Received ON	: 03/Mar/2025 02: 18PM
Refer Lab/Hosp	: CHARAK NA	Report Generated ON	: 03/Mar/2025 03: 03PM
Doctor Advice	: CT HEAD,DIGITAL 1,ESR,CBC (WHOLE BLOOD)		



Test Name	Result	Unit	Bio. Ref. Range	Method
ESR				
Erythrocyte Sedimentation Rate ESR	80.00		0 - 20	Westergreen

Note:

1. Test conducted on EDTA whole blood at 37°C.
2. ESR readings are auto- corrected with respect to Hematocrit (PCV) values.
3. It indicates presence and intensity of an inflammatory process. It is a prognostic test and used to monitor the course or response to treatment of diseases like tuberculosis, acute rheumatic fever. It is also increased in multiple myeloma, hypothyroidism.



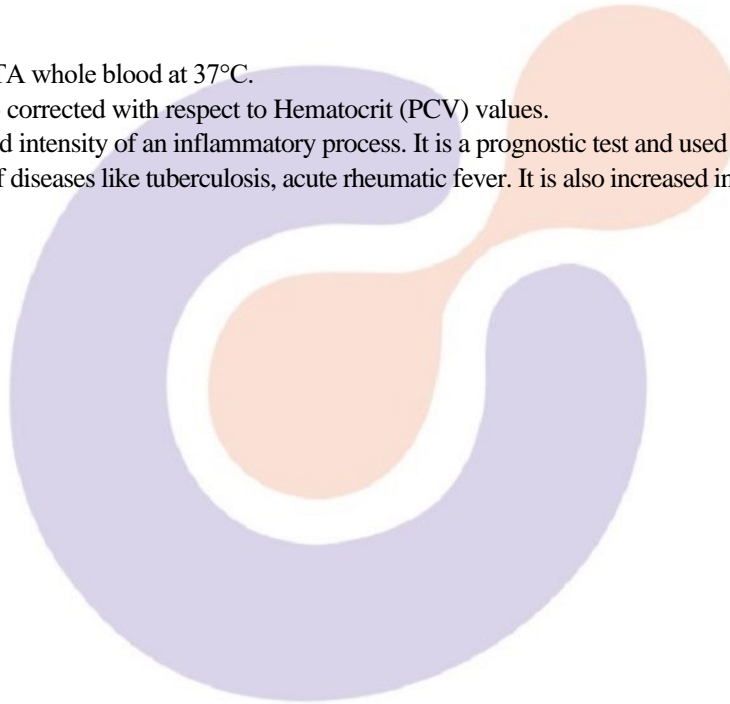

CHARAK

[Checked By]

Print.Date/Time: 03-03-2025 16:25:19

*Patient Identity Has Not Been Verified. Not For Medicolegal



DR. NISHANT SHARMA DR. SHADAB Dr. SYED SAIF AHMAD
PATHOLOGIST PATHOLOGIST MD (MICROBIOLOGY)

Patient Name : Mr.RAVI DAS RAHI	Visit No : CHA250038242
Age/Gender : 72 Y/M	Registration ON : 03/Mar/2025 01: 50PM
Lab No : 10135537	Sample Collected ON : 03/Mar/2025 01: 52PM
Referred By : Dr.SOBH NATH	Sample Received ON : 03/Mar/2025 02: 18PM
Refer Lab/Hosp : CHARAK NA	Report Generated ON : 03/Mar/2025 03: 19PM
Doctor Advice : CT HEAD,DIGITAL 1,ESR,CBC (WHOLE BLOOD)	



Test Name	Result	Unit	Bio. Ref. Range	Method
CBC (COMPLETE BLOOD COUNT)				
Hb	9.5	g/dl	12 - 15	Non Cyanide
R.B.C. COUNT	3.20	mil/cmm	3.8 - 4.8	Electrical Impedence
PCV	29.5	%	36 - 45	Pulse hieght detection
MCV	90.8	fL	80 - 96	calculated
MCH	29.2	pg	27 - 33	Calculated
MCHC	32.2	g/dL	30 - 36	Calculated
RDW	13.6	%	11 - 15	RBC histogram derivation
RETIC	0.9 %	%	0.5 - 2.5	Microscopy
TOTAL LEUCOCYTES COUNT	10490	/cmm	4000 - 10000	Flocytometry
DIFFERENTIAL LEUCOCYTE COUNT				
NEUTROPHIL	75	%	40 - 75	Flowcytometry
LYMPHOCYTES	20	%	25 - 45	Flowcytometry
EOSINOPHIL	2	%	1 - 6	Flowcytometry
MONOCYTE	3	%	2 - 10	Flowcytometry
BASOPHIL	0	%	00 - 01	Flowcytometry
PLATELET COUNT	340,000	/cmm	150000 - 450000	Elect Imped..
PLATELET COUNT (MANUAL)	340000	/cmm	150000 - 450000	Microscopy .
Absolute Neutrophils Count	7,868	/cmm	2000 - 7000	Calculated
Absolute Lymphocytes Count	2,098	/cmm	1000-3000	Calculated
Absolute Eosinophils Count	210	/cmm	20-500	Calculated
Absolute Monocytes Count	315	/cmm	200-1000	Calculated
Mentzer Index	28			
Peripheral Blood Picture	:			

Red blood cells show cytopenia with normocytic normochromic. Platelets are adequate. No parasite seen.

*** End Of Report ***



[Checked By]



DR. NISHANT SHARMA
PATHOLOGIST

DR. SHADAB
PATHOLOGIST

Aditi D Agarwal
DR. ADITI D AGARWAL
PATHOLOGIST

Patient Name	: Mr.RAVI DAS RAHI	Visit No	: CHA250038242
Age/Gender	: 72 Y/M	Registration ON	: 03/Mar/2025 01:50PM
Lab No	: 10135537	Sample Collected ON	: 03/Mar/2025 01:50PM
Referred By	: Dr.SOBH NATH	Sample Received ON	:
Refer Lab/Hosp	: CHARAK NA	Report Generated ON	: 03/Mar/2025 02:49PM

SKIAGRAM CHEST PA VIEW

- Both lung fields are clear.
- Bilateral hilar shadows are normal.
- Heart is shifted midline .
- Both CP angles are clear.
- Soft tissue and bony cage are seen normally.
- Both domes of diaphragm are sharply defined.

IMPRESSION:

- **DEXTROCARDIA.**

Clinical correlation is necessary.

[DR. RAJESH KUMAR SHARMA, MD]

transcribed by: anup



Patient Name	: Mr.RAVI DAS RAHI	Visit No	: CHA250038242
Age/Gender	: 72 Y/M	Registration ON	: 03/Mar/2025 01:50PM
Lab No	: 10135537	Sample Collected ON	: 03/Mar/2025 01:50PM
Referred By	: Dr.SOBH NATH	Sample Received ON	:
Refer Lab/Hosp	: CHARAK NA	Report Generated ON	: 03/Mar/2025 03:50PM

CT STUDY OF HEAD

Infratentorial

- Cerebellopontine angle and prepontine cisterns are seen normally.
- Fourth ventricle is normal in size and midline in location.
- Cerebellar parenchyma and brain stem appears to be normal.

Supratentorial

- Cortical sulci are prominent.
- Tiny hypodense areas are seen in left parietal region. No evidence of fresh bleed is seen .
- Third and both lateral ventricles are prominent .Paraventricular white matter hypodensities are seen .
- Basal cisterns are clear.
- No midline shift is seen.

IMPRESSION:

LACUNAR INFARCT IN LEFT FROTNAL REGION .
DIFFUSE CEREBRAL ATROPHY WITH WHITE MATTER ISCHEMIC CHANGES.

Clinical correlation is necessary.

[DR. RAJESH KUMAR SHARMA, MD]

Transcribed by Gausiya

*** End Of Report ***

