|                                       |  |
|---------------------------------------|--|
| Patient Name : Mr. MATANGI MISHRA     | Visit No : CHA250038695                    |
| Age/Gender : 32 Y O M O D /M          | Registration ON : 04/Mar/2025 09: 24AM     |
| Lab No : 10135990                     | Sample Collected ON : 04/Mar/2025 09: 26AM |
| Referred By : Dr.RP SHARMA            | Sample Received ON : 04/Mar/2025 09: 30AM  |
| Refer Lab/Hosp : CHARAK NA            | Report Generated ON : 04/Mar/2025 10: 17AM |
| Doctor Advice : LFT,USG WHOLE ABDOMEN |  |



| Test Name                      | Result      | Unit  | Bio. Ref. Range | Method           |
|--------------------------------|-------------|-------|-----------------|------------------|
| <b>LIVER FUNCTION TEST</b>     |             |       |                 |                  |
| TOTAL BILIRUBIN                | 0.82        | mg/dl | 0.4 - 1.1       | Diazonium Ion    |
| CONJUGATED ( D. Bilirubin)     | 0.18        | mg/dL | 0.00-0.30       | Diazotization    |
| UNCONJUGATED ( I.D. Bilirubin) | 0.64        | mg/dL | 0.1 - 1.0       | Calculated       |
| ALK PHOS                       | 110.80      | U/L   | 30 - 120        | PNPP, AMP Buffer |
| SGPT                           | <b>56.0</b> | U/L   | 5 - 40          | UV without P5P   |
| SGOT                           | 37.0        | U/L   | 5 - 40          | UV without P5P   |

\*\*\* End Of Report \*\*\*



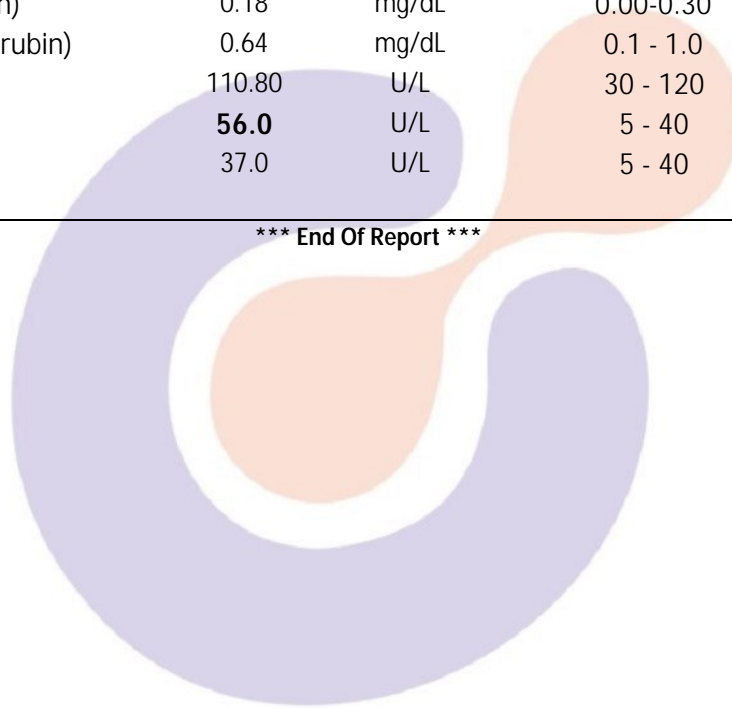

**CHARAK**



[Checked By]



*Sharma*

DR. NISHANT SHARMA DR. SHADAB Dr. SYED SAIF AHMAD  
PATHOLOGIST PATHOLOGIST MD (MICROBIOLOGY)

|                |                      |                     |                        |
|----------------|----------------------|---------------------|------------------------|
| Patient Name   | : Mr. MATANGI MISHRA | Visit No            | : CHA250038695         |
| Age/Gender     | : 32 Y O M O D /M    | Registration ON     | : 04/Mar/2025 09: 24AM |
| <b>Lab No</b>  | <b>: 10135990</b>    | Sample Collected ON | : 04/Mar/2025 09: 24AM |
| Referred By    | : Dr.RP SHARMA       | Sample Received ON  | :                      |
| Refer Lab/Hosp | : CHARAK NA          | Report Generated ON | : 04/Mar/2025 11: 24AM |

### **ULTRASOUND STUDY OF WHOLE ABDOMEN**

- **Liver** is normal in size measures 130 mm and **shows increased echotexture of liver parenchyma**. No intrahepatic biliary radicle dilatation is seen. No space occupying lesion is seen. Hepatic veins and IVC are seen normally.
- **Gall bladder** is normal in size and shows anechoic lumen. No calculus / mass lesion is seen. GB walls are not thickened.
- **CBD** is normal at porta. No obstructive lesion is seen.
- **Portal vein** Portal vein is normal at porta.
- **Pancreas** is normal in size and shows homogenous echotexture of parenchyma. PD is not dilated. No parenchymal calcification is seen. No peripancreatic collection is seen.
- **Spleen** is normal in size and shows homogenous echotexture of parenchyma. No SOL is seen.
- No retroperitoneal adenopathy is seen.
- No ascites is seen.
- **Both kidneys** are normal in size and position. No hydronephrosis is seen. No calculus or mass lesion is seen. Cortico-medullary differentiation is well maintained. Parenchymal thickness is normal. No scarring is seen. Right kidney measures 101 x 38 mm in size. Left kidney measures 101 x 48 mm in size.
- **Ureters** Both ureters are not dilated. UVJ are seen normally.
- **Urinary bladder** is normal in contour with anechoic lumen. No calculus or mass lesion is seen. UB walls are not thickened.
- Bilateral seminal vesicles are seen normally.
- **Prostate** is normal in size measures 32 x 24 x 28 mm with weight of 12 gms and shows homogenous echotexture of parenchyma. No mass lesion is seen.
- **Pre void urine volume approx. 475 cc.**
- **Post void residual urine volume is nil.**

#### **OPINION:**

- **FATTY INFILTRATION OF LIVER GRADE I.**

**Clinical correlation is necessary.**

**DR. NISMA WAHEED  
MD, RADIODIAGNOSIS**

(Transcribed by Rachna)

\*\*\* End Of Report \*\*\*

