Patient Name : Ms.MANTASHA	Visit No : CHA250038717
Age/Gender : 27 Y/F	Registration ON : 04/Mar/2025 09:45AM
Lab No : 10136012	Sample Collected ON : 04/Mar/2025 09:48AM
Referred By : Dr.ALAUDDIN	Sample Received ON : 04/Mar/2025 10:01AM
Refer Lab/Hosp : CHARAK NA	Report Generated ON : 04/Mar/2025 11:12AM
Doctor Advice : LFT,WIDAL,CBC (WHOLE BLOOD),CHEST PA	



Test Name	Result	Unit	Bio. Ref. Range	Method
WIDAL				
Sample Type : Serum				

SALMONELLA TYPHI O 1/80
SALMONELLA TYPHI H 1/80
NOTE: **POSITIVE**



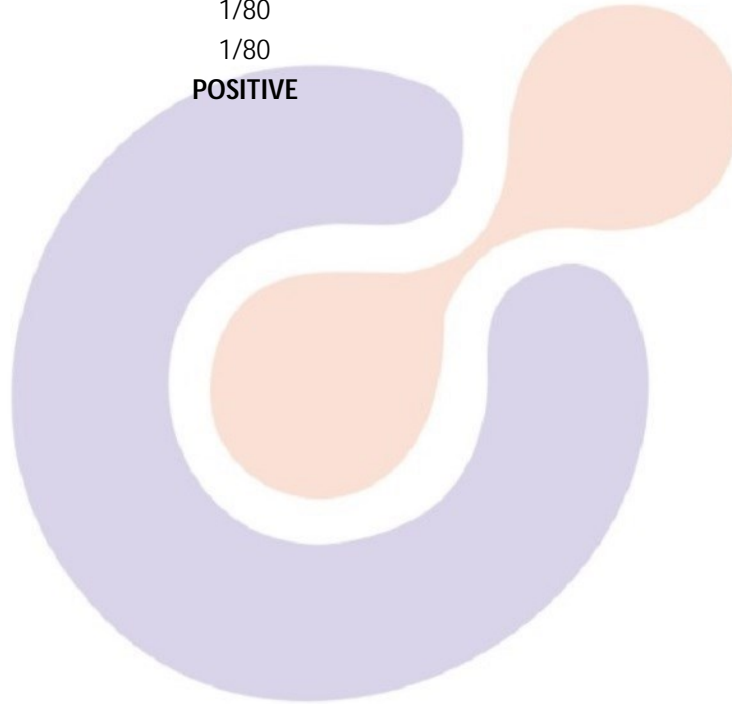

CHARAK

[Checked By]

Print.Date/Time: 04-03-2025 13:35:23

*Patient Identity Has Not Been Verified. Not For Medicolegal



Sharma

DR. NISHANT SHARMA DR. SHADAB Dr. SYED SAIF AHMAD
PATHOLOGIST PATHOLOGIST MD (MICROBIOLOGY)

Patient Name : Ms.MANTASHA	Visit No : CHA250038717
Age/Gender : 27 Y/F	Registration ON : 04/Mar/2025 09:45AM
Lab No : 10136012	Sample Collected ON : 04/Mar/2025 09:48AM
Referred By : Dr.ALAUDDIN	Sample Received ON : 04/Mar/2025 09:53AM
Refer Lab/Hosp : CHARAK NA	Report Generated ON : 04/Mar/2025 11:05AM
Doctor Advice : LFT,WIDAL,CBC (WHOLE BLOOD),CHEST PA	



Test Name	Result	Unit	Bio. Ref. Range	Method
CBC (COMPLETE BLOOD COUNT)				
Hb	13.3	g/dl	12 - 15	Non Cyanide
R.B.C. COUNT	4.80	mil/cmm	3.8 - 4.8	Electrical Impedence
PCV	42.6	%	36 - 45	Pulse hieght detection
MCV	89.5	fL	80 - 96	calculated
MCH	27.9	pg	27 - 33	Calculated
MCHC	31.2	g/dL	30 - 36	Calculated
RDW	14.2	%	11 - 15	RBC histogram derivation
RETIC	0.9 %	%	0.5 - 2.5	Microscopy
TOTAL LEUCOCYTES COUNT	5250	/cmm	4000 - 10000	Flocytometry
DIFFERENTIAL LEUCOCYTE COUNT				
NEUTROPHIL	47	%	40 - 75	Flowcytometry
LYMPHOCYTES	47	%	25 - 45	Flowcytometry
EOSINOPHIL	0	%	1 - 6	Flowcytometry
MONOCYTE	6	%	2 - 10	Flowcytometry
BASOPHIL	0	%	00 - 01	Flowcytometry
PLATELET COUNT	166,000	/cmm	150000 - 450000	Elect Imped..
PLATELET COUNT (MANUAL)	166000	/cmm	150000 - 450000	Microscopy .
Absolute Neutrophils Count	2,468	/cmm	2000 - 7000	Calculated
Absolute Lymphocytes Count	2,468	/cmm	1000-3000	Calculated
Absolute Monocytes Count	315	/cmm	200-1000	Calculated
Mentzer Index	19			
Peripheral Blood Picture	:			

Red blood cells are normocytic normochromic. Platelets are adequate. No immature cells or parasite seen.



[Checked By]



Sham

DR. NISHANT SHARMA PATHOLOGIST DR. SHADAB PATHOLOGIST Dr. SYED SAIF AHMAD MD (MICROBIOLOGY)

Patient Name : Ms.MANTASHA	Visit No : CHA250038717
Age/Gender : 27 Y/F	Registration ON : 04/Mar/2025 09:45AM
Lab No : 10136012	Sample Collected ON : 04/Mar/2025 09:48AM
Referred By : Dr.ALAUDDIN	Sample Received ON : 04/Mar/2025 10:01AM
Refer Lab/Hosp : CHARAK NA	Report Generated ON : 04/Mar/2025 11:24AM
Doctor Advice : LFT,WIDAL,CBC (WHOLE BLOOD),CHEST PA	



Test Name	Result	Unit	Bio. Ref. Range	Method
LIVER FUNCTION TEST				
TOTAL BILIRUBIN	0.50	mg/dl	0.4 - 1.1	Diazonium Ion
CONJUGATED (D. Bilirubin)	0.10	mg/dL	0.00-0.30	Diazotization
UNCONJUGATED (I.D. Bilirubin)	0.40	mg/dL	0.1 - 1.0	Calculated
ALK PHOS	117.70	U/L	30 - 120	PNPP, AMP Buffer
SGPT	155.0	U/L	5 - 40	UV without P5P
SGOT	131.0	U/L	5 - 40	UV without P5P

*** End Of Report ***



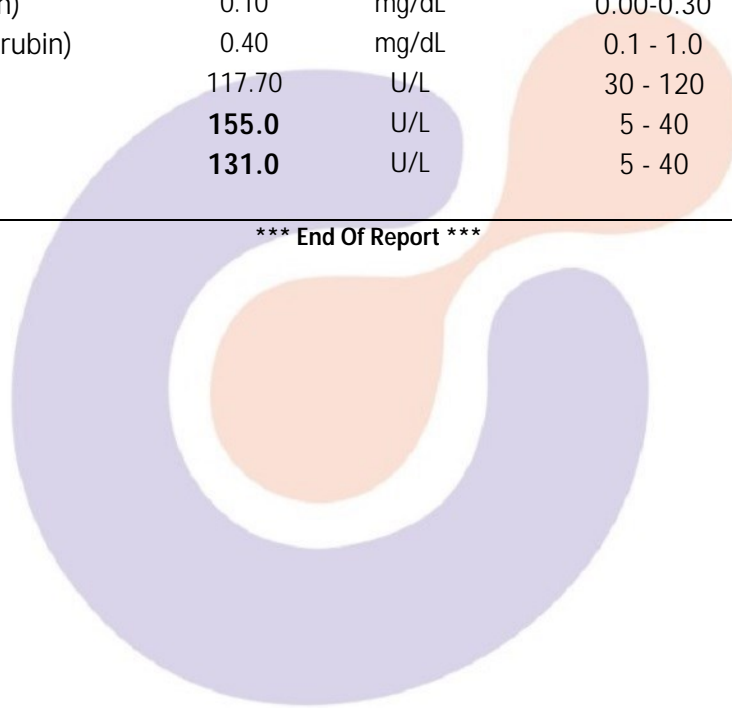

CHARAK



MC-2491

Print.Date/Time: 04-03-2025 13:35:30

*Patient Identity Has Not Been Verified. Not For Medicolegal



Sharma

DR. NISHANT SHARMA
PATHOLOGIST

DR. SHADAB
PATHOLOGIST

Dr. SYED SAIF AHMAD
MD (MICROBIOLOGY)

Patient Name	: Ms.MANTASHA	Visit No	: CHA250038717
Age/Gender	: 27 Y/F	Registration ON	: 04/Mar/2025 09:45AM
Lab No	: 10136012	Sample Collected ON	: 04/Mar/2025 09:45AM
Referred By	: Dr.ALAUDDIN	Sample Received ON	:
Refer Lab/Hosp	: CHARAK NA	Report Generated ON	: 04/Mar/2025 12:59PM

SKIAGRAM CHEST PA VIEW

- Both lung fields are clear.
- Bilateral hilar shadows are normal.
- Cardiac shadow is within normal limits.
- Both CP angles are clear.
- Multiple vertebral anomalies are seen in upper dorsal vertebrae and ribs.
- Both domes of diaphragm are sharply defined.

IMPRESSION:

- **NO ACTIVE LUNG PARENCHYMAL LESION IS DISCERNIBLE.**

Clinical correlation is necessary.

[DR. RAJESH KUMAR SHARMA, MD]

transcribed by: anup

*** End Of Report ***

