

Patient Name : Mr.KALIDEEN	Visit No : CHA250038820
Age/Gender : 60 Y/M	Registration ON : 04/Mar/2025 11:15AM
Lab No : 10136115	Sample Collected ON : 04/Mar/2025 11:17AM
Referred By : Dr.ANAS WASEEM	Sample Received ON : 04/Mar/2025 11:27AM
Refer Lab/Hosp : CHARAK NA	Report Generated ON : 04/Mar/2025 12:33PM
Doctor Advice : LFT,CBC (WHOLE BLOOD),PPD,SPUTAM FOR AFB,CT THORAX	



Test Name	Result	Unit	Bio. Ref. Range	Method
SPUTAM FOR AFB				
SPUTUM FOR AFB	Negative		NEGATIVE	



[Checked By]



Print.Date/Time: 04-03-2025 14:10:14

*Patient Identity Has Not Been Verified. Not For Medicolegal

DR. NISHANT SHARMA
PATHOLOGIST

DR. SHADAB
PATHOLOGIST

Aditi D Agarwal
DR. ADITI D AGARWAL
PATHOLOGIST

Patient Name : Mr.KALIDEEN	Visit No : CHA250038820
Age/Gender : 60 Y/M	Registration ON : 04/Mar/2025 11:15AM
Lab No : 10136115	Sample Collected ON : 04/Mar/2025 11:17AM
Referred By : Dr.ANAS WASEEM	Sample Received ON : 04/Mar/2025 11:27AM
Refer Lab/Hosp : CHARAK NA	Report Generated ON : 04/Mar/2025 12:32PM
Doctor Advice : LFT,CBC (WHOLE BLOOD),PPD,SPUTAM FOR AFB,CT THORAX	



Test Name	Result	Unit	Bio. Ref. Range	Method
CBC (COMPLETE BLOOD COUNT)				
Hb	14.2	g/dl	12 - 15	Non Cyanide
R.B.C. COUNT	4.40	mil/cmm	3.8 - 4.8	Electrical Impedence
PCV	44.9	%	36 - 45	Pulse hieght detection
MCV	101.6	fL	80 - 96	calculated
MCH	32.1	pg	27 - 33	Calculated
MCHC	31.6	g/dL	30 - 36	Calculated
RDW	15.1	%	11 - 15	RBC histogram derivation
RETIC	0.6 %	%	0.5 - 2.5	Microscopy
TOTAL LEUCOCYTES COUNT	7230	/cmm	4000 - 10000	Flocytrometry
DIFFERENTIAL LEUCOCYTE COUNT				
NEUTROPHIL	64	%	40 - 75	Flowcytometry
LYMPHOCYTES	29	%	25 - 45	Flowcytometry
EOSINOPHIL	4	%	1 - 6	Flowcytometry
MONOCYTE	3	%	2 - 10	Flowcytometry
BASOPHIL	0	%	00 - 01	Flowcytometry
PLATELET COUNT	85,000	/cmm	150000 - 450000	Elect Imped..
PLATELET COUNT (MANUAL)	100000	/cmm	150000 - 450000	Microscopy .
Absolute Neutrophils Count	4,627	/cmm	2000 - 7000	Calculated
Absolute Lymphocytes Count	2,097	/cmm	1000-3000	Calculated
Absolute Eosinophils Count	289	/cmm	20-500	Calculated
Absolute Monocytes Count	217	/cmm	200-1000	Calculated
Mentzer Index	23			
Peripheral Blood Picture	:			

Red blood cells are macrocytes with anisocytosis+. Platelets are reduced. No immature cells or parasite seen.



[Checked By]



Sham

DR. NISHANT SHARMA DR. SHADAB Dr. SYED SAIF AHMAD
PATHOLOGIST PATHOLOGIST MD (MICROBIOLOGY)

Patient Name : Mr. KALIDEEN	Visit No : CHA250038820
Age/Gender : 60 Y/M	Registration ON : 04/Mar/2025 11:15AM
Lab No : 10136115	Sample Collected ON : 04/Mar/2025 11:17AM
Referred By : Dr. ANAS WASEEM	Sample Received ON : 04/Mar/2025 11:29AM
Refer Lab/Hosp : CHARAK NA	Report Generated ON : 04/Mar/2025 12:32PM
Doctor Advice : LFT,CBC (WHOLE BLOOD),PPD,SPUTAM FOR AFB,CT THORAX	



Test Name	Result	Unit	Bio. Ref. Range	Method
LIVER FUNCTION TEST				
TOTAL BILIRUBIN	0.87	mg/dl	0.4 - 1.1	Diazonium Ion
CONJUGATED (D. Bilirubin)	0.16	mg/dL	0.00-0.30	Diazotization
UNCONJUGATED (I.D. Bilirubin)	0.71	mg/dL	0.1 - 1.0	Calculated
ALK PHOS	81.60	U/L	30 - 120	PNPP, AMP Buffer
SGPT	23.0	U/L	5 - 40	UV without P5P
SGOT	24.0	U/L	5 - 40	UV without P5P

*** End Of Report ***



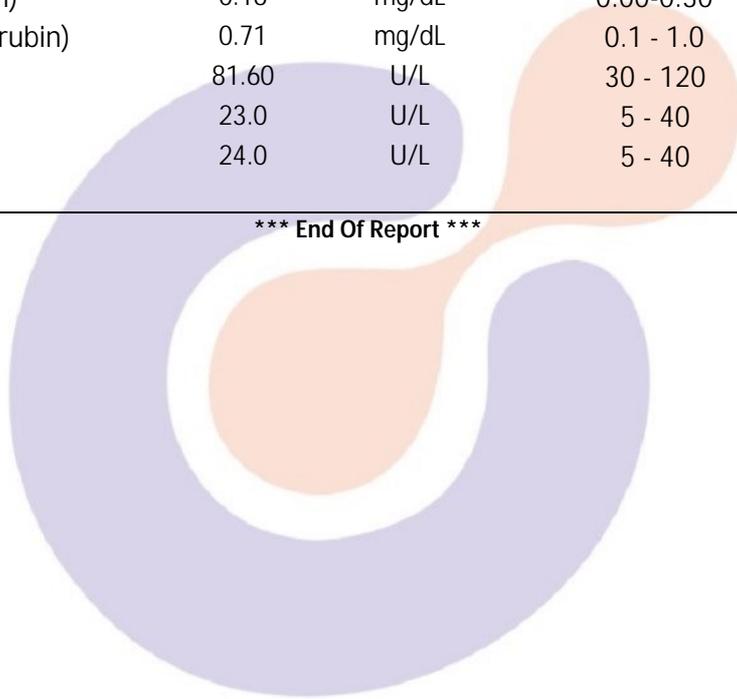

CHARAK



Sham

Patient Name	: Mr.KALIDEEN	Visit No	: CHA250038820
Age/Gender	: 60 Y/M	Registration ON	: 04/Mar/2025 11:15AM
Lab No	: 10136115	Sample Collected ON	: 04/Mar/2025 11:15AM
Referred By	: Dr.ANAS WASEEM	Sample Received ON	:
Refer Lab/Hosp	: CHARAK NA	Report Generated ON	: 04/Mar/2025 01:37PM

CT THORAX**CECT STUDY OF THORAX**

- Bilateral apical pleural thickening is seen with patchy areas of fibro-atelectatic changes and calcified nodules in bilateral lungs. Few tiny solid centrilobular nodular opacities are also seen in bilateral (R>L) lower lobes giving tree in bud appearance at places and many of them showing soft calcification within.
- Few subcentimeteric to centimeteric mediastinal lymphnodes are seen, largest measuring approx. 10mm in MSAD seen at station-IVR.
- No pleural effusion is seen on either side.
- Trachea is central.
- Heart size is normal.
- Esophagus is seen normally.
- Degenerative changes are seen in visualized part of spine.

IMPRESSION:

- **CALCIFIED NODULES WITH FIBRO-ATELECTATIC CHANGES AND SUSPICIOUS TREE IN BUD NODULES IN BILATERAL LUNGS AS DESCRIBED -- SEQUELAE TO CHRONIC INFECTIVE ETIOLOGY WITH ? REACTIVATION.**

Clinical correlation is necessary.

[DR. JAYENDRA KR. ARYA, MD]

Transcribed by R R...

*** End Of Report ***

