Patient Name : Mr. YASHVEER KUMAR	Visit No : CHA250039634
Age/Gender : 26 Y O M O D /M	Registration ON : 05/Mar/2025 11:34AM
Lab No : 10136929	Sample Collected ON : 05/Mar/2025 11:37AM
Referred By : Dr. MANISH TANDON	Sample Received ON : 05/Mar/2025 11:45AM
Refer Lab/Hosp : CHARAK NA	Report Generated ON : 05/Mar/2025 12:29PM
Doctor Advice : GAMA GT,USG WHOLE ABDOMEN,LFT,CBC (WHOLE BLOOD)	



Test Name	Result	Unit	Bio. Ref. Range	Method
GAMA GT				
GAMA GT	43	U/L	2 - 38	G-glutamyl-carboxy-nitroanilide



CHARAK

[Checked By]

Print.Date/Time: 05-03-2025 13:39:50

*Patient Identity Has Not Been Verified. Not For Medicolegal



Sharma

DR. NISHANT SHARMA PATHOLOGIST
DR. SHADAB PATHOLOGIST
Dr. SYED SAIF AHMAD MD (MICROBIOLOGY)

Patient Name : Mr. YASHVEER KUMAR	Visit No : CHA250039634
Age/Gender : 26 Y O M O D /M	Registration ON : 05/Mar/2025 11:34AM
Lab No : 10136929	Sample Collected ON : 05/Mar/2025 11:37AM
Referred By : Dr. MANISH TANDON	Sample Received ON : 05/Mar/2025 11:49AM
Refer Lab/Hosp : CHARAK NA	Report Generated ON : 05/Mar/2025 12:50PM
Doctor Advice : GAMA GT,USG WHOLE ABDOMEN,LFT,CBC (WHOLE BLOOD)	



Test Name	Result	Unit	Bio. Ref. Range	Method
CBC (COMPLETE BLOOD COUNT)				
Hb	15.6	g/dl	12 - 15	Non Cyanide
R.B.C. COUNT	5.30	mil/cmm	3.8 - 4.8	Electrical Impedence
PCV	48.7	%	36 - 45	Pulse hieght detection
MCV	92.1	fL	80 - 96	calculated
MCH	29.5	pg	27 - 33	Calculated
MCHC	32	g/dL	30 - 36	Calculated
RDW	13.2	%	11 - 15	RBC histogram derivation
RETIC	0.9 %	%	0.5 - 2.5	Microscopy
TOTAL LEUCOCYTES COUNT	7270	/cmm	4000 - 10000	Flocytometry
DIFFERENTIAL LEUCOCYTE COUNT				
NEUTROPHIL	48	%	40 - 75	Flowcytometry
LYMPHOCYTES	48	%	25 - 45	Flowcytometry
EOSINOPHIL	2	%	1 - 6	Flowcytometry
MONOCYTE	2	%	2 - 10	Flowcytometry
BASOPHIL	0	%	00 - 01	Flowcytometry
PLATELET COUNT	220,000	/cmm	150000 - 450000	Elect Imped..
PLATELET COUNT (MANUAL)	220,000	/cmm	150000 - 450000	Microscopy .
Absolute Neutrophils Count	3,490	/cmm	2000 - 7000	Calculated
Absolute Lymphocytes Count	3,490	/cmm	1000-3000	Calculated
Absolute Eosinophils Count	145	/cmm	20-500	Calculated
Absolute Monocytes Count	145	/cmm	200-1000	Calculated
Mentzer Index	17			
Peripheral Blood Picture	:			

Red blood cells are normocytic normochromic. WBCs show relative lymphocytes. Platelets are adequate. No immature cells or parasite seen.



[Checked By]



Sham

DR. NISHANT SHARMA PATHOLOGIST DR. SHADAB PATHOLOGIST Dr. SYED SAIF AHMAD MD (MICROBIOLOGY)

Patient Name : Mr. YASHVEER KUMAR	Visit No : CHA250039634
Age/Gender : 26 Y O M O D /M	Registration ON : 05/Mar/2025 11:34AM
Lab No : 10136929	Sample Collected ON : 05/Mar/2025 11:37AM
Referred By : Dr. MANISH TANDON	Sample Received ON : 05/Mar/2025 11:45AM
Refer Lab/Hosp : CHARAK NA	Report Generated ON : 05/Mar/2025 12:29PM
Doctor Advice : GAMA GT,USG WHOLE ABDOMEN,LFT,CBC (WHOLE BLOOD)	



Test Name	Result	Unit	Bio. Ref. Range	Method
LIVER FUNCTION TEST				
TOTAL BILIRUBIN	0.61	mg/dl	0.4 - 1.1	Diazonium Ion
CONJUGATED (D. Bilirubin)	0.10	mg/dL	0.00-0.30	Diazotization
UNCONJUGATED (I.D. Bilirubin)	0.51	mg/dL	0.1 - 1.0	Calculated
ALK PHOS	80.60	U/L	30 - 120	PNPP, AMP Buffer
SGPT	36.0	U/L	5 - 40	UV without P5P
SGOT	29.0	U/L	5 - 40	UV without P5P

*** End Of Report ***



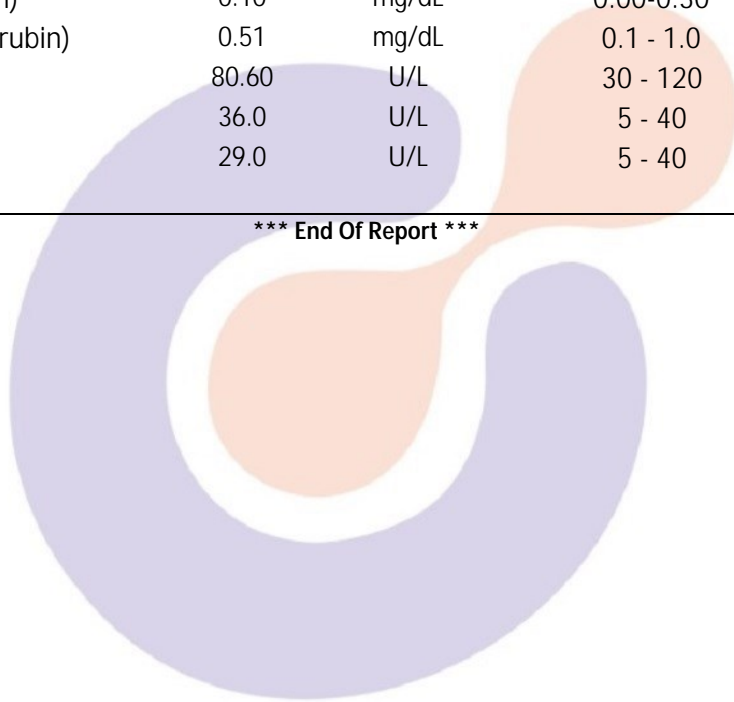

CHARAK



MC-2491

Print.Date/Time: 05-03-2025 13:39:57

*Patient Identity Has Not Been Verified. Not For Medicolegal



Sharma

DR. NISHANT SHARMA DR. SHADAB Dr. SYED SAIF AHMAD
PATHOLOGIST PATHOLOGIST MD (MICROBIOLOGY)

Patient Name	: Mr. YASHVEER KUMAR	Visit No	: CHA250039634
Age/Gender	: 26 Y O M O D /M	Registration ON	: 05/Mar/2025 11:34AM
Lab No	: 10136929	Sample Collected ON	: 05/Mar/2025 11:34AM
Referred By	: Dr.MANISH TANDON	Sample Received ON	:
Refer Lab/Hosp	: CHARAK NA	Report Generated ON	: 05/Mar/2025 01:01PM

ULTRASOUND STUDY OF WHOLE ABDOMEN

- **Liver** is mildly enlarged in size measures 152 mm and shows increased echotexture of liver parenchyma. No intrahepatic biliary radicle dilatation is seen. No space occupying lesion is seen. Hepatic veins and IVC are seen normally.
- **Gall bladder** is contracted and shows a small echogenic focus of size 3 mm in lumen.
- **CBD** is normal at porta. No obstructive lesion is seen.
- **Portal vein** Portal vein is normal at porta.
- **Pancreas** is normal in size and shows mild inhomogenous echotexture of parenchyma. PD is not dilated. No parenchymal calcification is seen. No peripancreatic collection is seen.
- **Spleen** is normal in size and shows homogenous echotexture of parenchyma. No SOL is seen.
- No retroperitoneal adenopathy is seen.
- No ascites is seen.
- **Both kidneys** are normal in size and position. No hydronephrosis is seen. No calculus or mass lesion is seen. Cortico-medullary differentiation is well maintained. Parenchymal thickness is normal. No scarring is seen. Right kidney measures 93 x 45 mm in size. Left kidney measures 100 x 40 mm in size.
- **Ureters** Both ureters are not dilated. UVJ are seen normally.
- **Urinary bladder** is normal in contour with anechoic lumen. No calculus or mass lesion is seen. UB walls are not thickened.
- Bilateral seminal vesicles are seen normally.
- **Prostate** is normal in size, measures 29 x 33 x 28 mm with weight of 14gms and shows homogenous echotexture of parenchyma. No mass lesion is seen.

OPINION:

- **Mild hepatomegaly with fatty infiltration of liver grade-I.**
- **Soft calculus / sludge in GB.**
- **Mild inhomogenous echotexture of pancreas (ADV : Serum amylase & lipase correlation).**

Clinical correlation is necessary.

[DR. R. K. SINGH, MD]

Transcribed by Rachna

*** End Of Report ***

