

Patient Name : Ms.SABIHA	Visit No : CHA250039702
Age/Gender : 15 Y/F	Registration ON : 05/Mar/2025 12:22PM
<b>Lab No : 10136997</b>	Sample Collected ON : 05/Mar/2025 12:26PM
Referred By : Dr.ATUL CHAND RASTOGI	Sample Received ON : 05/Mar/2025 12:35PM
Refer Lab/Hosp : CHARAK NA	Report Generated ON : 05/Mar/2025 02:01PM
Doctor Advice : CHEST PA,SGOT,SGPT,RANDOM,CBC (WHOLE BLOOD),FNAC	



Test Name	Result	Unit	Bio. Ref. Range	Method
<b>CBC (COMPLETE BLOOD COUNT)</b>				
Hb	12.2	g/dl	12 - 15	Non Cyanide
R.B.C. COUNT	4.70	mil/cmm	3.8 - 4.8	Electrical Impedence
PCV	39.2	%	36 - 45	Pulse hieght detection
MCV	83.4	fL	80 - 96	calculated
MCH	<b>26.0</b>	pg	27 - 33	Calculated
MCHC	31.1	g/dL	30 - 36	Calculated
RDW	14	%	11 - 15	RBC histogram derivation
RETIC	0.6 %	%	0.5 - 2.5	Microscopy
TOTAL LEUCOCYTES COUNT	7140	/cmm	4000 - 10000	Flocytometry
<b>DIFFERENTIAL LEUCOCYTE COUNT</b>				
NEUTROPHIL	64	%	40 - 70	Flowcytometry
LYMPHOCYTES	<b>25</b>	%	30 - 50	Flowcytometry
EOSINOPHIL	5	%	1 - 6	Flowcytometry
MONOCYTE	6	%	2 - 10	Flowcytometry
BASOPHIL	<b>0</b>	%	00 - 01	Flowcytometry
PLATELET COUNT	289,000	/cmm	150000 - 450000	Elect Imped..
PLATELET COUNT (MANUAL)	289000	/cmm	150000 - 450000	Microscopy .
Absolute Neutrophils Count	4,570	/cmm	2000 - 7000	Calculated
Absolute Lymphocytes Count	1,785	/cmm	1000-3000	Calculated
Absolute Eosinophils Count	357	/cmm	20-500	Calculated
Absolute Monocytes Count	428	/cmm	200-1000	Calculated
Mentzer Index	18			
Peripheral Blood Picture	:			

Red blood cells are normocytic normochromic. Platelets are adequate. No immature cells or parasite seen.



[Checked By]



*Sham*

DR. NISHANT SHARMA DR. SHADAB Dr. SYED SAIF AHMAD  
PATHOLOGIST PATHOLOGIST MD (MICROBIOLOGY)

Patient Name : Ms.SABIHA	Visit No : CHA250039702
Age/Gender : 15 Y/F	Registration ON : 05/Mar/2025 12:22PM
<b>Lab No : 10136997</b>	Sample Collected ON : 05/Mar/2025 12:26PM
Referred By : Dr.ATUL CHAND RASTOGI	Sample Received ON : 05/Mar/2025 12:29PM
Refer Lab/Hosp : CHARAK NA	Report Generated ON : 05/Mar/2025 02:01PM
Doctor Advice : CHEST PA,SGOT,SGPT,RANDOM,CBC (WHOLE BLOOD),FNAC	



Test Name	Result	Unit	Bio. Ref. Range	Method
<b>BLOOD SUGAR RANDOM</b>				
BLOOD SUGAR RANDOM	91.3	mg/dl	70 - 170	Hexokinase
<b>SGPT</b>				
SGPT	25.0	U/L	5 - 40	UV without P5P
<b>SGOT</b>				
SGOT	33.0	U/L	5 - 40	UV without P5P

\*\*\* End Of Report \*\*\*



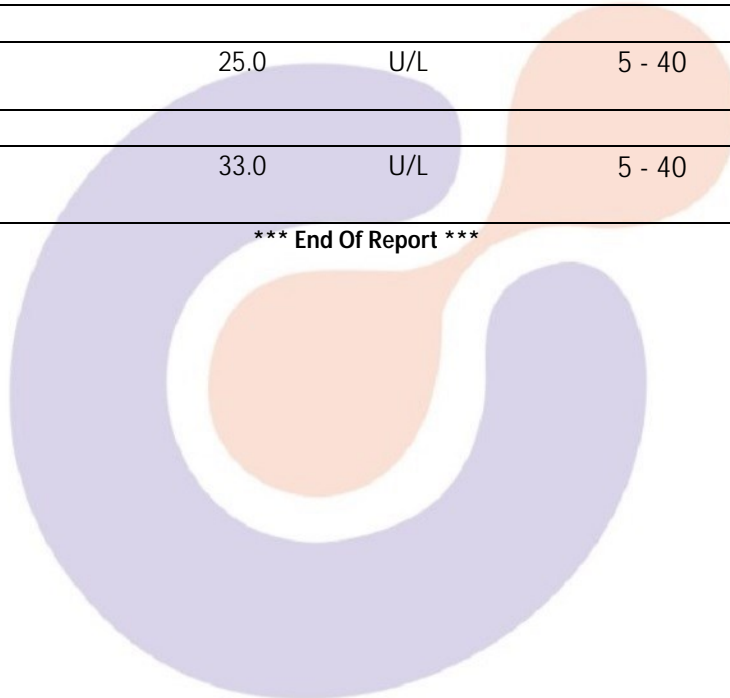

CHARAK



[Checked By]



*Sham*

DR. NISHANT SHARMA DR. SHADAB Dr. SYED SAIF AHMAD  
PATHOLOGIST PATHOLOGIST MD (MICROBIOLOGY)

---

Patient Name	: Ms.SABIHA	Visit No	: CHA250039702
Age/Gender	: 15 Y/F	Registration ON	: 05/Mar/2025 12:22PM
<b>Lab No</b>	<b>: 10136997</b>	Sample Collected ON	: 05/Mar/2025 12:22PM
Referred By	: Dr.ATUL CHAND RASTOGI	Sample Received ON	:
Refer Lab/Hosp	: CHARAK NA	Report Generated ON	: 05/Mar/2025 02:10PM

---

**SKIAGRAM CHEST PA VIEW**

- Mild mediastinal widening is seen.
- Both lung fields are clear.
- Bilateral hilar shadows are prominent.
- Cardiac shadow is within normal limits.
- Both CP angles are clear.
- Soft tissue and bony cage are seen normally.
- Both domes of diaphragm are sharply defined.

**IMPRESSION:**

**? HILAR AND MEDIASTINAL LYMPHADENOPATHY .**

**Clinical correlation is necessary.**

**[DR. RAJESH KUMAR SHARMA, MD]**

TRANSCRIBED BY: ANUP

---

\*\*\* End Of Report \*\*\*

