

292/05, Tulsidas Marg, Basement Chowk, Lucknow-226 003

Phone: 0522-4062223, 9305548277, 8400888844 9415577933, 9336154100, Tollfree No.: 8688360360

E-mail: charak1984@gmail.com CMO Reg. No. RMEE 2445133

CMO Reg. No. RMEE 2445133 NABL Reg. No. MC-2491 Certificate No. MIS-2023-0218

Patient Name : Mr.IKRAM ALI

Age/Gender : 50 Y/M

Lab No : 10137406

Referred By : Dr.ATUL CHAND RASTOGI

Refer Lab/Hosp : CHARAK NA

P.R.

Doctor Advice : CREATININE,RANDOM,CBC (WHOLE BLOOD),DIGITAL 1

Visit No : CHA250040111

Registration ON : 05/Mar/2025 07:38PM

Sample Collected ON : 05/Mar/2025 07: 43PM

Sample Received ON : 05/Mar/2025 07:45PM

Report Generated ON : 05/Mar/2025 08:19PM

Test Name	Result	Unit	Bio. Ref. Range	Method			
CBC (COMPLETE BLOOD COUNT)							
Hb	15.0	g/dl	12 - 15	Non Cyanide			
R.B.C. COUNT	5.50	mil/cmm	3.8 - 4.8	Electrical			
				Impedence			
PCV	46.5	%	36 - 45	Pulse hieght			
				detection			
MCV	84.5	fL	80 - 96	calculated			
MCH	27.3	pg	27 - 33	Calculated			
MCHC	32.3	g/dL	30 - 36	Calculated			
RDW	12.8	%	11 - 15	RBC histogram			
				derivation			
RETIC	1.2 %	%	0.5 - 2.5	Microscopy			
TOTAL LEUCOCYTES COUNT	8560	/cmm	4000 - 10000	Flocytrometry			
DIFFERENTIAL LEUCOCYTE COUNT	V 4-V						
NEUTROPHIL	71	%	40 - 75	Flowcytrometry			
LYMPHOCYTES	22	%	25 - 45	Flowcytrometry			
EOSINOPHIL	4	%	1 - 6	Flowcytrometry			
MONOCYTE	3	%	2 - 10	Flowcytrometry			
BASOPHIL	0	%	00 - 01	Flowcytrometry			
PLATELET COUNT	369,000	/cmm	150000 - 450000	Elect Imped			
PLATELET COUNT (MANUAL)	369000	/cmm	150000 - 450000	Microscopy.			
Absolute Neutrophils Count	6,078	/cmm	2000 - 7000	Calculated			
Absolute Lymphocytes Count	1,883	/cmm	1000-3000	Calculated			
Absolute Eosinophils Count	342	/cmm	20-500	Calculated			
Absolute Monocytes Count	257	/cmm	200-1000	Calculated			
Mentzer Index	15						
Peripheral Blood Picture	:						

Red blood cells are normocytic normochromic. Platelets are adequate. No immature cells or parasite seen.





DR. SHADABKHAN



292/05, Tulsidas Marg, Basement Chowk, Lucknow-226 003

Phone: 0522-4062223, 9305548277, 8400888844 9415577933, 9336154100, Tollfree No.: 8688360360

E-mail: charak1984@gmail.com

CMO Reg. No. RMEE 2445133 NABLReg. No. MC-2491 Certificate No. MIS-2023-0218

Patient Name : Mr.IKRAM ALI

Age/Gender : 50 Y/M

Lab No : 10137406

Referred By : Dr.ATUL CHAND RASTOGI

: CHARAK NA Refer Lab/Hosp

P.R.

. CREATININE,RANDOM,CBC (WHOLE BLOOD),DIGITAL 1 Doctor Advice

Visit No : CHA250040111

Registration ON : 05/Mar/2025 07:38PM

Sample Collected ON : 05/Mar/2025 07:43PM

: 05/Mar/2025 07:48PM Sample Received ON

Report Generated ON : 06/Mar/2025 09:16AM

Test Name	Result	Unit	Bio. Ref. Range	Method	
BLOOD SUGAR RANDOM					
BLOOD SUGAR RANDOM	112.1	mg/dl	70 - 170	Hexokinase	
SERUM CREATININE					
CREATININE	0.70	mg/dl	0.50 - 1.40	Alkaline picrate- kinetic	

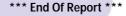

CHARAK



09:50:35

Print.Date/Time: 06-03-2025

MC-2491 Print.Date/Time: 06-03-2025 09:50:35
\*Patient Identity Has Not Been Verified. Not For Medicolegal

DR. NISHANT SHARMA DR. SHADAB **PATHOLOGIST** 

Dr. SYED SAIF AHMAD **PATHOLOGIST** MD (MICROBIOLOGY)

Page 2 of 2

Patient Name : Mr. I KRAM ALI Visit No : CHA250040111

 Age/Gender
 : 50 Y/M
 Registration ON
 : 05/Mar/2025 07:38PM

 Lab No
 : 10137406
 Sample Collected ON
 : 05/Mar/2025 07:38PM

Referred By : Dr.ATUL CHAND RASTOGI Sample Received ON

Refer Lab/Hosp : CHARAK NA Report Generated ON : 05/Mar/2025 08:48PM

## SKIAGRAM CHEST PA VIEW

- Fibro-calcific opacities are seen in both lung fields (more on both upper zones).
- Bilateral hilar shadows are normal.
- Cardiac shadow is within normal limits.
- Both CP angles are clear.
- Soft tissue and bony cage are seen normally.
- Both domes of diaphragm are sharply defined.

## **IMPRESSION:**

• FTC OF KOCH'S.

Clinical correlation is necessary.

[DR. K K SINGH , RADIOLOGIST] [DR. R.K SINGH , MD]

\*\*\* End Of Report \*\*\*

