

Patient Name : Mrs. MUNAWWAR ZAIDI	Visit No : CHA250040130
Age/Gender : 84 Y O M O D /F	Registration ON : 05/Mar/2025 08:10PM
Lab No : 10137425	Sample Collected ON : 05/Mar/2025 08:21PM
Referred By : Dr. ATUL CHAND RASTOGI	Sample Received ON : 05/Mar/2025 10:33PM
Refer Lab/Hosp : CHARAK NA	Report Generated ON : 06/Mar/2025 09:44AM
Doctor Advice : CREATININE,CBC (WHOLE BLOOD),RANDOM,CT HEAD PLAIN	



Test Name	Result	Unit	Bio. Ref. Range	Method
<b>CBC (COMPLETE BLOOD COUNT)</b>				
Hb	14.7	g/dl	12 - 15	Non Cyanide
R.B.C. COUNT	<b>4.90</b>	mil/cmm	3.8 - 4.8	Electrical Impedence
PCV	<b>45.8</b>	%	36 - 45	Pulse hieght detection
MCV	93.7	fL	80 - 96	calculated
MCH	30.1	pg	27 - 33	Calculated
MCHC	32.1	g/dL	30 - 36	Calculated
RDW	14	%	11 - 15	RBC histogram derivation
RETIC	0.7 %	%	0.5 - 2.5	Microscopy
TOTAL LEUCOCYTES COUNT	6940	/cmm	4000 - 10000	Flocytometry
<b>DIFFERENTIAL LEUCOCYTE COUNT</b>				
NEUTROPHIL	67	%	40 - 75	Flowcytometry
LYMPHOCYTES	25	%	25 - 45	Flowcytometry
EOSINOPHIL	2	%	1 - 6	Flowcytometry
MONOCYTE	6	%	2 - 10	Flowcytometry
BASOPHIL	<b>0</b>	%	00 - 01	Flowcytometry
PLATELET COUNT	250,000	/cmm	150000 - 450000	Elect Imped..
PLATELET COUNT (MANUAL)	250,000	/cmm	150000 - 450000	Microscopy .
Absolute Neutrophils Count	4,650	/cmm	2000 - 7000	Calculated
Absolute Lymphocytes Count	1,735	/cmm	1000-3000	Calculated
Absolute Eosinophils Count	139	/cmm	20-500	Calculated
Absolute Monocytes Count	416	/cmm	200-1000	Calculated
Mentzer Index	19			
Peripheral Blood Picture	:			

Red blood cells are normocytic normochromic. Platelets are adequate. No immature cells or parasite seen.



[Checked By]



*Sham*

DR. NISHANT SHARMA PATHOLOGIST    DR. SHADAB PATHOLOGIST    Dr. SYED SAIF AHMAD MD (MICROBIOLOGY)

Patient Name : Mrs. MUNAWWAR ZAIDI  
Age/Gender : 84 Y O M O D /F  
Lab No : 10137425  
Referred By : Dr. ATUL CHAND RASTOGI  
Refer Lab/Hosp : CHARAK NA  
Doctor Advice : CREATININE,CBC (WHOLE BLOOD),RANDOM,CT HEAD PLAIN  
Visit No : CHA250040130  
Registration ON : 05/Mar/2025 08:10PM  
Sample Collected ON : 05/Mar/2025 08:21PM  
Sample Received ON : 05/Mar/2025 08:33PM  
Report Generated ON : 06/Mar/2025 09:16AM



Test Name	Result	Unit	Bio. Ref. Range	Method
<b>BLOOD SUGAR RANDOM</b>				
BLOOD SUGAR RANDOM	113.5	mg/dl	70 - 170	Hexokinase
<b>SERUM CREATININE</b>				
CREATININE	0.90	mg/dl	0.50 - 1.40	Alkaline picrate-kinetic

\*\*\* End Of Report \*\*\*



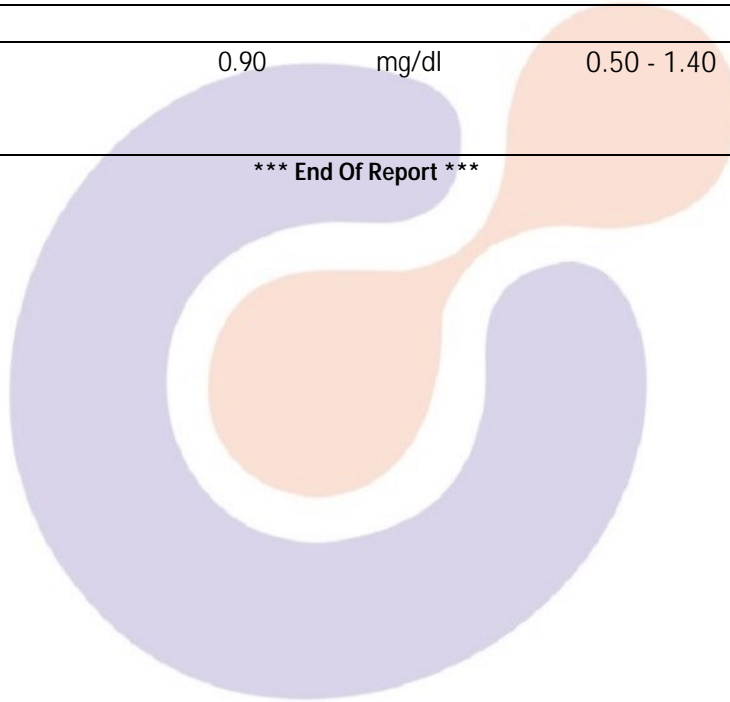

CHARAK



*Sham*

---

Patient Name	: Mrs. MUNAWWAR ZAIDI	Visit No	: CHA250040130
Age/Gender	: 84 Y O M O D /F	Registration ON	: 05/Mar/2025 08:10PM
<b>Lab No</b>	<b>: 10137425</b>	Sample Collected ON	: 05/Mar/2025 08:10PM
Referred By	: Dr.ATUL CHAND RASTOGI	Sample Received ON	:
Refer Lab/Hosp	: CHARAK NA	Report Generated ON	: 06/Mar/2025 10:35AM

---

**CT STUDY OF HEAD**

**Infratentorial**

- Cerebellopontine angle and prepontine cisterns are seen normally.
- Fourth ventricle is normal in size and midline in location.
- Cerebellar parenchyma and brain stem appears to be normal.

**Supratentorial**

- Cortical sulci are prominent.
- Both the cerebral hemisphere show normal gray and white matter differentiation.
- Third and both lateral ventricles are prominent. Paraventricular white matter hypodensities are seen.
- Basal cisterns are clear.
- No midline shift is seen.

**IMPRESSION:**

- **DIFFUSE CEREBRAL ATROPHY WITH WHITE MATTER ISCHEMIC CHANGES.**

**Clinical correlation is necessary.**

**[DR. JAYENDRA KUMAR, MD]**

TRANSCRIBED BY: ANUP

---

\*\*\* End Of Report \*\*\*

