

Patient Name : Mr.NAZAR MOHAMMAD	Visit No : CHA250040497
Age/Gender : 62 Y/M	Registration ON : 06/Mar/2025 12: 43PM
Lab No : 10137792	Sample Collected ON : 06/Mar/2025 12: 47PM
Referred By : Dr.MANISH TANDON	Sample Received ON : 06/Mar/2025 01: 02PM
Refer Lab/Hosp : CHARAK NA	Report Generated ON : 06/Mar/2025 02: 57PM
Doctor Advice : CHEST PA,NA+K+,CREATININE,Albumin,ASCITIC FLUID CYTOLOGY,ASCITIC FLUID C/S,ASCITIC FLUID ADA,AFB,FLUID PROTEIN,ALBUMIN (FLUID),Sugar (Fluid),TLC Fluid,DLC (Fluid),GRAM S STAIN	



ASCITIC FLUID R/M

Test Name	Result	Unit	Bio. Ref. Range	Method
-----------	--------	------	-----------------	--------

TLC Fluid				
TLC (Fluid)	750/cmm.	/cmm.	Adult: 0-5/cumm, -Neonates: 0-30/cumm	

DLC (Fluid)				
DLC (Fluid)	10%- Polymorphs, 90%- Lymphocytes		Neonates: Polymorphs 0-8 %,Lymphocytes 05 -35 %,Monocytes 50-90 % Adult: Polymorphs 0-6 %,Lymphocytes40-80 %,Monocytes 15-45 %	

Sugar (Fluid)				
Sugar (Fluid)	89	mg/dl	Adult : 40-70 mg/dl, Newborn : 60-80 mg/dl	

SERUM ALBUMIN				
ALBUMIN	3.1	gm/dl	3.20 - 5.50	Bromcresol Green (BCG)

PROTEIN (Fluid)				
PROTEIN Fluid	5.30	g/dl		

ALBUMIN (FLUID)				
Albumin (fluid)	2.31			Bromcresol Green (BCG)

[Checked By]



Sharma

DR. NISHANT SHARMA DR. SHADAB Dr. SYED SAIF AHMAD
PATHOLOGIST PATHOLOGIST MD (MICROBIOLOGY)

Patient Name : Mr.NAZAR MOHAMMAD	Visit No : CHA250040497
Age/Gender : 62 Y/M	Registration ON : 06/Mar/2025 12: 43PM
Lab No : 10137792	Sample Collected ON : 06/Mar/2025 12: 47PM
Referred By : Dr.MANISH TANDON	Sample Received ON : 06/Mar/2025 01: 02PM
Refer Lab/Hosp : CHARAK NA	Report Generated ON : 06/Mar/2025 02: 57PM
Doctor Advice : CHEST PA,NA+K+,CREATININE,Albumin,ASCITIC FLUID CYTOLOGY,ASCITIC FLUID C/S,ASCITIC FLUID ADA,AFB,FLUID PROTEIN,ALBUMIN (FLUID),Sugar (Fluid),TLC Fluid,DLC (Fluid),GRAM S STAIN	



ASCITIC FLUID R/M				
Test Name	Result	Unit	Bio. Ref. Range	Method

ASCITIC FLUID ADA

ADENOSINE DEAMINASE (ADA)	46.27	u/l	Serum,Plasma and Body fluid; Normal : < 20 U/L ~Suspect: 20 -23 U/L~Positive More than 23 U/L	
---------------------------	-------	-----	--	--

REMARK :-

- High values may be found in various forms of tuberculosis. It may also be increased in kidney disorders, infections mononucleosis, typhoid, viral hepatitis & malignant tumours.
- ADA is reported to be stable in serum for 3 days and in biological fluids for 2 days at 2 - 8 degree C

AFB		
ACID FAST BACILLI	Negative	NEGATIVE

GRAM S STIAN		
Grams Stain	No pus cells seen. No micro-organism seen.	NEGATIVE



[Checked By]

Print.Date/Time: 06-03-2025 16:25:13

*Patient Identity Has Not Been Verified. Not For Medicolegal

Sharma

DR. NISHANT SHARMA PATHOLOGIST DR. SHADAB PATHOLOGIST Dr. SYED SAIF AHMAD MD (MICROBIOLOGY)

Patient Name : Mr.NAZAR MOHAMMAD	Visit No : CHA250040497
Age/Gender : 62 Y/M	Registration ON : 06/Mar/2025 12: 43PM
Lab No : 10137792	Sample Collected ON : 06/Mar/2025 12: 47PM
Referred By : Dr.MANISH TANDON	Sample Received ON : 06/Mar/2025 12: 56PM
Refer Lab/Hosp : CHARAK NA	Report Generated ON : 06/Mar/2025 01: 38PM
Doctor Advice : CHEST PA,NA+K+,CREATININE,Albumin,ASCITIC FLUID CYTOLOGY,ASCITIC FLUID C/S,ASCITIC FLUID ADA,AFB,FLUID PROTEIN,ALBUMIN (FLUID),Sugar (Fluid),TLC Fluid,DLC (Fluid),GRAM S STAIN	



Test Name	Result	Unit	Bio. Ref. Range	Method
NA+K+				
SODIUM Serum	136.0	MEq/L	135 - 155	ISE Direct
POTASSIUM Serum	3.9	MEq/L	3.5 - 5.5	ISE Direct
SERUM CREATININE				
CREATININE	1.30	mg/dl	0.50 - 1.40	Alkaline picrate-kinetic

*** End Of Report ***



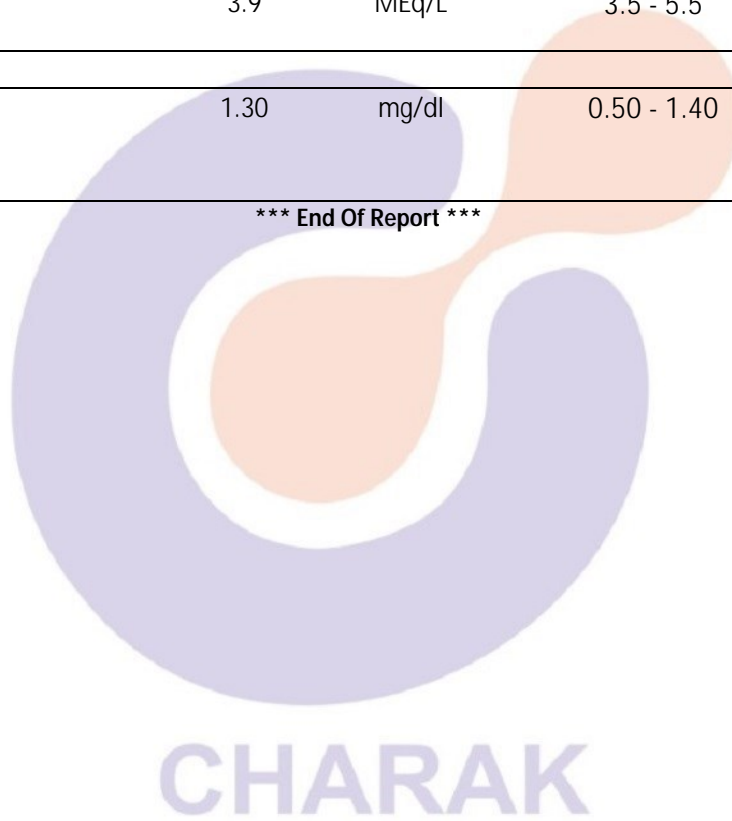

CHARAK



MC-2491

Print.Date/Time: 06-03-2025 16:25:15

*Patient Identity Has Not Been Verified. Not For Medicolegal



[Checked By]

DR. NISHANT SHARMA
PATHOLOGIST

DR. SHADAB
PATHOLOGIST

Dr. Aditi D Agarwal
DR. ADITI D AGARWAL
PATHOLOGIST

Patient Name	: Mr.NAZAR MOHAMMAD	Visit No	: CHA250040497
Age/Gender	: 62 Y/M	Registration ON	: 06/Mar/2025 12:43PM
Lab No	: 10137792	Sample Collected ON	: 06/Mar/2025 12:43PM
Referred By	: Dr.MANISH TANDON	Sample Received ON	:
Refer Lab/Hosp	: CHARAK NA	Report Generated ON	: 06/Mar/2025 03:02PM

SKIAGRAM CHEST PA VIEW

- Both lung fields are clear.
- Mild cardiomegaly is present.
- Right CP angle is obliterated---Pleural effusion right.
- Soft tissue and bony cage are seen normally.
- Both domes of diaphragm are sharply defined.

Clinical correlation and Cardiac evaluation is needed.

[DR. RAJESH KUMAR SHARMA, MD]

Transcribed by Purvi

*** End Of Report ***

