

Я

292/05, Tulsidas Marg, Basement Chowk, Lucknow-226 003 Phone : 0522-4062223, 9305548277, 8400888844 9415577933, 9336154100, Tollfree No.: 8688360360 E-mail : charak1984@gmail.com

CMO Reg. No. RMEE 2445133 NABL Reg. No. MC-2491 Certificate No. MIS-2023-0218

Patient Name	: Ms.RINKI	Visit No	: CHA250040564
Age/Gender	: 25 Y/F	Registration ON	: 06/Mar/2025 01:36PM
Lab No	: 10137859	Sample Collected ON	: 06/Mar/2025 01:36PM
Referred By	: Dr.SAMUDAIK SWASTH KENDRA	Sample Received ON	:
Refer Lab/Hosp	: CHARAK NA	Report Generated ON	: 06/Mar/2025 03:12PM

SKIAGRAM CHEST PA VIEW

- Fibro-calcific opacities are seen in both upper and mid zones.
- Bilateral hilar shadows are prominent.
- Cardiac shadow is within normal limits.
- Both CP angles are clear.
- Soft tissue and bony cage are seen normally.
- Both domes of diaphragm are sharply outlined. OPINION:
- F.U.C OF KOCH' CHEST.

Please compare with previous skiagram.

Transcribed by Purvi

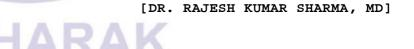

*** End Of Report ***

