

Patient Name : Mr. SHADAB HUSAIN
Age/Gender : 42 Y/M
Lab No : 10138166
Referred By : Dr. SP SINGH**
Refer Lab/Hosp : CHARAK NA
Doctor Advice : CT UROGRAPHY, UREA, CREATININE

Visit No : CHA250040871
Registration ON : 06/Mar/2025 08:53PM
Sample Collected ON : 06/Mar/2025 08:55PM
Sample Received ON : 06/Mar/2025 09:28PM
Report Generated ON : 07/Mar/2025 09:11AM



Test Name	Result	Unit	Bio. Ref. Range	Method
BLOOD UREA				
BLOOD UREA	21.90	mg/dl	15 - 45	Urease, UV, Serum
SERUM CREATININE				
CREATININE	0.70	mg/dl	0.50 - 1.40	Alkaline picrate-kinetic

*** End Of Report ***



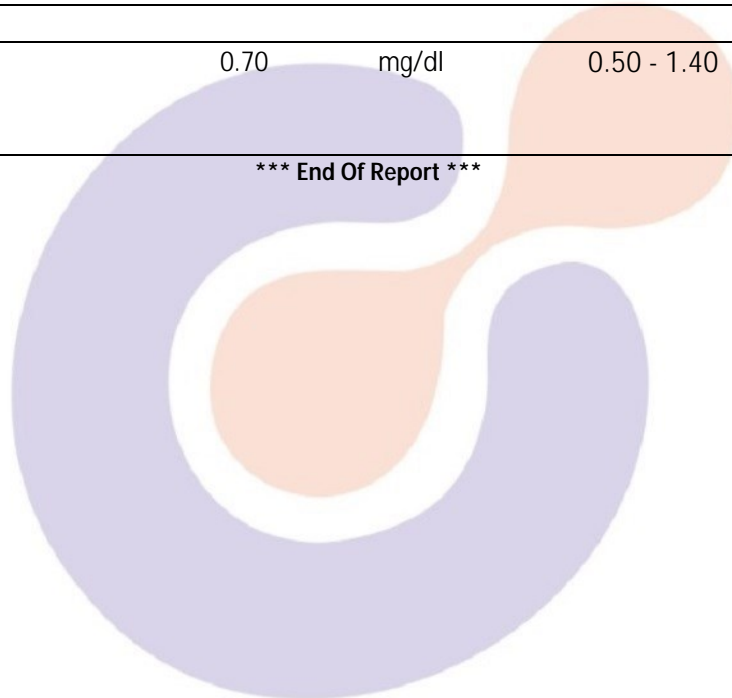

CHARAK



MC-2491

Print.Date/Time: 07-03-2025 11:15:18

*Patient Identity Has Not Been Verified. Not For Medicolegal



Sham

DR. NISHANT SHARMA
PATHOLOGIST

DR. SHADAB
PATHOLOGIST

Dr. SYED SAIF AHMAD
MD (MICROBIOLOGY)

Patient Name	: Mr.SHADAB HUSAIN	Visit No	: CHA250040871
Age/Gender	: 42 Y/M	Registration ON	: 06/Mar/2025 08:53PM
Lab No	: 10138166	Sample Collected ON	: 06/Mar/2025 08:53PM
Referred By	: Dr.SP SINGH**	Sample Received ON	:
Refer Lab/Hosp	: CHARAK NA	Report Generated ON	: 07/Mar/2025 10:41AM

CT UROGRAPHY

- **Right Kidney** is normal in size and position. Mild hydronephrosis is seen. Right pelvicalyceal system is bifid. Radio-opaque calculi are seen in middle & inferior calyces measuring 3.1mm & 3.2 mm. Right renal pelvis is extrarenal & dilated. A radio-opaque calculus measuring 9.4 mm (HU + 1246) is seen at P.U.J. No mass lesion is seen. Right kidney measures 96 x 46 mm.
- **Left Kidney** is normal in size and position. No hydronephrosis is seen. No calculus or mass lesion is seen. Left kidney measures 96 x 46 mm.
- Bilateral kidneys show normal excretion of contrast.
- **Ureters** Both ureters are not dilated. UVJ are seen normally.
- **Urinary bladder** is normal in contour with normal lumen. No calculus or mass lesion is seen. UB walls are not thickened
- Bilateral seminal vesicles are seen normally.
- **Prostate** is normal in size and shows normal density of parenchyma. No mass lesion is seen.

IMPRESSION:

- **SMALL RIGHT RENAL CALCULI WITH RIGHT P.U.J CALCULUS WITH MILD HYDRONEPHROSIS RIGHT KIDNEY.**

Clinical correlation is necessary.

[DR. RAJESH KUMAR SHARMA, MD]

Transcribed by Priyanka...

*** End Of Report ***

