

PR.

292/05, Tulsidas Marg, Basement Chowk, Lucknow-226 003 Phone: 0522-4062223, 9305548277, 8400888844 9415577933, 9336154100, Tollfree No.: 8688360360 E-mail: charak1984@gmail.com

#### CMO Reg. No. RMEE 2445133 NABL Reg. No.MC-2491 Certificate No. MIS-2023-0218

Patient Name	: Ms.RINKI	Visit No	: CHA250041009
Age/Gender	: 30 Y/F	Registration ON	: 07/Mar/2025 10:11AM
Lab No	: 10138304	Sample Collected ON	: 07/Mar/2025 10:11AM
Referred By	: Dr.SUDHIR KUMAR	Sample Received ON	:
Refer Lab/Hosp	: CHARAK NA	Report Generated ON	: 07/Mar/2025 11:12AM







292/05, Tulsidas Marg, Basement Chowk, Lucknow-226 003 Phone: 0522-4062223, 9305548277, 8400888844 9415577933, 9336154100, Tollfree No.: 8688360360 E-mail: charak1984@gmail.com

CMO Reg. No. RMEE 2445133 NABL Reg. No. MC-2491 Certificate No. MIS-2023-0218

Patient Name	: Ms.RINKI	Visit No	: CHA250041009
Age/Gender	: 30 Y/F	Registration ON	: 07/Mar/2025 10:11AM
Lab No	: 10138304	Sample Collected ON	: 07/Mar/2025 10:11AM
Referred By	: Dr.SUDHIR KUMAR	Sample Received ON	:
Refer Lab/Hosp	: CHARAK NA	Report Generated ON	: 07/Mar/2025 11:12AM

# **ULTRASOUND STUDY OF WHOLE ABDOMEN**

## Excessive gaseous bowel shadow.

- **Liver** is mildly enlarged in size (~ 156 mm), and shows increased echotexture of liver parenchyma. No intrahepatic biliary radicle dilatation is seen. No space occupying lesion is seen. Hepatic veins and IVC are seen normally.
- <u>Gall bladder</u> is normal in size and shows anechoic lumen. No calculus / mass lesion is seen. GB walls are not thickened
- **<u>CBD</u>** is normal at porta. No obstructive lesion is seen.
- **<u>Portal vein</u>** Portal vein is normal at porta.
- **<u>Pancreas</u>** is normal in size and shows homogenous echotexture of parenchyma. PD is not dilated. No parenchymal calcification is seen. No peripancreatic collection is seen.
- <u>Spleen</u> is normal in size and shows homogenous echotexture of parenchyma. No SOL is seen.
- No retroperitoneal adenopathy is seen.
- No ascites is seen.
- <u>Both kidneys</u> are normal in size and position. No hydronephrosis is seen. No calculus or mass lesion is seen. Cortico-medullary differentiation is well maintained. Parenchymal thickness is normal. No scarring is seen. Right kidney measures 91 x 43 mm in size. Left kidney measures 101 x 42 mm in size.
- <u>Ureters</u> Both ureters are not dilated. UVJ are seen normally.
- <u>Urinary bladder</u> is normal in contour with anechoic lumen. No calculus or mass lesion is seen. UB walls are not thickened.
- <u>Uterus</u> is normal in size, measures 85 x 38 x 39 mm and shows homogenous myometrial echotexture. Endometrial thickness measures 9 mm. No endometrial collection is seen. No mass lesion is seen.
- **<u>Cervix</u>** is normal.
- **Both ovaries** are normal in size and echotexture. Right ovary measures 25 x 21 x 16 mm vol. 4.6 cc. Left ovary measures 21 x 20 x 16 mm vol. 3.9 cc.
- No adnexal mass lesion is seen.
- No free fluid is seen in Cul-de-Sac.

### **OPINION:**

• Mild hepatomegaly with fatty infiltration of liver grade-I.

(Possibility of acid peptic disease could not be ruled out).

### Clinical correlation is necessary.

Transcribed By: Priyanka

[DR. R. K. SINGH, MD]







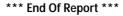

292/05, Tulsidas Marg, Basement Chowk, Lucknow-226 003 Phone: 0522-4062223, 9305548277, 8400888844 9415577933, 9336154100, Tollfree No.: 8688360360 E-mail: charak1984@gmail.com

#### CMO Reg. No. RMEE 2445133 NABL Reg. No.MC-2491 Certificate No. MIS-2023-0218

Patient Name	: Ms.RINKI	Visit No	: CHA250041009
Age/Gender	: 30 Y/F	Registration ON	: 07/Mar/2025 10:11AM
Lab No	: 10138304	Sample Collected ON	: 07/Mar/2025 10:11AM
Referred By	: Dr.SUDHIR KUMAR	Sample Received ON	:
Refer Lab/Hosp	: CHARAK NA	Report Generated ON	: 07/Mar/2025 11:12AM



