

Patient Name : Mr.MOHD ASHRAF	Visit No : CHA250041305
Age/Gender : 22 Y/M	Registration ON : 07/Mar/2025 02:32PM
Lab No : 10138600	Sample Collected ON : 07/Mar/2025 02:34PM
Referred By : Dr.NASIR AHMAD	Sample Received ON : 07/Mar/2025 02:42PM
Refer Lab/Hosp : CHARAK NA	Report Generated ON : 07/Mar/2025 04:09PM
Doctor Advice : WIDAL,MP,CBC (WHOLE BLOOD)	



Test Name	Result	Unit	Bio. Ref. Range	Method
MALARIAL PARASITE (MP)				
MALARIAL PARASITE (MP)	Negative		NEGATIVE	

WIDAL	
Sample Type : SERUM	
SALMONELLA TYPHI O	1/40
SALMONELLA TYPHI H	1/40
NOTE:	Negative

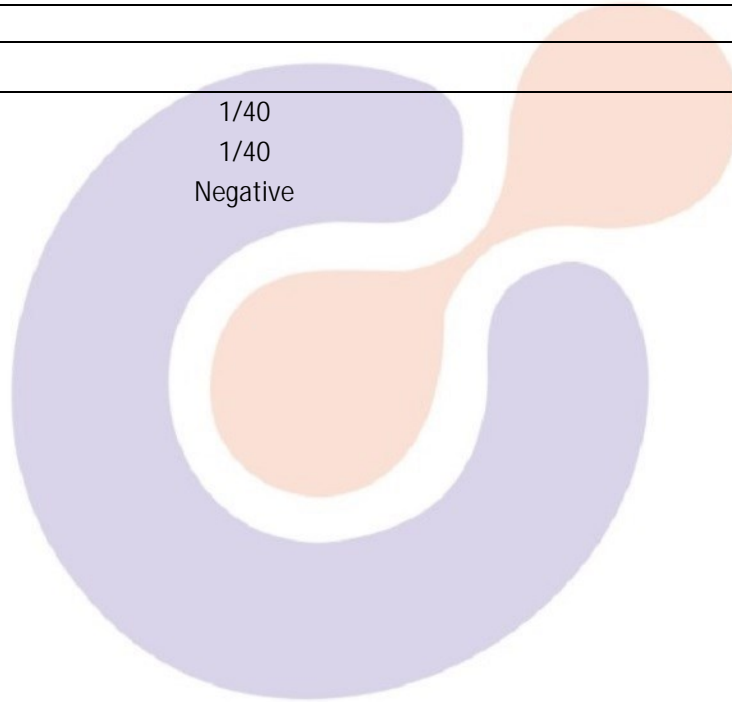

CHARAK

[Checked By]

Print.Date/Time: 07-03-2025 16:51:42

*Patient Identity Has Not Been Verified. Not For Medicolegal



DR. NISHANT SHARMA
PATHOLOGIST

DR. SHADAB
PATHOLOGIST

Aditi D Agarwal
DR. ADITI D AGARWAL
PATHOLOGIST

Patient Name : Mr.MOHD ASHRAF	Visit No : CHA250041305
Age/Gender : 22 Y/M	Registration ON : 07/Mar/2025 02: 32PM
Lab No : 10138600	Sample Collected ON : 07/Mar/2025 02: 34PM
Referred By : Dr.NASIR AHMAD	Sample Received ON : 07/Mar/2025 02: 44PM
Refer Lab/Hosp : CHARAK NA	Report Generated ON : 07/Mar/2025 03: 57PM
Doctor Advice : WIDAL,MP,CBC (WHOLE BLOOD)	



Test Name	Result	Unit	Bio. Ref. Range	Method
CBC (COMPLETE BLOOD COUNT)				
Hb	13.8	g/dl	12 - 15	Non Cyanide
R.B.C. COUNT	4.90	mil/cmm	3.8 - 4.8	Electrical Impedence
PCV	41.8	%	36 - 45	Pulse hieght detection
MCV	85.8	fL	80 - 96	calculated
MCH	28.3	pg	27 - 33	Calculated
MCHC	33	g/dL	30 - 36	Calculated
RDW	12.4	%	11 - 15	RBC histogram derivation
RETIC	0.4 %	%	0.5 - 2.5	Microscopy
TOTAL LEUCOCYTES COUNT	5030	/cmm	4000 - 10000	Flocytometry
DIFFERENTIAL LEUCOCYTE COUNT				
NEUTROPHIL	74	%	40 - 75	Flowcytometry
LYMPHOCYTES	21	%	25 - 45	Flowcytometry
EOSINOPHIL	0	%	1 - 6	Flowcytometry
MONOCYTE	5	%	2 - 10	Flowcytometry
BASOPHIL	0	%	00 - 01	Flowcytometry
PLATELET COUNT	145,000	/cmm	150000 - 450000	Elect Imped..
PLATELET COUNT (MANUAL)	150,000	/cmm	150000 - 450000	Microscopy .
Absolute Neutrophils Count	3,722	/cmm	2000 - 7000	Calculated
Absolute Lymphocytes Count	1,056	/cmm	1000-3000	Calculated
Absolute Monocytes Count	252	/cmm	200-1000	Calculated
Mentzer Index	18			
Peripheral Blood Picture	:			

.Red blood cells are normocytic normochromic. Platelets are adequate. No immature cells or parasite seen.

*** End Of Report ***



[Checked By]



DR. NISHANT SHARMA
PATHOLOGIST

DR. SHADAB
PATHOLOGIST

Aditi D Agarwal
DR. ADITI D AGARWAL
PATHOLOGIST