Patient Name : Mr.AKHILESH KUMAR Visit No : CHA250041464  
Age/Gender : 30 Y/M Registration ON : 07/Mar/2025 08:07PM  
Lab No : 10138759 Sample Collected ON : 07/Mar/2025 08:09PM  
Referred By : Dr.MANISH TANDON Sample Received ON : 07/Mar/2025 08:21PM  
Refer Lab/Hosp : CHARAK NA Report Generated ON : 08/Mar/2025 09:47AM  
Doctor Advice : Albumin,DIGITAL 1,URIC ACID,NA+K+,CREATININE,CBC (WHOLE BLOOD)



Test Name	Result	Unit	Bio. Ref. Range	Method
<b>URIC ACID</b>				
Sample Type : SERUM				
SERUM URIC ACID	3.5	mg/dL	2.40 - 5.70	Uricase,Colorimetric
<b>SERUM ALBUMIN</b>				
ALBUMIN	2.8	gm/dl	3.20 - 5.50	Bromcresol Green (BCG)



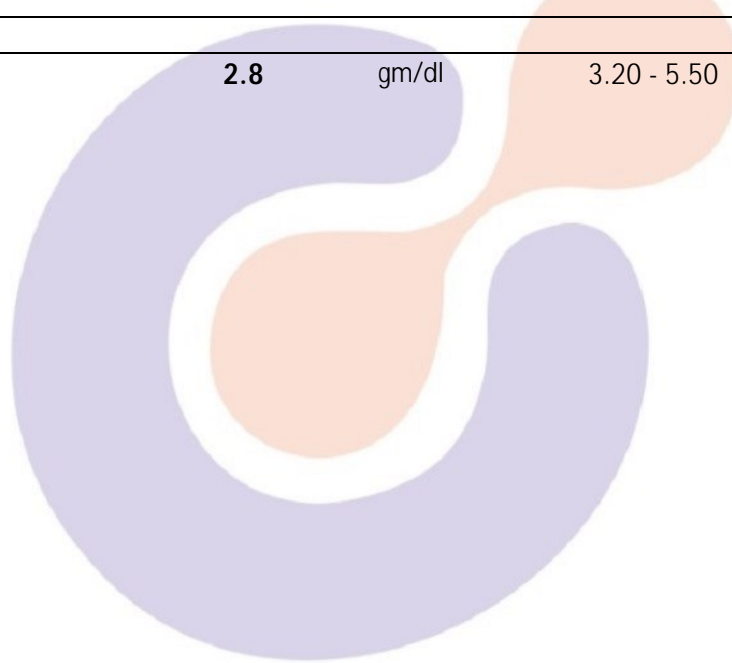

CHARAK

[Checked By]

Print.Date/Time: 08-03-2025 11:00:53

\*Patient Identity Has Not Been Verified. Not For Medicolegal



DR. NISHANT SHARMA DR. SHADAB Dr. SYED SAIF AHMAD  
PATHOLOGIST PATHOLOGIST MD (MICROBIOLOGY)

Patient Name : Mr.AKHILESH KUMAR	Visit No : CHA250041464
Age/Gender : 30 Y/M	Registration ON : 07/Mar/2025 08:07PM
<b>Lab No : 10138759</b>	Sample Collected ON : 07/Mar/2025 08:09PM
Referred By : Dr.MANISH TANDON	Sample Received ON : 07/Mar/2025 11:37PM
Refer Lab/Hosp : CHARAK NA	Report Generated ON : 08/Mar/2025 10:21AM
Doctor Advice : Albumin,DIGITAL 1,URIC ACID,NA+K+,CREATININE,CBC (WHOLE BLOOD)	



Test Name	Result	Unit	Bio. Ref. Range	Method
<b>CBC (COMPLETE BLOOD COUNT)</b>				
Hb	14.1	g/dl	12 - 15	Non Cyanide
R.B.C. COUNT	<b>5.60</b>	mil/cmm	3.8 - 4.8	Electrical Impedence
PCV	44.7	%	36 - 45	Pulse hieght detection
MCV	80.5	fL	80 - 96	calculated
MCH	<b>25.4</b>	pg	27 - 33	Calculated
MCHC	31.5	g/dL	30 - 36	Calculated
RDW	<b>16</b>	%	11 - 15	RBC histogram derivation
RETIC	0.9 %	%	0.5 - 2.5	Microscopy
TOTAL LEUCOCYTES COUNT	8730	/cmm	4000 - 10000	Flocytrometry
<b>DIFFERENTIAL LEUCOCYTE COUNT</b>				
NEUTROPHIL	<b>85</b>	%	40 - 75	Flowcytometry
LYMPHOCYTES	<b>9</b>	%	25 - 45	Flowcytometry
EOSINOPHIL	2	%	1 - 6	Flowcytometry
MONOCYTE	4	%	2 - 10	Flowcytometry
BASOPHIL	<b>0</b>	%	00 - 01	Flowcytometry
PLATELET COUNT	165,000	/cmm	150000 - 450000	Elect Imped..
PLATELET COUNT (MANUAL)	165000	/cmm	150000 - 450000	Microscopy .
Absolute Neutrophils Count	<b>7,420</b>	/cmm	2000 - 7000	Calculated
Absolute Lymphocytes Count	786	/cmm	1000-3000	Calculated
Absolute Eosinophils Count	175	/cmm	20-500	Calculated
Absolute Monocytes Count	349	/cmm	200-1000	Calculated
Mentzer Index	14			
Peripheral Blood Picture	:			

Red blood cells are normocytic normochromic, anisocytosis +. Platelets are adequate. No immature cells or parasite seen.



[Checked By]



*Sham*

DR. NISHANT SHARMA PATHOLOGIST  
DR. SHADAB PATHOLOGIST  
Dr. SYED SAIF AHMAD MD (MICROBIOLOGY)

Patient Name : Mr.AKHILESH KUMAR	Visit No : CHA250041464
Age/Gender : 30 Y/M	Registration ON : 07/Mar/2025 08:07PM
<b>Lab No : 10138759</b>	Sample Collected ON : 07/Mar/2025 08:09PM
Referred By : Dr.MANISH TANDON	Sample Received ON : 07/Mar/2025 08:21PM
Refer Lab/Hosp : CHARAK NA	Report Generated ON : 08/Mar/2025 09:47AM
Doctor Advice : Albumin,DIGITAL 1,URIC ACID,NA+K+,CREATININE,CBC (WHOLE BLOOD)	



Test Name	Result	Unit	Bio. Ref. Range	Method
<b>NA+K+</b>				
SODIUM Serum	135.0	MEq/L	135 - 155	ISE Direct
POTASSIUM Serum	4.4	MEq/L	3.5 - 5.5	ISE Direct

<b>SERUM CREATININE</b>				
CREATININE	0.60	mg/dl	0.50 - 1.40	Alkaline picrate-kinetic

\*\*\* End Of Report \*\*\*



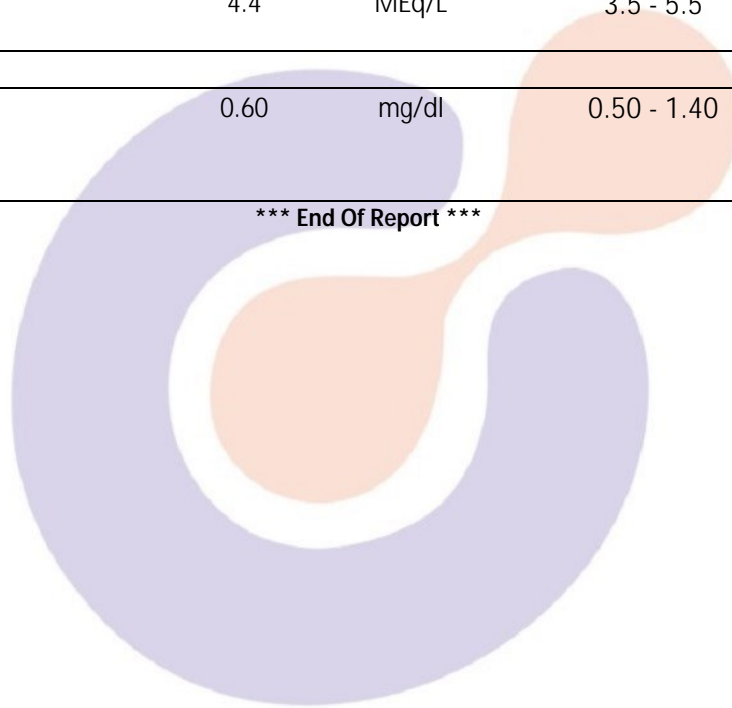

**CHARAK**



MC-2491

Print.Date/Time: 08-03-2025 11:01:01

\*Patient Identity Has Not Been Verified. Not For Medicolegal



*Sharma*

DR. NISHANT SHARMA DR. SHADAB Dr. SYED SAIF AHMAD  
PATHOLOGIST PATHOLOGIST MD (MICROBIOLOGY)

---

Patient Name	: Mr.AKHILESH KUMAR	Visit No	: CHA250041464
Age/Gender	: 30 Y/M	Registration ON	: 07/Mar/2025 08:07PM
<b>Lab No</b>	<b>: 10138759</b>	Sample Collected ON	: 07/Mar/2025 08:07PM
Referred By	: Dr.MANISH TANDON	Sample Received ON	:
Refer Lab/Hosp	: CHARAK NA	Report Generated ON	: 08/Mar/2025 09:42AM

---

**SKIAGRAM CHEST PA VIEW**

- Both lung fields are clear.
- Bilateral hilar shadows are prominent.
- Cardiac shadow is within normal limits.
- Left CP angle is obliterated.
- Soft tissue and bony cage are seen normally.
- Both domes of diaphragm are sharply defined.

**IMPRESSION:**

- ? PLEURAL EFFUSION LEFT.

Clinical correlation is necessary.

[DR. RK SINGH , MD]

---

\*\*\* End Of Report \*\*\*

