

Patient Name : Mr.DILEEP KUMAR	Visit No : CHA250042231
Age/Gender : 35 Y/M	Registration ON : 09/Mar/2025 08:50AM
<b>Lab No : 10139526</b>	Sample Collected ON : 09/Mar/2025 08:53AM
Referred By : Dr.MANISH MAURYA	Sample Received ON : 09/Mar/2025 09:19AM
Refer Lab/Hosp : CGHS (DEBIT)	Report Generated ON : 09/Mar/2025 10:56AM
Doctor Advice : LIPID-PROFILE,USG WHOLE ABDOMEN	



Test Name	Result	Unit	Bio. Ref. Range	Method
-----------	--------	------	-----------------	--------

**LIPID-PROFILE**

Cholesterol/HDL Ratio	4.83	Ratio		Calculated
LDL / HDL RATIO	2.50	Ratio		Calculated

Desirable / low risk - 0.5 -3.0  
Low/ Moderate risk - 3.0-6.0  
Elevated / High risk - >6.0  
Desirable / low risk - 0.5 -3.0  
Low/ Moderate risk - 3.0-6.0  
Elevated / High risk - > 6.0



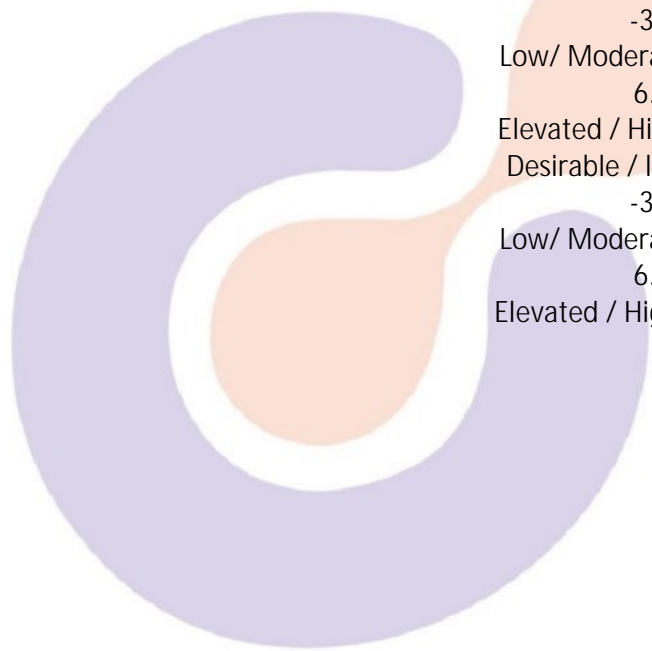

**CHARAK**

[Checked By]

Print.Date/Time: 09-03-2025 11:30:36

\*Patient Identity Has Not Been Verified. Not For Medicolegal



*Sharma*

DR. NISHANT SHARMA DR. SHADAB Dr. SYED SAIF AHMAD  
PATHOLOGIST PATHOLOGIST MD (MICROBIOLOGY)

Patient Name : Mr.DILEEP KUMAR	Visit No : CHA250042231
Age/Gender : 35 Y/M	Registration ON : 09/Mar/2025 08:50AM
<b>Lab No : 10139526</b>	Sample Collected ON : 09/Mar/2025 08:53AM
Referred By : Dr.MANISH MAURYA	Sample Received ON : 09/Mar/2025 09:19AM
Refer Lab/Hosp : CGHS (DEBIT)	Report Generated ON : 09/Mar/2025 10:56AM
Doctor Advice : LIPID-PROFILE,USG WHOLE ABDOMEN	



Test Name	Result	Unit	Bio. Ref. Range	Method
TOTAL CHOLESTEROL	163.60	mg/dL	Desirable: <200 mg/dl Borderline-high: 200-239 mg/dl High: >=240 mg/dl	CHOD-PAP
TRIGLYCERIDES	<b>224.90</b>	mg/dL	Normal: <150 mg/dl Borderline-high: 150 - 199 mg/dl High: 200 - 499 mg/dl Very high: >=500 mg/dl	Serum, Enzymatic, endpoint
H D L CHOLESTEROL	33.90	mg/dL	30-70 mg/dl	CHER-CHOD-PAP
L D L CHOLESTEROL	84.72	mg/dL	Optimal: <100 mg/dl Near Optimal: 100 - 129 mg/dl Borderline High: 130 - 159 mg/dl High: 160 - 189 mg/dl Very High: >= 190 mg/dl	CO-PAP
VLDL	<b>44.98</b>	mg/dL	10 - 40	Calculated

\*\*\* End Of Report \*\*\*

CHARAK



[Checked By]



*Sham*

DR. NISHANT SHARMA PATHOLOGIST    DR. SHADAB PATHOLOGIST    Dr. SYED SAIF AHMAD MD (MICROBIOLOGY)

---

Patient Name	: Mr.DILEEP KUMAR	Visit No	: CHA250042231
Age/Gender	: 35 Y/M	Registration ON	: 09/Mar/2025 08:50AM
<b>Lab No</b>	<b>: 10139526</b>	Sample Collected ON	: 09/Mar/2025 08:50AM
Referred By	: Dr.MANISH MAURYA	Sample Received ON	:
Refer Lab/Hosp	: CGHS (DEBIT)	Report Generated ON	: 09/Mar/2025 09:44AM

---

### ULTRASOUND STUDY OF WHOLE ABDOMEN

- **Liver** is normal in size and shows increased echotexture of liver parenchyma. No intrahepatic biliary radicle dilatation is seen. No space occupying lesion is seen. Hepatic veins and IVC are seen normally.
- **Gall bladder** is partially distended. Visualized portion appears normal.
- **CBD** is normal at porta. No obstructive lesion is seen.
- **Portal vein** Portal vein is normal at porta.
- **Pancreas** is normal in size and shows homogenous echotexture of parenchyma. PD is not dilated. No parenchymal calcification is seen. No peripancreatic collection is seen.
- **Spleen** is normal in size and shows homogenous echotexture of parenchyma. No SOL is seen.
- No retroperitoneal adenopathy is seen.
- No ascites is seen.
- **Both kidneys** are normal in size and position. No hydronephrosis is seen. Few calculi are seen in left kidney, largest measuring approx. 10mm at lower pole. No mass lesion is seen. Cortico-medullary differentiation is well maintained. Parenchymal thickness is normal. No scarring is seen. Right kidney measures 93 x 50mm in size. Left kidney measures 93 x 62mm in size.
- **Ureters** Both ureters are not dilated. UVJ are seen normally.
- **Urinary bladder** is normal in contour with anechoic lumen. No calculus or mass lesion is seen. UB walls are not thickened.
- Bilateral seminal vesicles are seen normally.
- **Prostate** is normal in size measures 32 x 31 x 26mm with weight of 13gms and shows homogenous echotexture of parenchyma. No mass lesion is seen.

### IMPRESSION:

- **FATTY INFILTRATION OF LIVER GRADE-I.**
- **LEFT RENAL CALCULI.**

Clinical correlation is necessary.

[DR. K. K. SINGH, RADIOLOGIST]      [DR. R. K. SINGH, MD]

Transcribed by R R...

---

\*\*\* End Of Report \*\*\*

