

Patient Name	: Mr. SHAHVEZ	Visit No	: CHA250042282
Age/Gender	: 30 Y/M	Registration ON	: 09/Mar/2025 09:53AM
Lab No	: 10139577	Sample Collected ON	: 09/Mar/2025 09:54AM
Referred By	: Dr. SIRAJ AHMAD	Sample Received ON	: 09/Mar/2025 10:17AM
Refer Lab/Hosp	: CHARAK NA	Report Generated ON	: 09/Mar/2025 11:13AM
Doctor Advice	: FASTING,UREA,CREATININE,TYPHOID IGG& IGM,CBC (WHOLE BLOOD),USG WHOLE ABDOMEN		



Test Name	Result	Unit	Bio. Ref. Range	Method
TYPHOID IGG& IGM				
TYPHOID IgG	Negative		NEGATIVE	
TYPHOID IGM	Negative		NEGATIVE	



[Checked By]

Print.Date/Time: 09-03-2025 13:28:21

*Patient Identity Has Not Been Verified. Not For Medicolegal

Sharma

DR. NISHANT SHARMA DR. SHADAB Dr. SYED SAIF AHMAD
PATHOLOGIST PATHOLOGIST MD (MICROBIOLOGY)

Patient Name : Mr. SHAHVEZ	Visit No : CHA250042282
Age/Gender : 30 Y/M	Registration ON : 09/Mar/2025 09:53AM
Lab No : 10139577	Sample Collected ON : 09/Mar/2025 09:54AM
Referred By : Dr. SIRAJ AHMAD	Sample Received ON : 09/Mar/2025 10:15AM
Refer Lab/Hosp : CHARAK NA	Report Generated ON : 09/Mar/2025 11:45AM
Doctor Advice : FASTING,UREA,CREATININE,TYPHOID IGG& IGM,CBC (WHOLE BLOOD),USG WHOLE ABDOMEN	



Test Name	Result	Unit	Bio. Ref. Range	Method
CBC (COMPLETE BLOOD COUNT)				
Hb	16.0	g/dl	12 - 15	Non Cyanide
R.B.C. COUNT	6.00	mil/cmm	3.8 - 4.8	Electrical Impedence
PCV	48.2	%	36 - 45	Pulse height detection
MCV	80.9	fL	80 - 96	calculated
MCH	26.8	pg	27 - 33	Calculated
MCHC	33.2	g/dL	30 - 36	Calculated
RDW	12.5	%	11 - 15	RBC histogram derivation
RETIC	0.9 %	%	0.5 - 2.5	Microscopy
TOTAL LEUCOCYTES COUNT	10270	/cmm	4000 - 10000	Flocytometry
DIFFERENTIAL LEUCOCYTE COUNT				
NEUTROPHIL	80	%	40 - 75	Flowcytometry
LYMPHOCYTES	18	%	25 - 45	Flowcytometry
EOSINOPHIL	0	%	1 - 6	Flowcytometry
MONOCYTE	2	%	2 - 10	Flowcytometry
BASOPHIL	0	%	00 - 01	Flowcytometry
PLATELET COUNT	267,000	/cmm	150000 - 450000	Elect Imped..
PLATELET COUNT (MANUAL)	267000	/cmm	150000 - 450000	Microscopy .
Absolute Neutrophils Count	8,216	/cmm	2000 - 7000	Calculated
Absolute Lymphocytes Count	1,849	/cmm	1000-3000	Calculated
Absolute Monocytes Count	205	/cmm	200-1000	Calculated
Mentzer Index	13			
Peripheral Blood Picture	:			

Red blood cells are normocytic normochromic. WBCs show neutrophilia. Platelets are adequate. No parasite seen.



[Checked By]



Sham

DR. NISHANT SHARMA PATHOLOGIST
DR. SHADAB PATHOLOGIST
Dr. SYED SAIF AHMAD MD (MICROBIOLOGY)

Patient Name : Mr. SHAHVEZ	Visit No : CHA250042282
Age/Gender : 30 Y/M	Registration ON : 09/Mar/2025 09:53AM
Lab No : 10139577	Sample Collected ON : 09/Mar/2025 09:54AM
Referred By : Dr. SIRAJ AHMAD	Sample Received ON : 09/Mar/2025 10:17AM
Refer Lab/Hosp : CHARAK NA	Report Generated ON : 09/Mar/2025 10:58AM
Doctor Advice : FASTING,UREA,CREATININE,TYPHOID IGG& IGM,CBC (WHOLE BLOOD),USG WHOLE ABDOMEN	



Test Name	Result	Unit	Bio. Ref. Range	Method
FASTING				
Blood Sugar Fasting	132.2	mg/dl	70 - 110	Hexokinase
BLOOD UREA				
BLOOD UREA	41.90	mg/dl	15 - 45	Urease, UV, Serum
SERUM CREATININE				
CREATININE	1.40	mg/dl	0.50 - 1.40	Alkaline picrate-kinetic

*** End Of Report ***



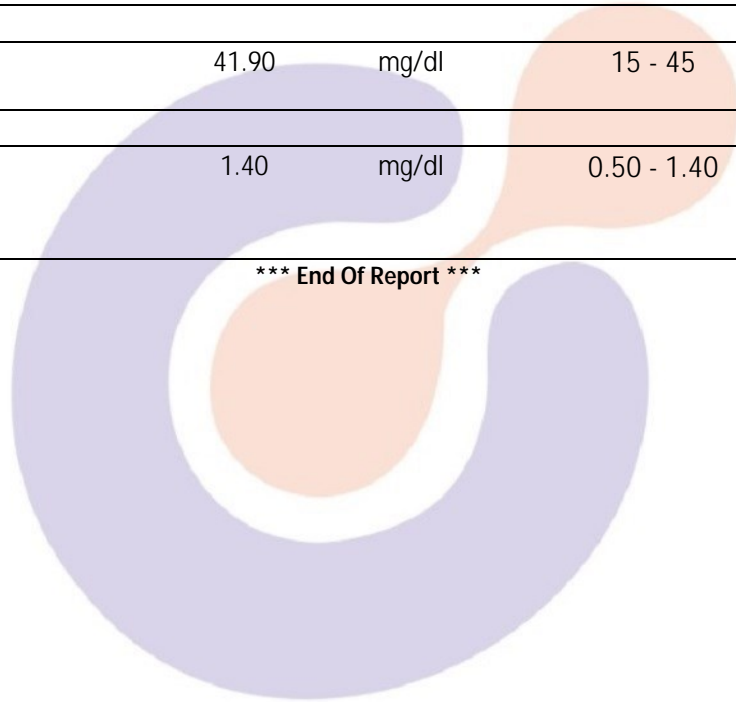

CHARAK



[Checked By]



Sharma

DR. NISHANT SHARMA DR. SHADAB Dr. SYED SAIF AHMAD
PATHOLOGIST PATHOLOGIST MD (MICROBIOLOGY)

Patient Name	: Mr. SHAHVEZ	Visit No	: CHA250042282
Age/Gender	: 30 Y/M	Registration ON	: 09/Mar/2025 09:53AM
Lab No	: 10139577	Sample Collected ON	: 09/Mar/2025 09:53AM
Referred By	: Dr. SIRAJ AHMAD	Sample Received ON	:
Refer Lab/Hosp	: CHARAK NA	Report Generated ON	: 09/Mar/2025 12:51PM

ULTRASOUND STUDY OF WHOLE ABDOMEN

Liver is mildly enlarged in size and shows increased echotexture of liver parenchyma. No intrahepatic biliary radicle dilatation is seen. No space occupying lesion is seen. Hepatic veins and IVC are seen normally.

- **Gall bladder** is normal in size and shows anechoic lumen. No calculus / mass lesion is seen. GB walls are not thickened.
- **CBD** is normal at porta. No obstructive lesion is seen.
- **Portal vein** Portal vein is normal at porta.
- **Pancreas** is normal in size and shows homogenous echotexture of parenchyma. PD is not dilated. No parenchymal calcification is seen. No peripancreatic collection is seen.
- **Spleen** is normal in size and shows homogenous echotexture of parenchyma. No SOL is seen.
- No retroperitoneal adenopathy is seen. No ascites is seen.
- **Both kidneys are borderline bulky in size** and normal in size position. **Mild hydronephrosis is seen in right kidney. Right renal pelvis is prominent. Left kidney shows a concretion measuring 2.8mm at mid pole. Right kidney shows a concretion measuring 2.6mm at mid pole.** No mass lesion is seen. **Bilateral prominent renal medullary complexes.** Cortico-medullary differentiation is well maintained. Parenchymal thickness is normal. No scarring is seen. Right kidney measures 122x 53mm in size. Left kidney measures 119 x 54mm in size.
- **Ureters** left ureter is not dilated. Right ureter is not dilated.
- **Urinary bladder** is normal in contour with anechoic lumen. No calculus or mass lesion is seen. UB walls are not thickened.
- Bilateral seminal vesicles are seen normally.
- **Prostate** is normal in size, measures 29 x 33 x 33mm with weight of 17gms and shows homogenous echotexture of parenchyma. No mass lesion is seen.

OPINION:

- **MILD HEPATOMEGALY WITH FATTY INFILTRATION OF LIVER GRADE-I.**
- **BORDERLINE BULKY BILATERAL KIDNEYS WITH BILATERAL PROMINENT RENAL MEDULLARY COMPLEXES.....Adv: RBS.**
- **BILATERAL RENAL CONCRETIONS.**
- **RIGHT MILD HYDRONEPHROSIS WITH PROMINENT RENAL PELVIS---CAUSE ? P.U.J OBSTRUCTION / STRICTURE...Adv: NCCT KUB for better evaluation.**

Clinical correlation is necessary.

[DR. R.K. SINGH, MD]

Transcribed By: Purvi

*** End Of Report ***

