

Patient Name : Mr.FARHAN BEG	Visit No : CHA250042358
Age/Gender : 16 Y/M	Registration ON : 09/Mar/2025 11:12AM
Lab No : 10139653	Sample Collected ON : 09/Mar/2025 11:16AM
Referred By : Dr.ANOOP GARG	Sample Received ON : 09/Mar/2025 11:35AM
Refer Lab/Hosp : CHARAK NA	Report Generated ON : 09/Mar/2025 12:39PM
Doctor Advice : WIDAL,CBC (WHOLE BLOOD),CHEST PA	



Test Name	Result	Unit	Bio. Ref. Range	Method
WIDAL				
Sample Type : SERUM				

SALMONELLA TYPHI O 1/40
SALMONELLA TYPHI H 1/40
NOTE: Negative

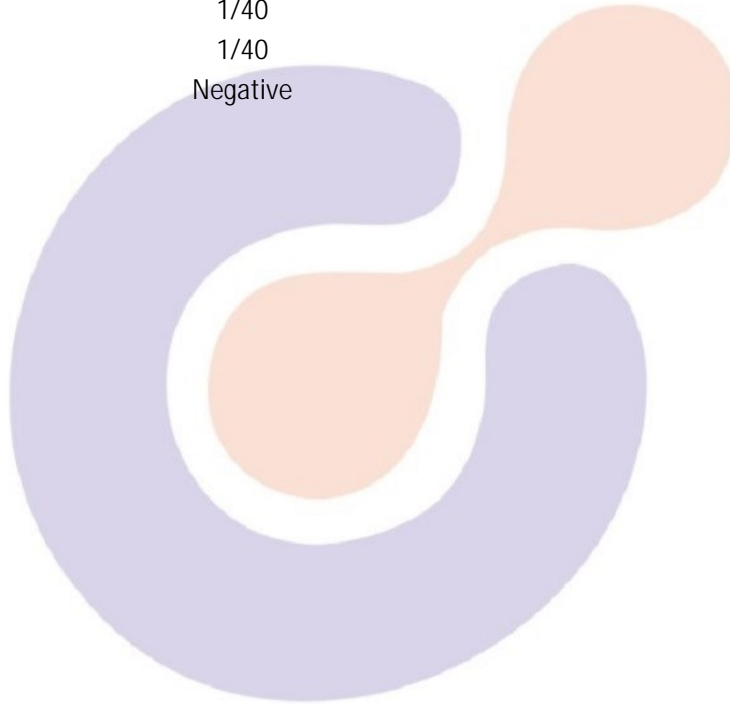

CHARAK

[Checked By]

Print.Date/Time: 09-03-2025 14:32:59

*Patient Identity Has Not Been Verified. Not For Medicolegal



Sharma

DR. NISHANT SHARMA DR. SHADAB Dr. SYED SAIF AHMAD
PATHOLOGIST PATHOLOGIST MD (MICROBIOLOGY)

Patient Name : Mr.FARHAN BEG	Visit No : CHA250042358
Age/Gender : 16 Y/M	Registration ON : 09/Mar/2025 11:12AM
Lab No : 10139653	Sample Collected ON : 09/Mar/2025 11:16AM
Referred By : Dr.ANOOP GARG	Sample Received ON : 09/Mar/2025 11:25AM
Refer Lab/Hosp : CHARAK NA	Report Generated ON : 09/Mar/2025 12:39PM
Doctor Advice : WIDAL,CBC (WHOLE BLOOD),CHEST PA	



Test Name	Result	Unit	Bio. Ref. Range	Method
CBC (COMPLETE BLOOD COUNT)				
Hb	13.0	g/dl	12 - 15	Non Cyanide
R.B.C. COUNT	4.50	mil/cmm	3.8 - 4.8	Electrical Impedence
PCV	41.3	%	36 - 45	Pulse hieght detection
MCV	92.6	fL	80 - 96	calculated
MCH	29.1	pg	27 - 33	Calculated
MCHC	31.5	g/dL	30 - 36	Calculated
RDW	12.6	%	11 - 15	RBC histogram derivation
RETIC	0.9 %	%	0.5 - 2.5	Microscopy
TOTAL LEUCOCYTES COUNT	11740	/cmm	4000 - 10000	Flocytometry
DIFFERENTIAL LEUCOCYTE COUNT				
NEUTROPHIL	83	%	40 - 75	Flowcytometry
LYMPHOCYTES	12	%	25 - 45	Flowcytometry
EOSINOPHIL	1	%	1 - 6	Flowcytometry
MONOCYTE	4	%	2 - 10	Flowcytometry
BASOPHIL	0	%	00 - 01	Flowcytometry
PLATELET COUNT	335,000	/cmm	150000 - 450000	Elect Imped..
PLATELET COUNT (MANUAL)	335000	/cmm	150000 - 450000	Microscopy .
Absolute Neutrophils Count	9,744	/cmm	2000 - 7000	Calculated
Absolute Lymphocytes Count	1,409	/cmm	1000-3000	Calculated
Absolute Eosinophils Count	117	/cmm	20-500	Calculated
Absolute Monocytes Count	470	/cmm	200-1000	Calculated
Mentzer Index	21			
Peripheral Blood Picture	:			

Red blood cells are normocytic normochromic. WBCs show neutrophilic leucocytosis. Platelets are adequate. No parasite seen.

*** End Of Report ***



[Checked By]



Sham

DR. NISHANT SHARMA DR. SHADAB Dr. SYED SAIF AHMAD
PATHOLOGIST PATHOLOGIST MD (MICROBIOLOGY)

Patient Name	: Mr.FARHAN BEG	Visit No	: CHA250042358
Age/Gender	: 16 Y/M	Registration ON	: 09/Mar/2025 11:12AM
Lab No	: 10139653	Sample Collected ON	: 09/Mar/2025 11:12AM
Referred By	: Dr.ANOOP GARG	Sample Received ON	:
Refer Lab/Hosp	: CHARAK NA	Report Generated ON	: 09/Mar/2025 01:57PM

SKIAGRAM CHEST PA VIEW

- Both lung fields are clear.
- Bilateral hilar shadows are normal.
- Cardiac shadow is within normal limits.
- Both CP angles are clear.
- Soft tissue and bony cage are seen normally.
- Both domes of diaphragm are sharply defined.

IMPRESSION:

- **NO ACTIVE LUNG PARENCHYMAL LESION IS DISCERNIBLE.**

Clinical correlation is necessary.

[DR. RAJESH KUMAR SHARMA, MD]

transcribed by: anup

*** End Of Report ***

