

Patient Name : Ms.NAFEES FATIMA	Visit No : CHA250042369
Age/Gender : 68 Y/F	Registration ON : 09/Mar/2025 11:23AM
Lab No : 10139664	Sample Collected ON : 09/Mar/2025 11:36AM
Referred By : Dr.VALENTIS HOSPITAL	Sample Received ON : 09/Mar/2025 11:47AM
Refer Lab/Hosp : CHARAK NA	Report Generated ON : 09/Mar/2025 01:17PM
Doctor Advice : PRO-BNP,SERUM IGE,CBC (WHOLE BLOOD),CHEST PA	

Test Name	Result	Unit	Bio. Ref. Range	Method
PRO-BNP				

BNP (B type Natriuretic Peptide) 707.00

EXPECTED VALUES :- Expected values for blood donors (97.5 percentile)

	< 50years	N	> 50 years	N
WOMEN :	155 pg/ml	887	222pg/ml	248
MEN :	84 pg/ml	1381	194 pg/ml	432



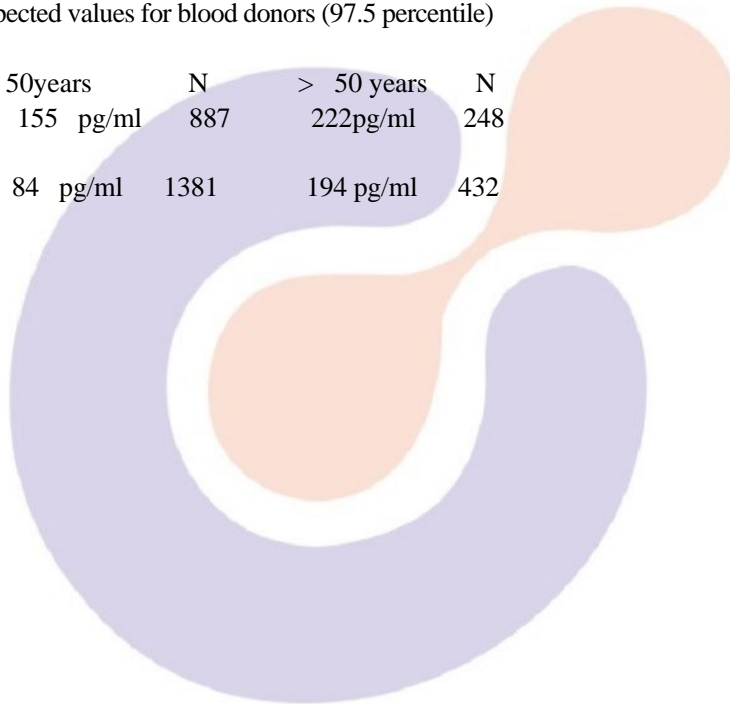

CHARAK

[Checked By]

Print.Date/Time: 09-03-2025 14:43:36

*Patient Identity Has Not Been Verified. Not For Medicolegal



Sharma

DR. NISHANT SHARMA DR. SHADAB Dr. SYED SAIF AHMAD
PATHOLOGIST PATHOLOGIST MD (MICROBIOLOGY)

Patient Name : Ms.NAFEES FATIMA	Visit No : CHA250042369
Age/Gender : 68 Y/F	Registration ON : 09/Mar/2025 11:23AM
Lab No : 10139664	Sample Collected ON : 09/Mar/2025 11:36AM
Referred By : Dr.VALENTIS HOSPITAL	Sample Received ON : 09/Mar/2025 11:47AM
Refer Lab/Hosp : CHARAK NA	Report Generated ON : 09/Mar/2025 01:17PM
Doctor Advice : PRO-BNP,SERUM IGE,CBC (WHOLE BLOOD),CHEST PA	



Test Name	Result	Unit	Bio. Ref. Range	Method
SERUM IGE				
SERUM IGE	10.1		0.10 - 100	CLIA

Age group	Value (IU/ml)
Neonates	0.1 - 1.5
Infants in first year of life	0.1 - 15.0
Children aged 1-5 Years	0.1 - 60.0
Children aged 6-9 Years	0.1 - 90.0
Children aged 10-15 Years	0.1 - 200.0
Adults	0.1 - 100.0



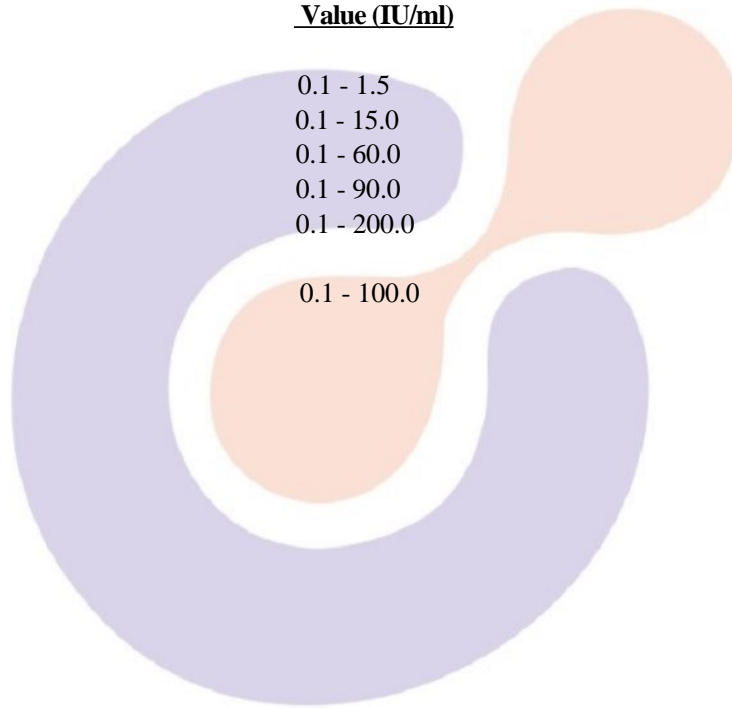

CHARAK

[Checked By]

Print.Date/Time: 09-03-2025 14:43:38

*Patient Identity Has Not Been Verified. Not For Medicolegal



Sharma

DR. NISHANT SHARMA PATHOLOGIST DR. SHADAB PATHOLOGIST Dr. SYED SAIF AHMAD MD (MICROBIOLOGY)

Patient Name : Ms.NAFEES FATIMA	Visit No : CHA250042369
Age/Gender : 68 Y/F	Registration ON : 09/Mar/2025 11:23AM
Lab No : 10139664	Sample Collected ON : 09/Mar/2025 11:36AM
Referred By : Dr.VALENTIS HOSPITAL	Sample Received ON : 09/Mar/2025 11:41AM
Refer Lab/Hosp : CHARAK NA	Report Generated ON : 09/Mar/2025 12:39PM
Doctor Advice : PRO-BNP,SERUM IGE,CBC (WHOLE BLOOD),CHEST PA	



Test Name	Result	Unit	Bio. Ref. Range	Method
CBC (COMPLETE BLOOD COUNT)				
Hb	10.1	g/dl	12 - 15	Non Cyanide
R.B.C. COUNT	3.90	mil/cmm	3.8 - 4.8	Electrical Impedence
PCV	34.0	%	36 - 45	Pulse hieght detection
MCV	87.2	fL	80 - 96	calculated
MCH	25.9	pg	27 - 33	Calculated
MCHC	29.7	g/dL	30 - 36	Calculated
RDW	18.5	%	11 - 15	RBC histogram derivation
RETIC	1.2 %	%	0.5 - 2.5	Microscopy
TOTAL LEUCOCYTES COUNT	12950	/cmm	4000 - 10000	Flocytometry
DIFFERENTIAL LEUCOCYTE COUNT				
NEUTROPHIL	78	%	40 - 75	Flowcytometry
LYMPHOCYTES	18	%	25 - 45	Flowcytometry
EOSINOPHIL	1	%	1 - 6	Flowcytometry
MONOCYTE	3	%	2 - 10	Flowcytometry
BASOPHIL	0	%	00 - 01	Flowcytometry
PLATELET COUNT	312,000	/cmm	150000 - 450000	Elect Imped..
PLATELET COUNT (MANUAL)	312000	/cmm	150000 - 450000	Microscopy .
Absolute Neutrophils Count	10,101	/cmm	2000 - 7000	Calculated
Absolute Lymphocytes Count	2,331	/cmm	1000-3000	Calculated
Absolute Eosinophils Count	130	/cmm	20-500	Calculated
Absolute Monocytes Count	388	/cmm	200-1000	Calculated
Mentzer Index	22			
Peripheral Blood Picture	:			

Red blood cells are normocytic normochromic with few microcytic hypochromic. WBCs show neutrophilic leucocytosis. Platelets are adequate. No parasite seen.

*** End Of Report ***



[Checked By]



Sham

DR. NISHANT SHARMA PATHOLOGIST
DR. SHADAB PATHOLOGIST
Dr. SYED SAIF AHMAD MD (MICROBIOLOGY)

Patient Name	: Ms.NAFEES FATIMA	Visit No	: CHA250042369
Age/Gender	: 68 Y/F	Registration ON	: 09/Mar/2025 11:23AM
Lab No	: 10139664	Sample Collected ON	: 09/Mar/2025 11:23AM
Referred By	: Dr.VALENTIS HOSPITAL	Sample Received ON	:
Refer Lab/Hosp	: CHARAK NA	Report Generated ON	: 09/Mar/2025 02:06PM

SKIAGRAM CHEST PA VIEW

- Patchy parenchymal opacities are seen in left lower zone? Infective.
- Heart size is at lower limits of normal.
- Both CP angles are clear.
- Soft tissue and bony cage are seen normally.
- Both domes of diaphragm are sharply defined.

Adv: Repeat X-ray after a course of antibiotics.

[DR. RAJESH KUMAR SHARMA, MD]

TRANSCRIBED BY: ANUP

*** End Of Report ***

